Computational Anatomy

valerie.cardenas-nicolson@ucsf.edu

Computational Anatomy

- origins found in D'Arcy Thompson's book *On Growth and Form*.
- focuses on the quantitative analysis of variability of biological shape
 - Analyze features derived from shape
 - e.g., lengths, angles, areas, volumes, etc



Challenge

- Clinical studies aim to describe effect of disease/treatment on brain
- Computational anatomy to quantify shape
 - Traditional volumetrics (regions of interest)
 - Tissue volumes
 - Manually delineated ROIs
 - Automated or semi-automated ROIs
 - Voxel based morphometry
 - Tensor and deformation morphometry
 - Surface morphometry (Duygu Tosun)

Neuron and Brain



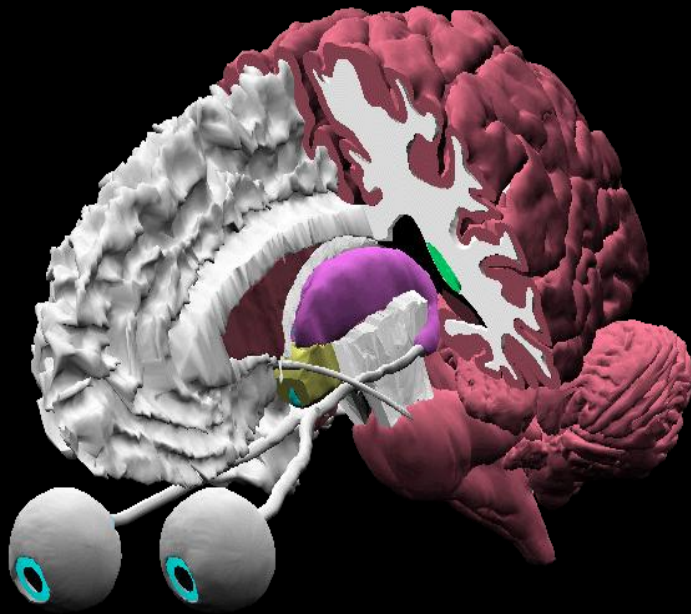

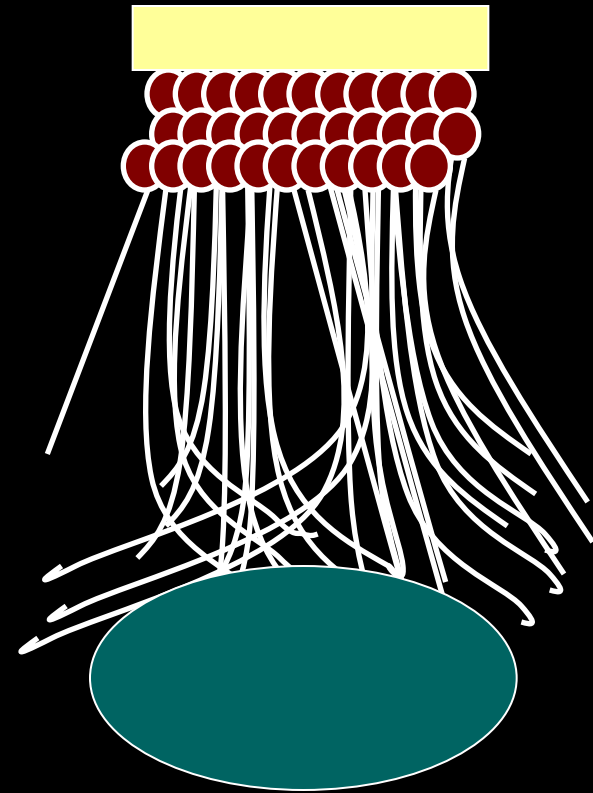

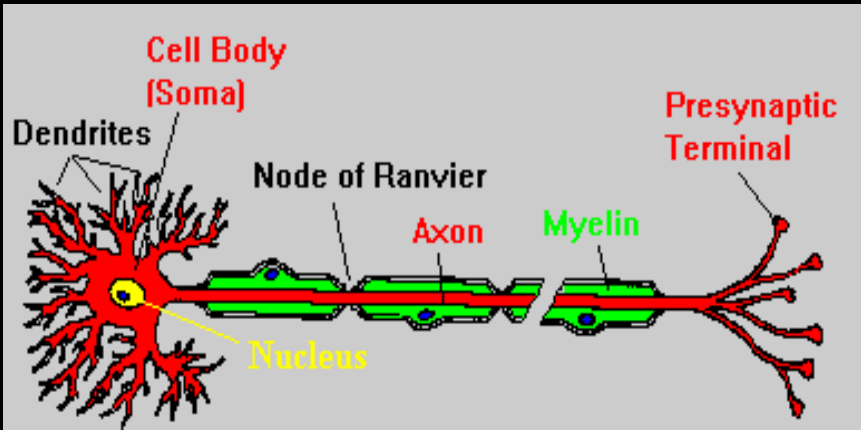

Tissue Classification



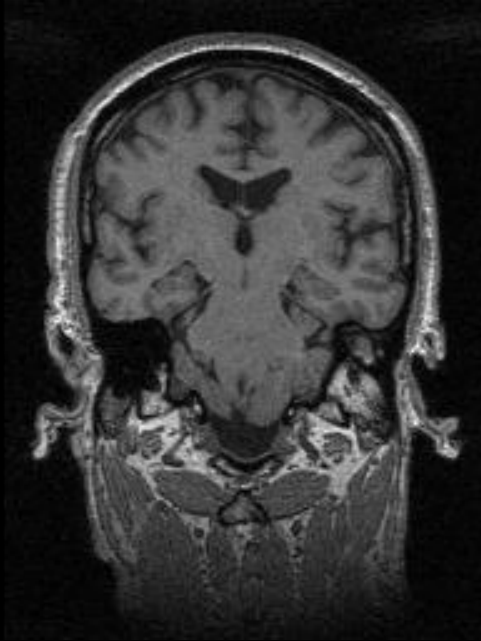

T1-weighted MRI



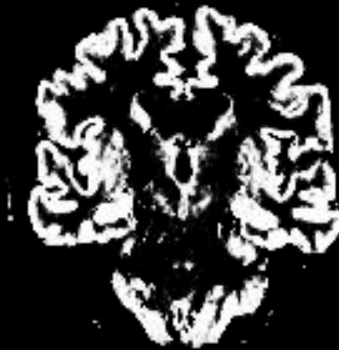

Gray Matter



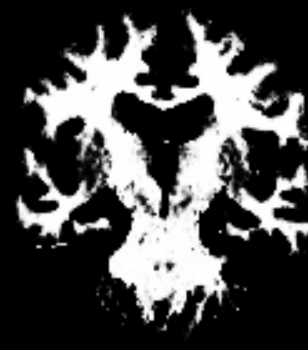

White Matter



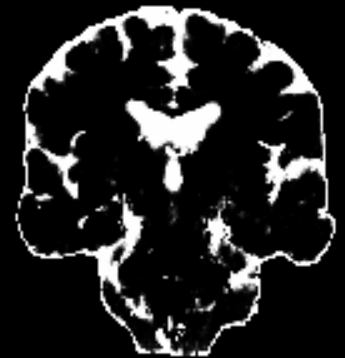

CSF

Lobar Regions of Interest (ROIs)

- Frontal Lobe
 - intelligence, behavior
 - motor control
- Parietal Lobe
 - sensory perception
 - language
- Occipital Lobe
 - vision
- Temporal Lobe
 - hearing, smell
 - language



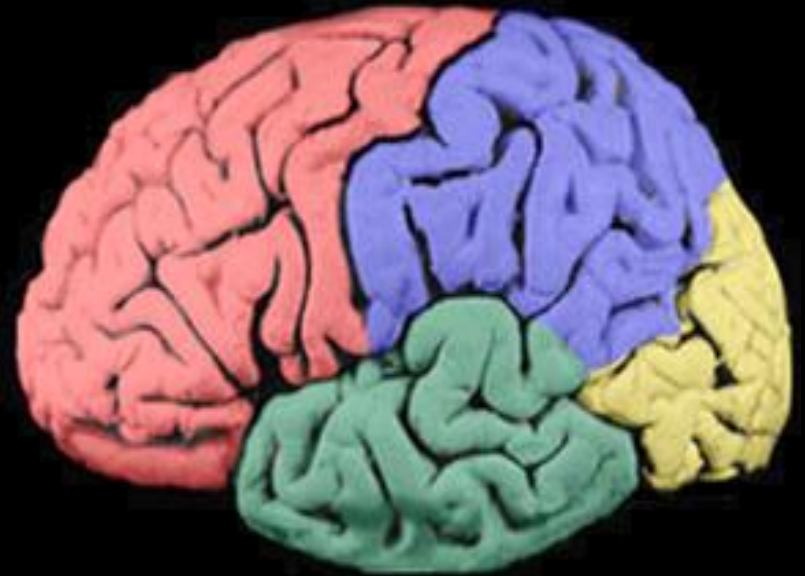

Basal ganglia

- Caudate
- putamen
- globus pallidus
- crude movement



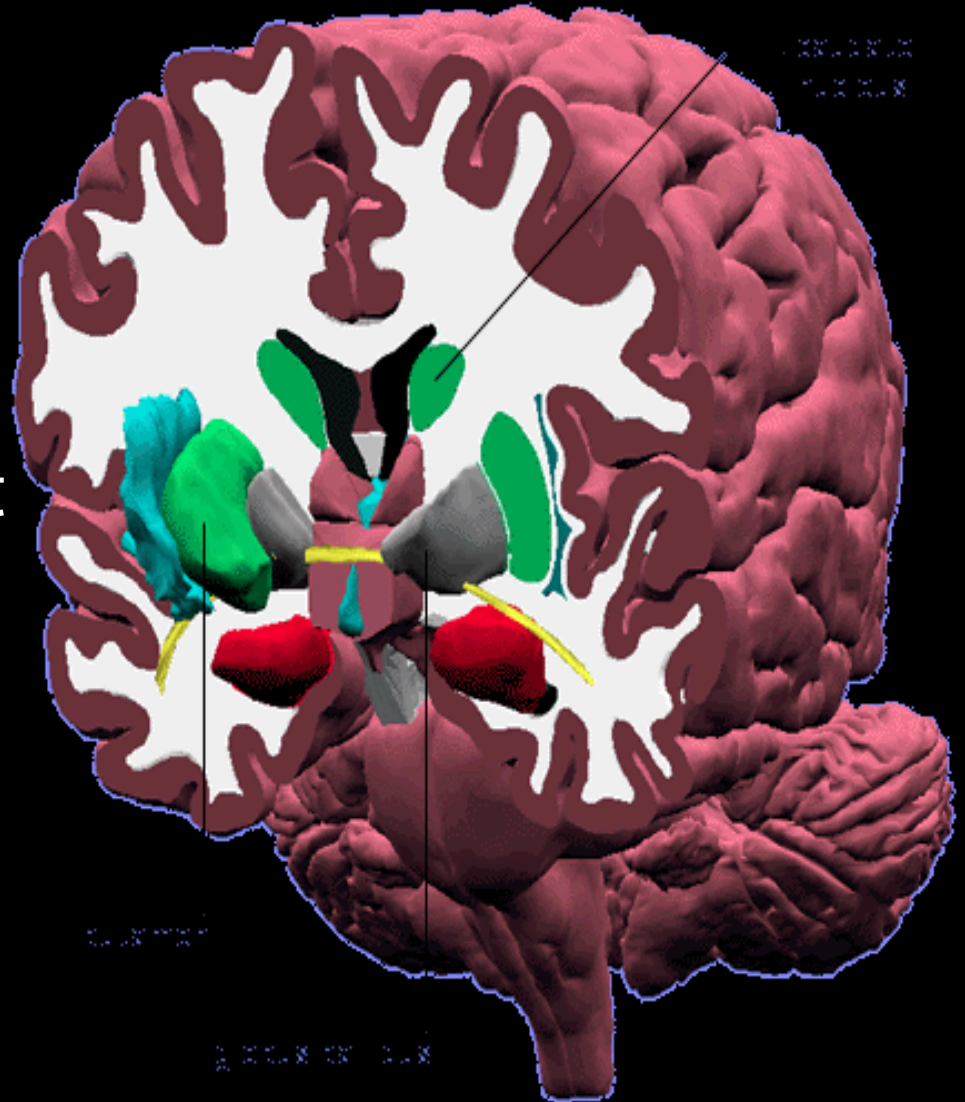

Thalamus

- Relay station
 - sensory
 - motor
- Connections to cortex

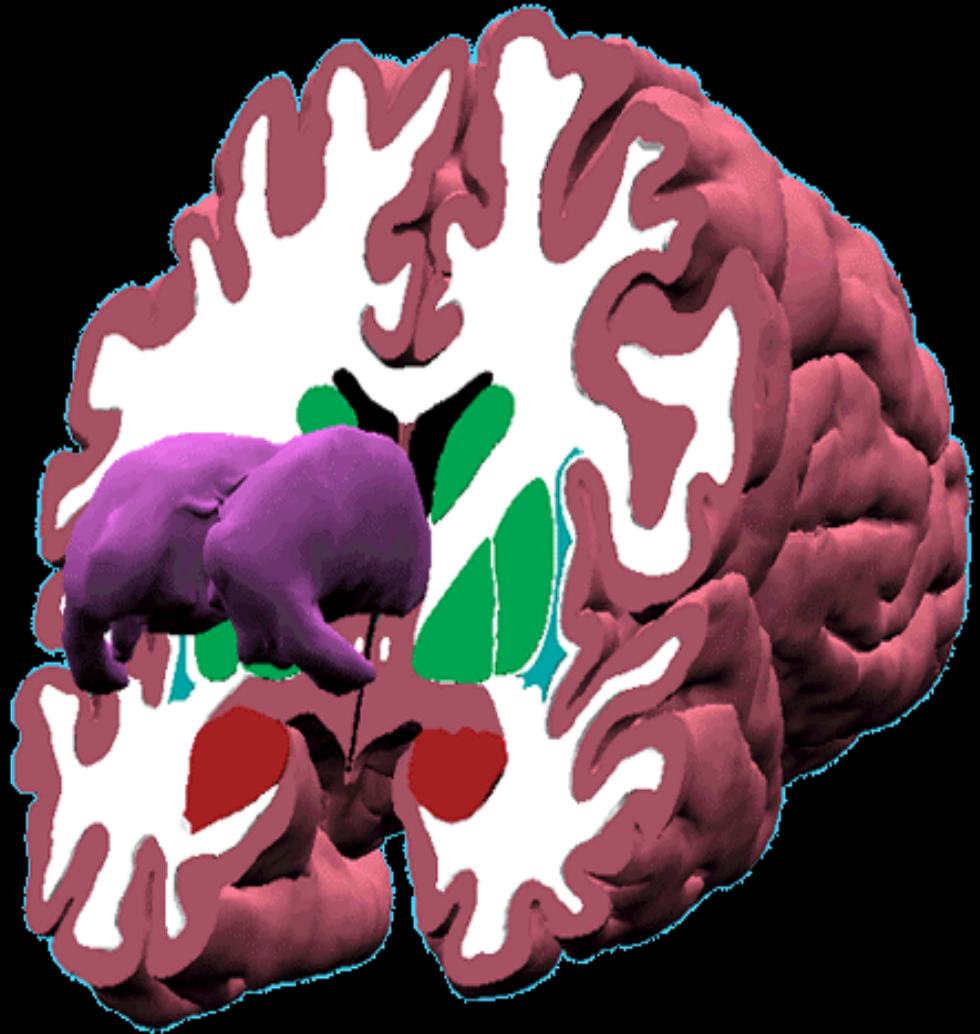

Hippocampus

- Learning
- Memory



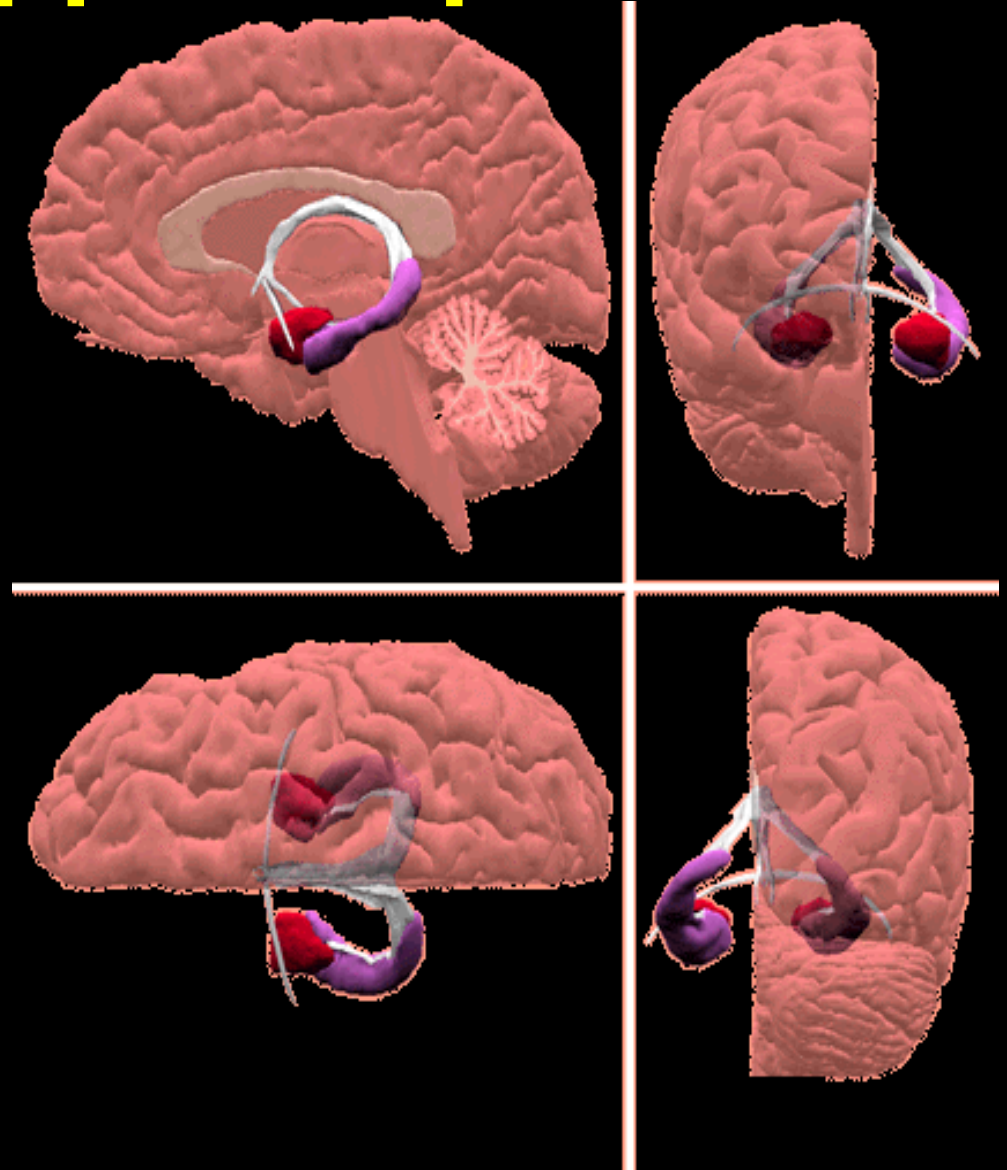

Manual Subcortical Structure and Lobar Identification



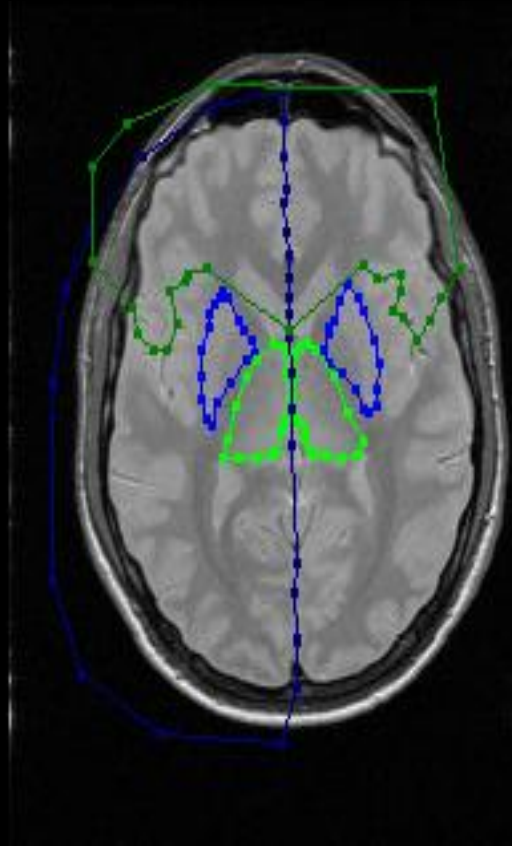

Manual Hippocampal Identification



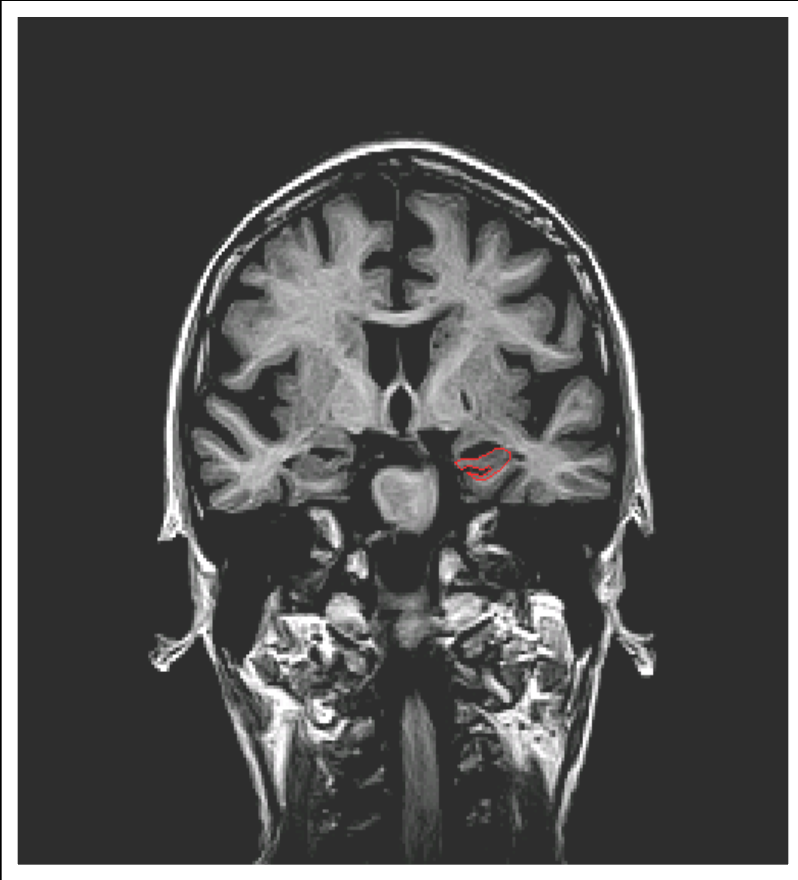

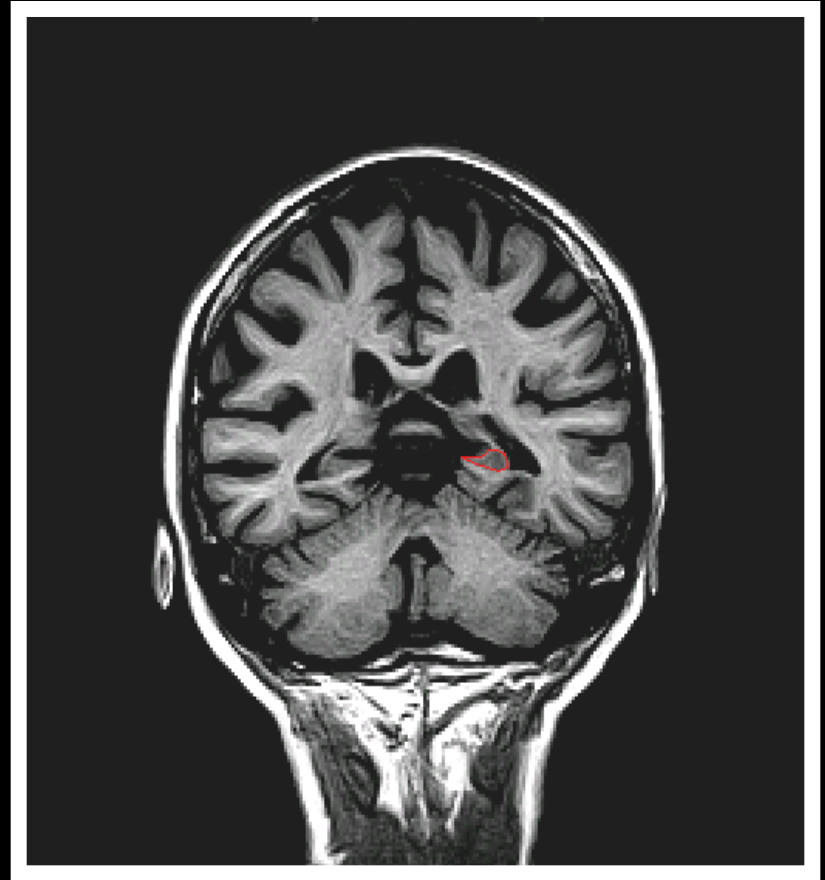

On each slice (approximately 29 to 32 slices for each side)
a processor selects the hippocampus from head to tail

Problems

- Manual delineation
 - prone to error
 - High intra- and inter-rater reliability requires rigorous training
 - Enormous investment of time
- **Goal is to automate ROI identification**

Automatic ROIs

- Identify structures on template brain
- Warp template to new subject using gray scale images, sometimes landmark assisted
- Apply resultant transformation to template ROIs



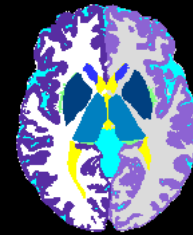

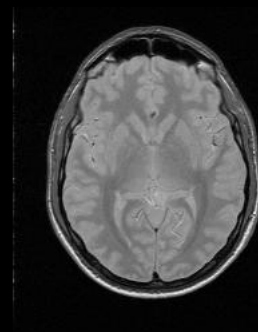

Warp
→



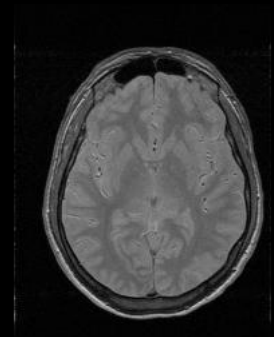

Apply
transform
→

Hippocampus: Landmarking



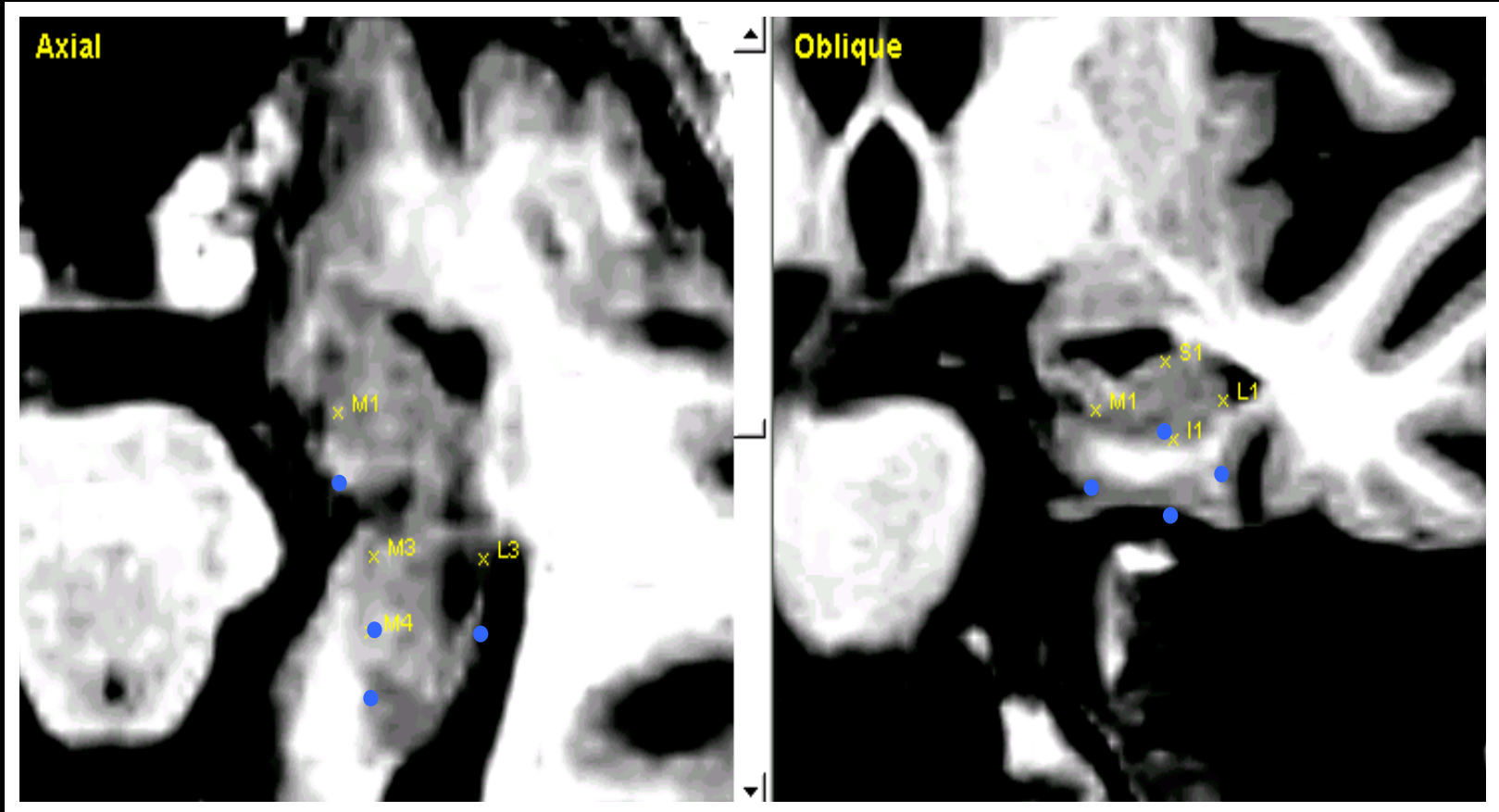

4 marks are placed on 5 slices along its length representing the width of the hippocampus (medial, inferior, lateral, superior)

Automated Hippocampus Results



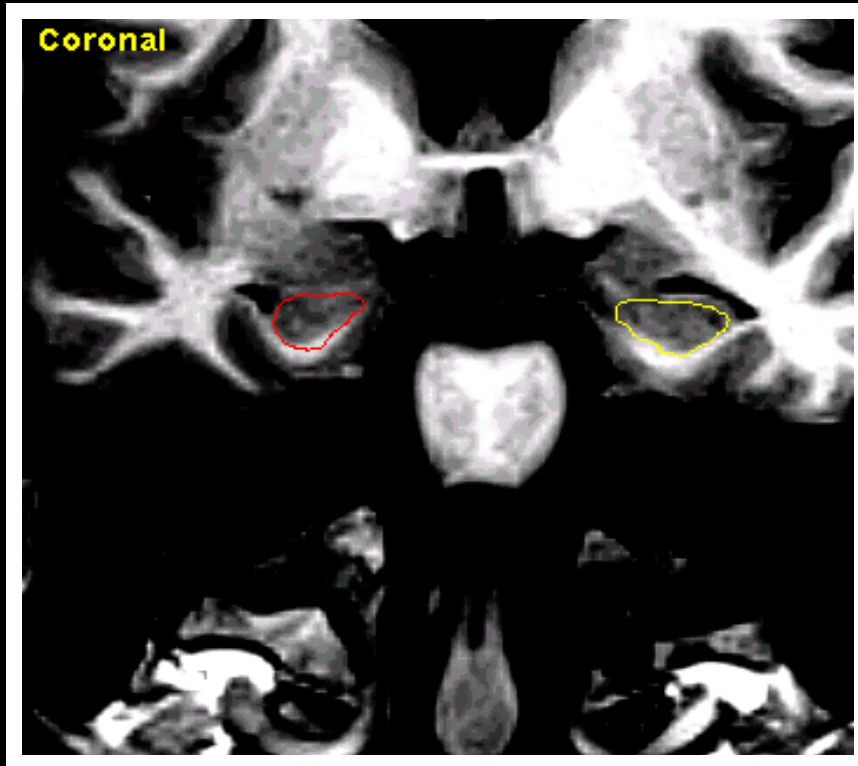

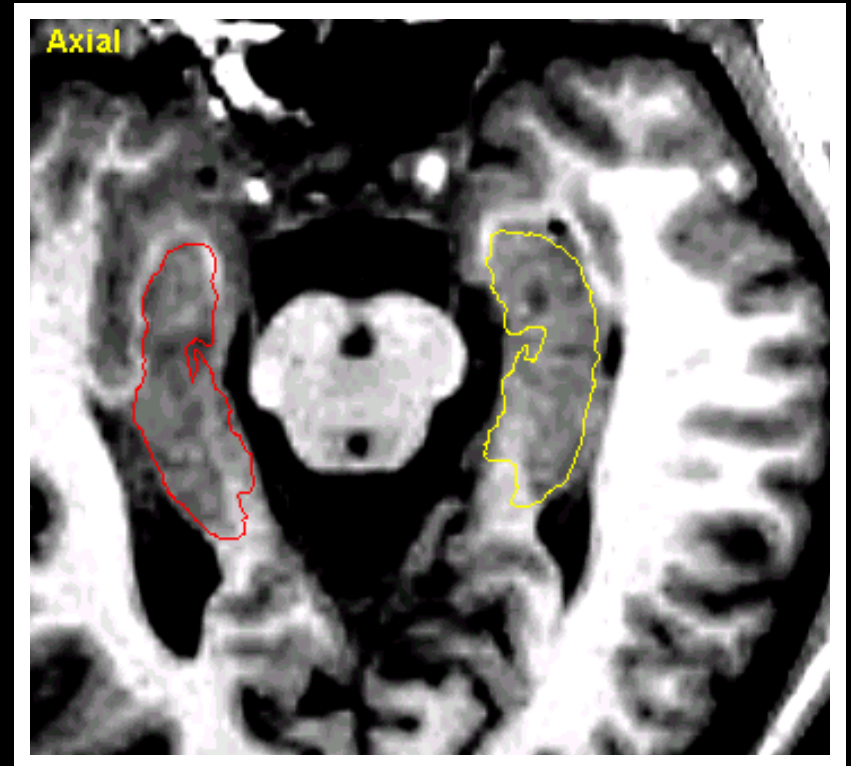

Result of landmarks and atlas being warped (represented here in coronal and axial views)

Freesurfer Cortical Parcellations

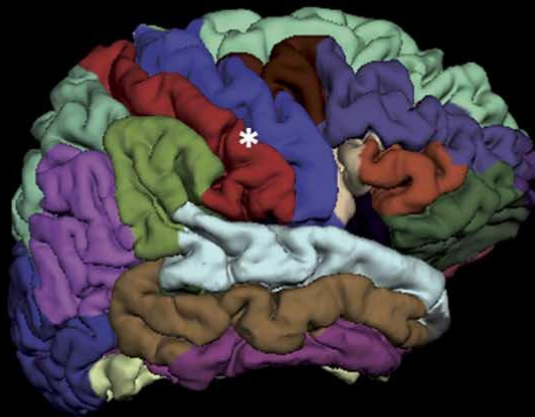

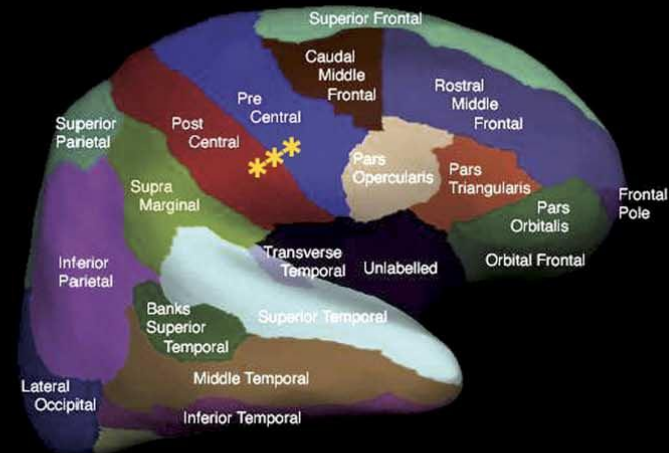

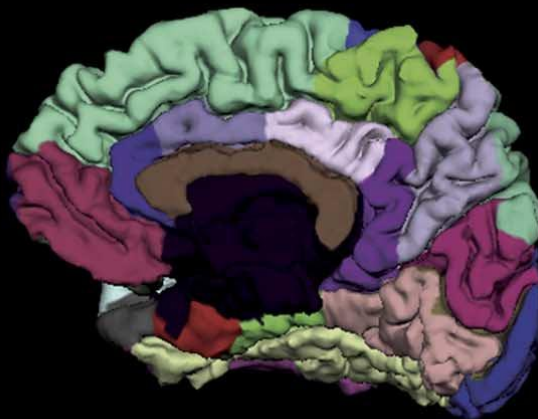

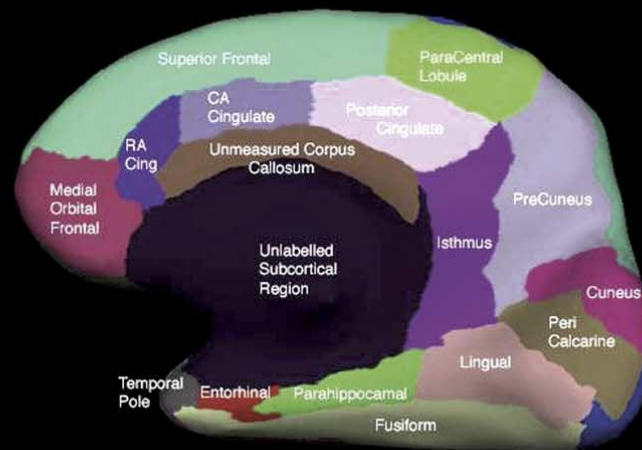

SNT vs Freesurfer Hippocampi

SNT



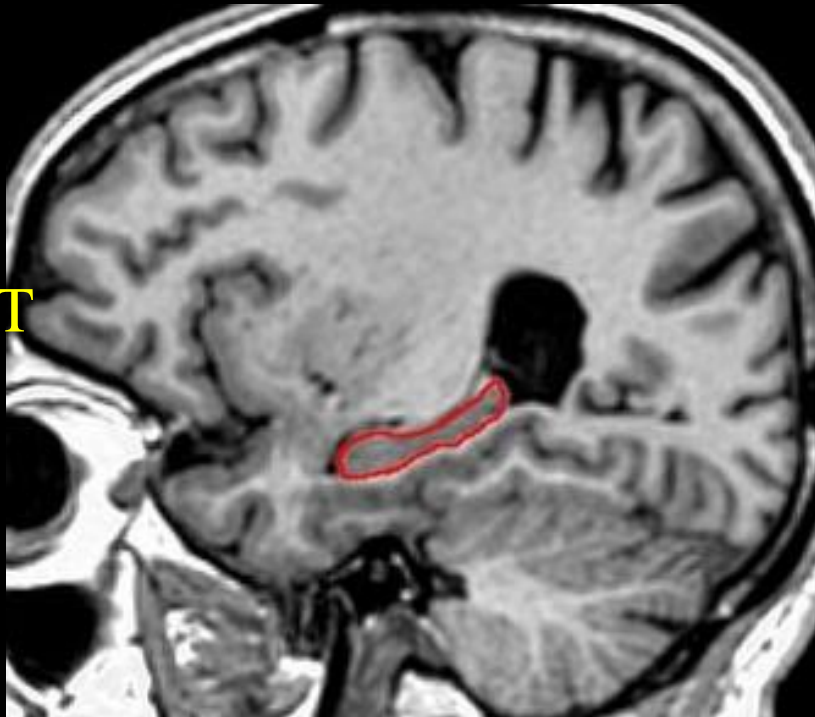

FS

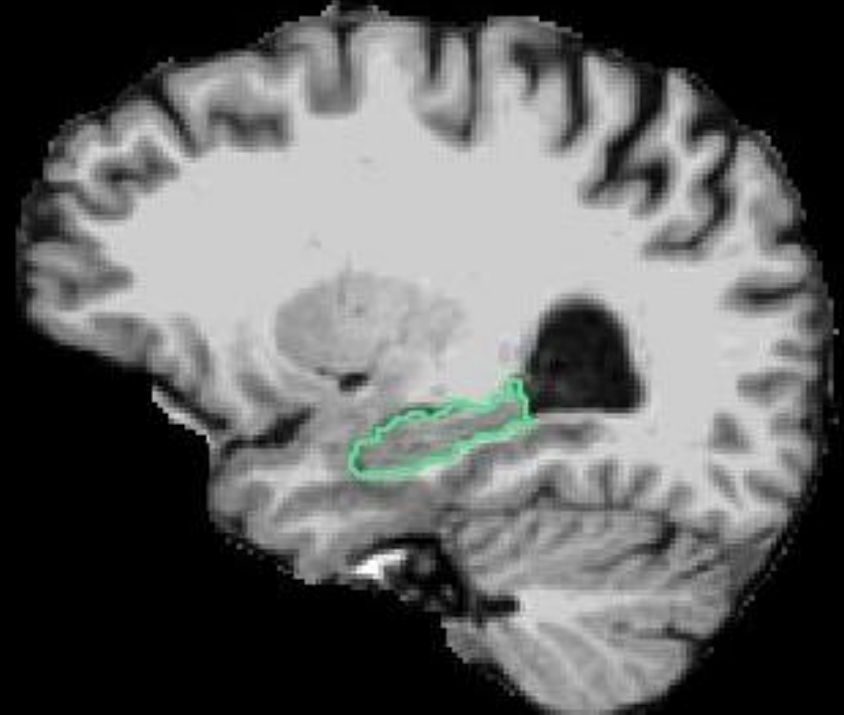

Method	Amygdala	Hippo GM	Fimbria / Alveus	Intralimbic Gyrus	Parahippo Gyrus
SNT	No	Yes	No	No	No
Freesurfer	Partial	Yes	Yes	Yes	Partial

Combining Tissue Classification and Automated ROIs (lobes, hippocampus)

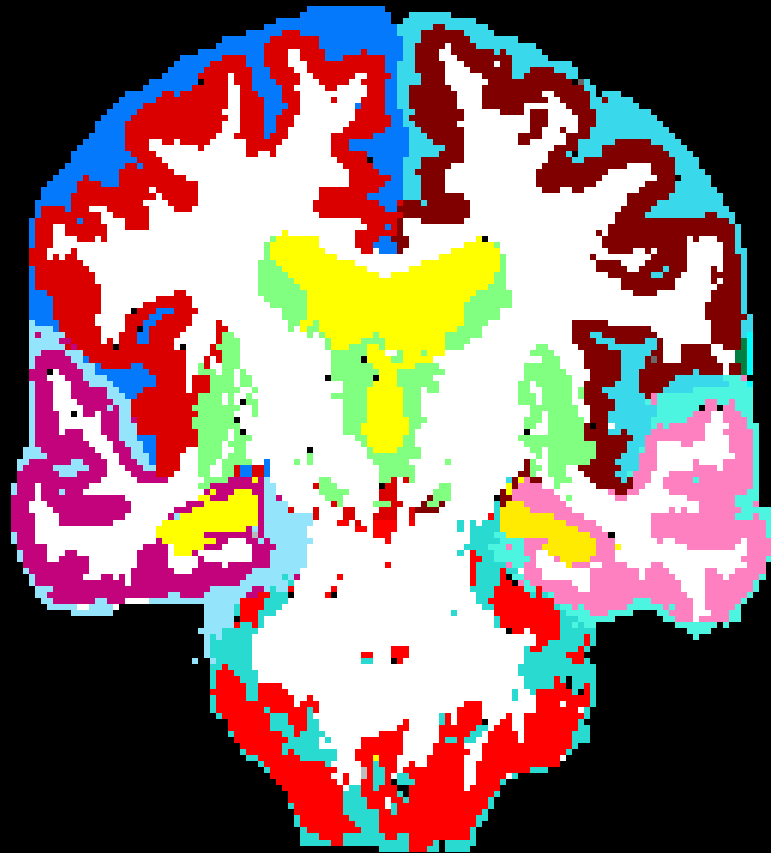

Comparison of hippocampal volume

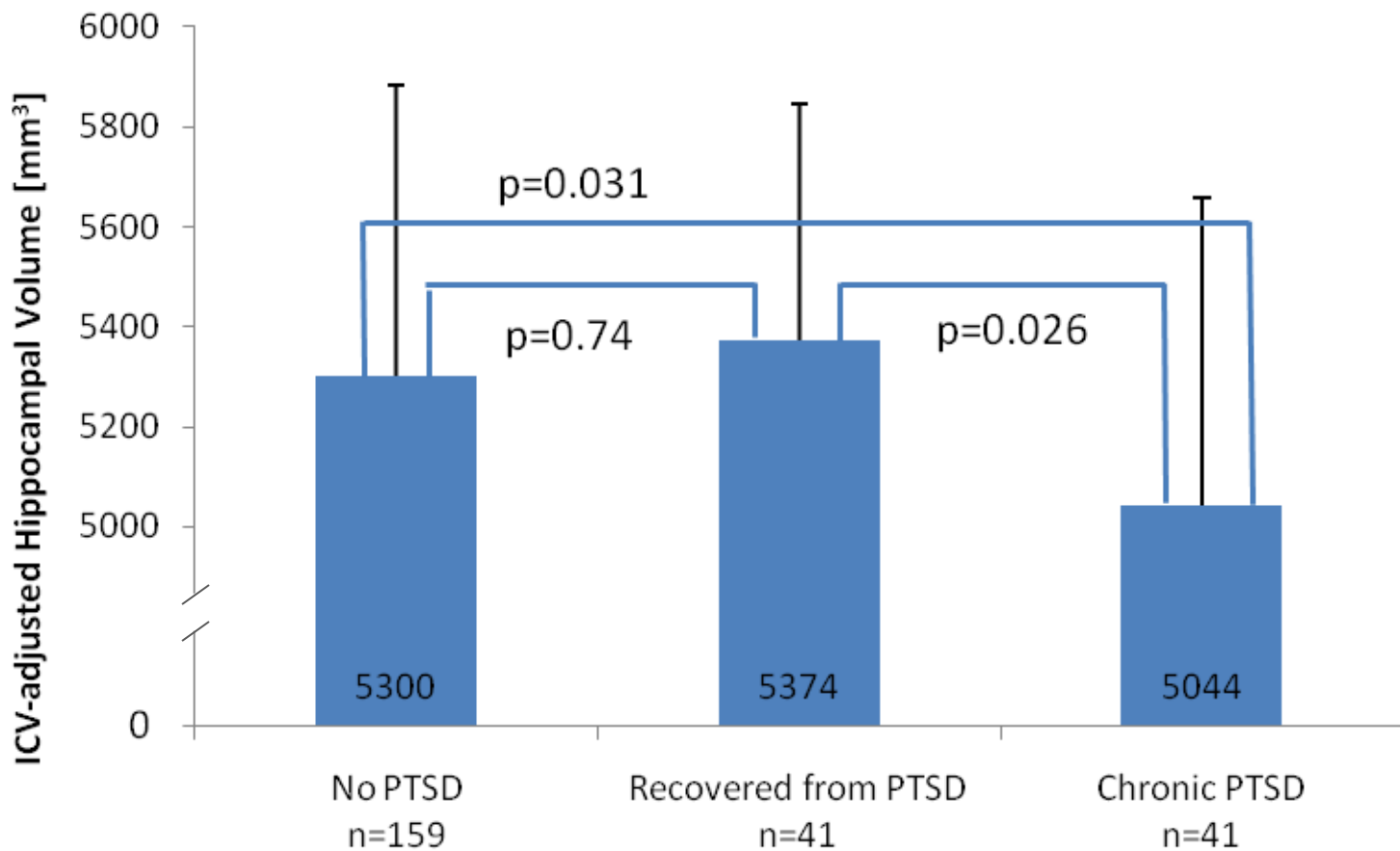

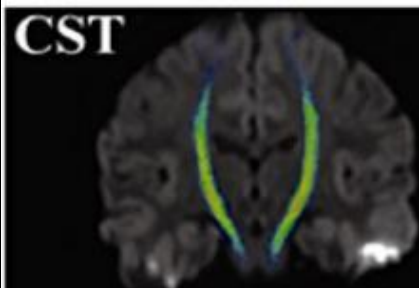

Taken from Hua et. al. 2008
11 tract based probabilistic
maps



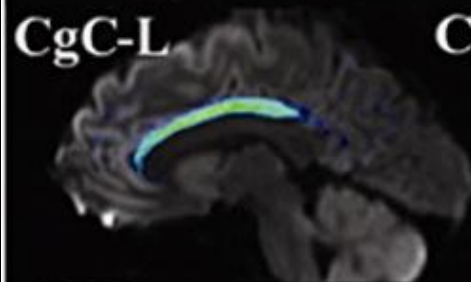

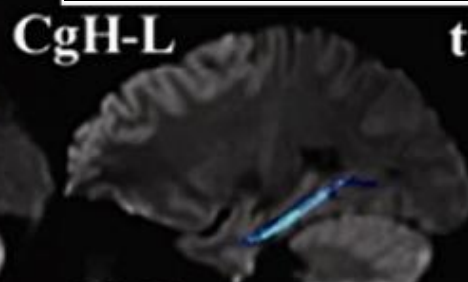

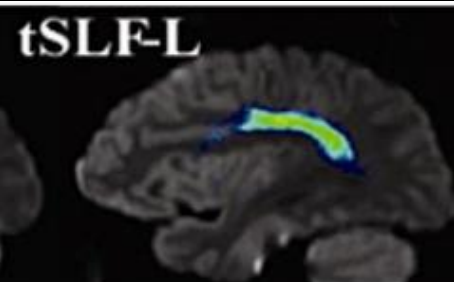

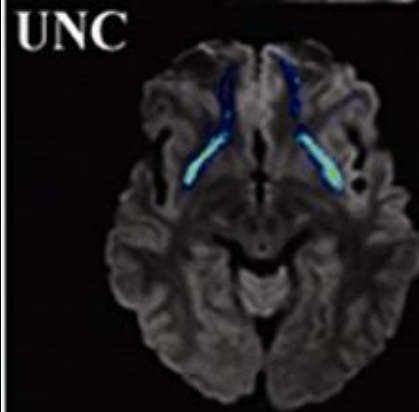

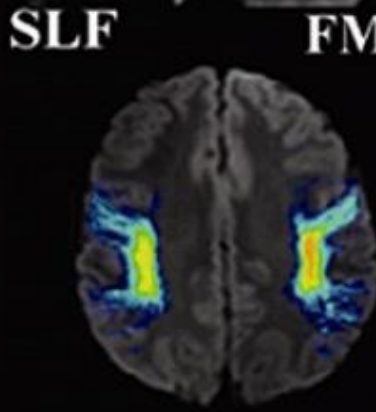

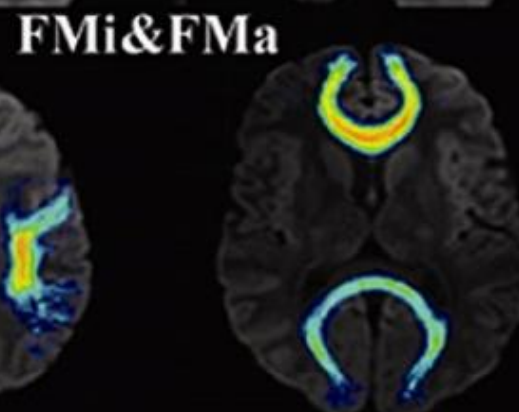

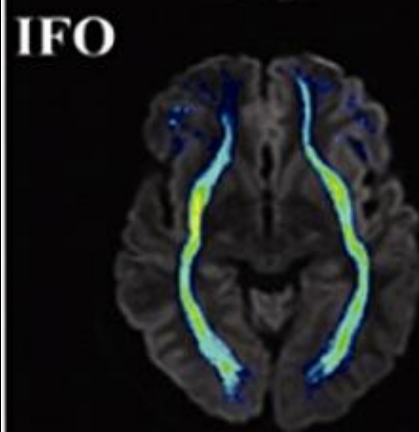

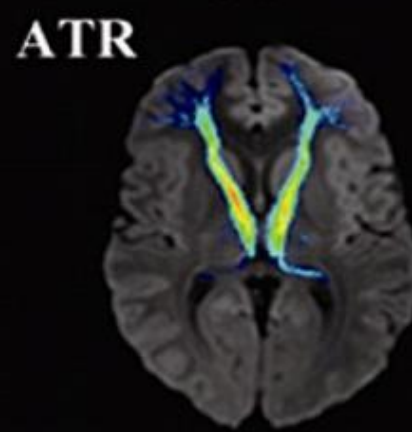

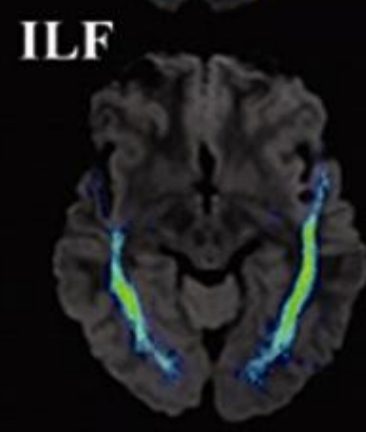

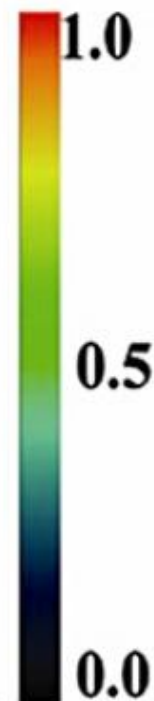

Auto Tract-of-Interest Measurement





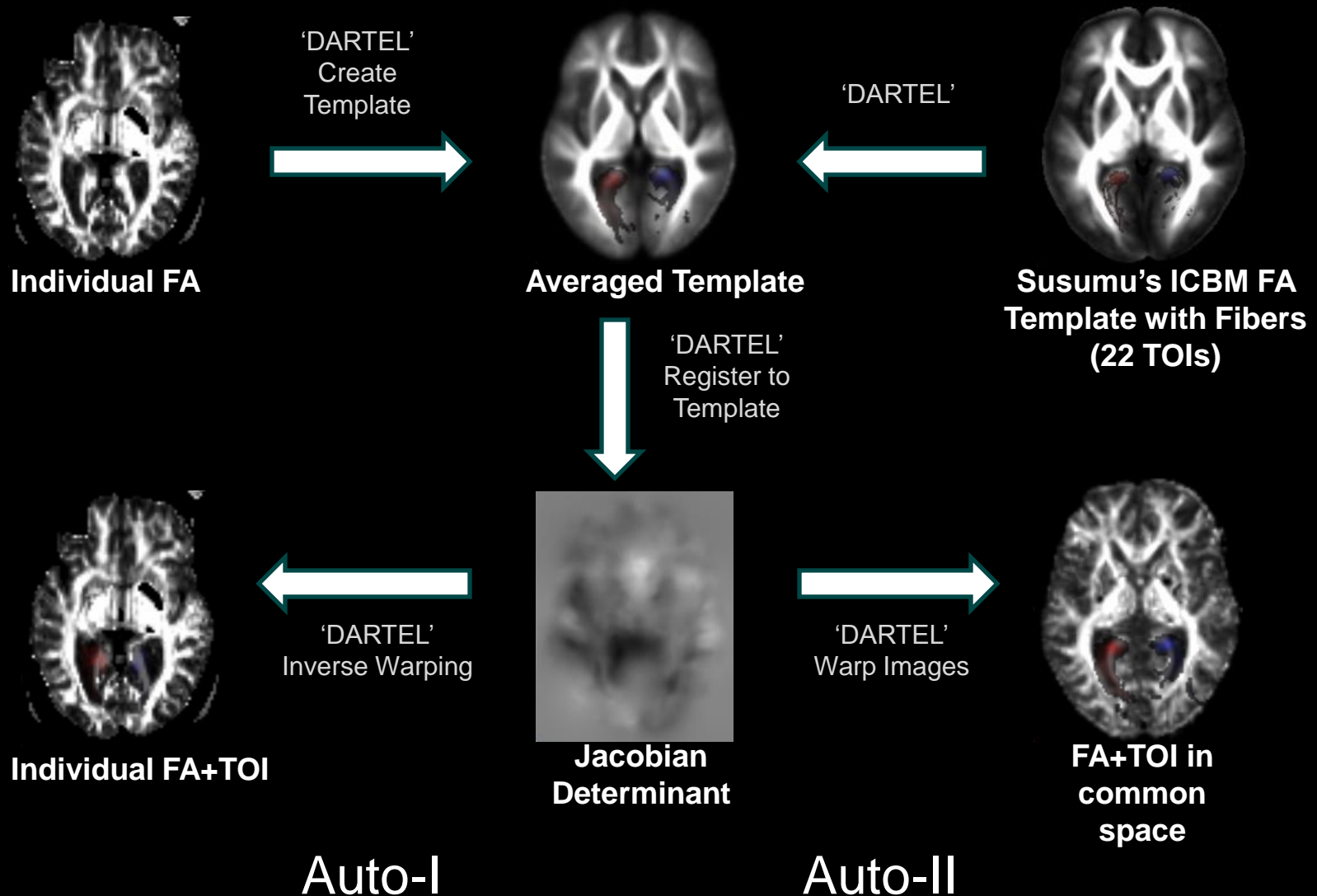

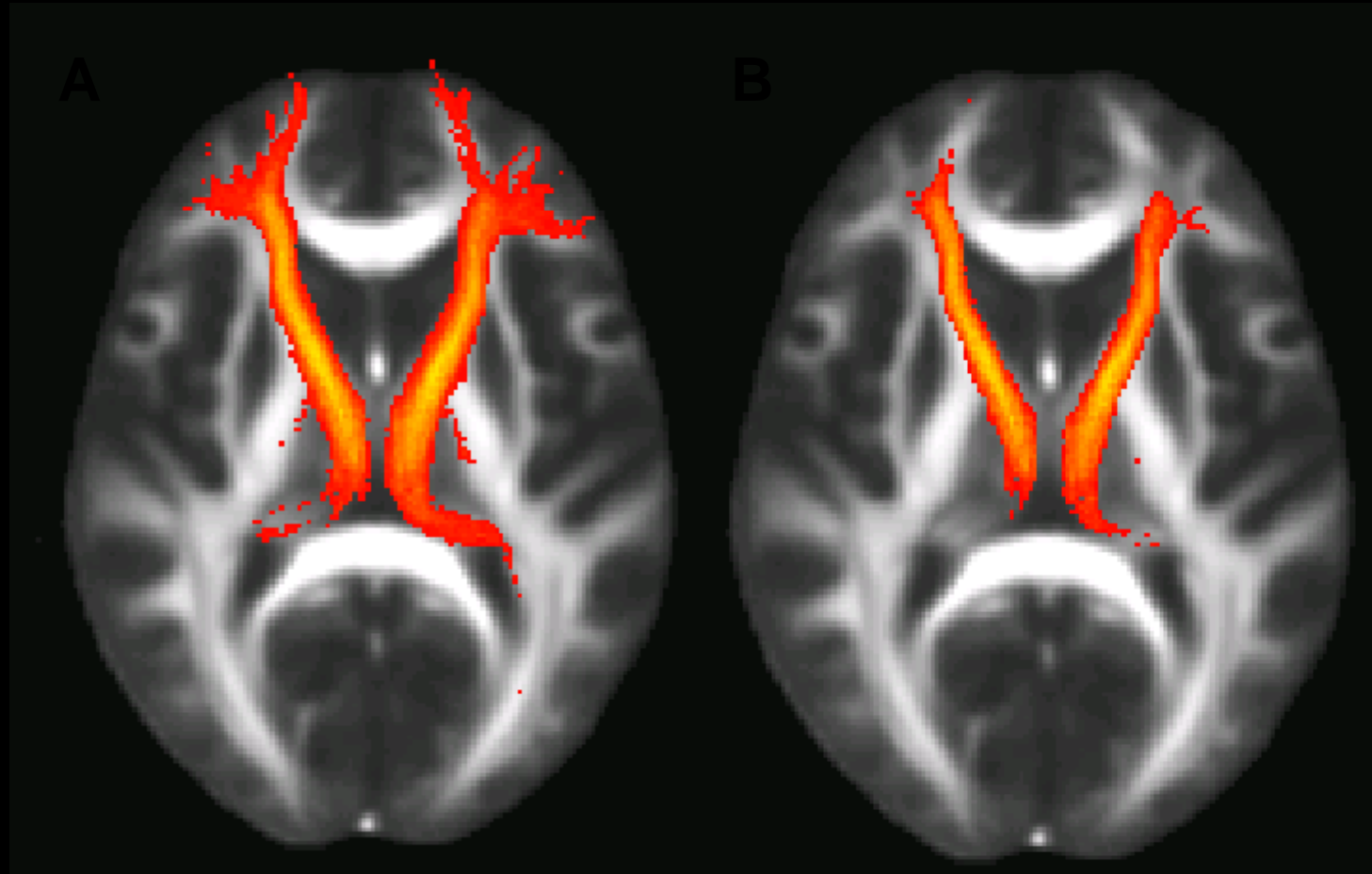

FA template image in MNI space with probabilistic tract-based ROIs of the anterior thalamic radiation (ATR) overlaid and thresholded at A) 5% and B) 20%

Auto-I findings in a large sample

92 subjects (32 CN / 30 AD / 30 MCI)

	CN (n=32)	MCI (n=30)	aMCI (n=15)	AD (n=30)	MCI<CN <i>p</i>	aMCI<CN <i>p</i>	AD<CN <i>p</i>
L. t.CG FA	0.36 (0.02)	0.36 (0.02)	0.35 (0.02)	0.33 (0.03)	n.s.	n.s.	<0.001
R. t.CG FA	0.37 (0.03)	0.37 (0.02)	0.37 (0.02)	0.34 (0.03)	n.s.	n.s.	<0.001
L. t.CG Vol [‰]	0.98 (0.15)	0.91 (0.13)	0.88 (0.12)	0.77 (0.15)	0.04	0.03	<0.001
R. t.CG Vol [‰]	1.10 (0.21)	1.04 (0.14)	1.02 (0.12)	0.84 (0.17)	n.s.	n.s.	<0.001

— Mean FA and fiber volume of the bilateral t.CG were significant reduced in AD vs. CN
 — In MCI vs. CN: No difference of mean FA was seen; but left t.CG were significantly atrophied



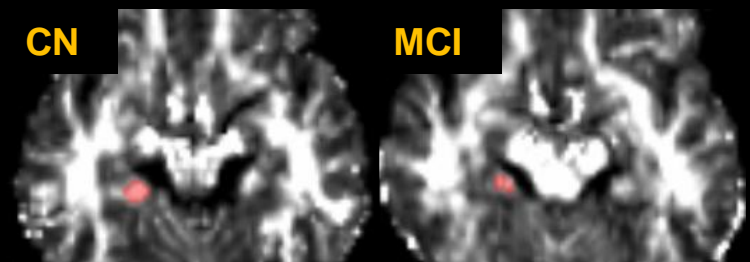

Limitations of Traditional Volumetrics

- User must choose ROIs *a priori*
- Disease or other clinical variable may affect a region of the brain not measured
- Common ROIs are affected by variety of diseases (low specificity)
- Effect may be localized; obscured in ROI
- Solutions:
 - Look at smaller ROIs (limit is voxel)
 - Identify *spatial pattern* of effects

Methods II: Manual Subfield Marking



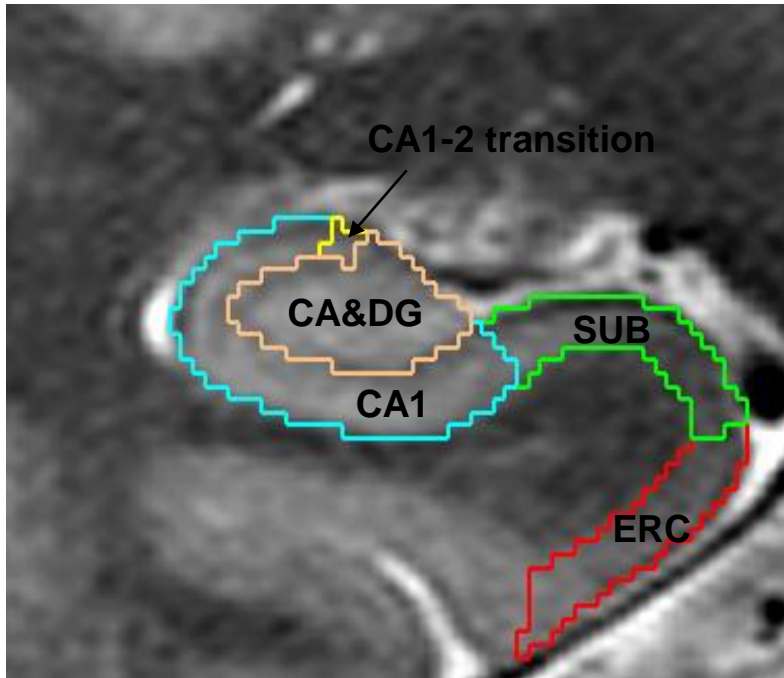

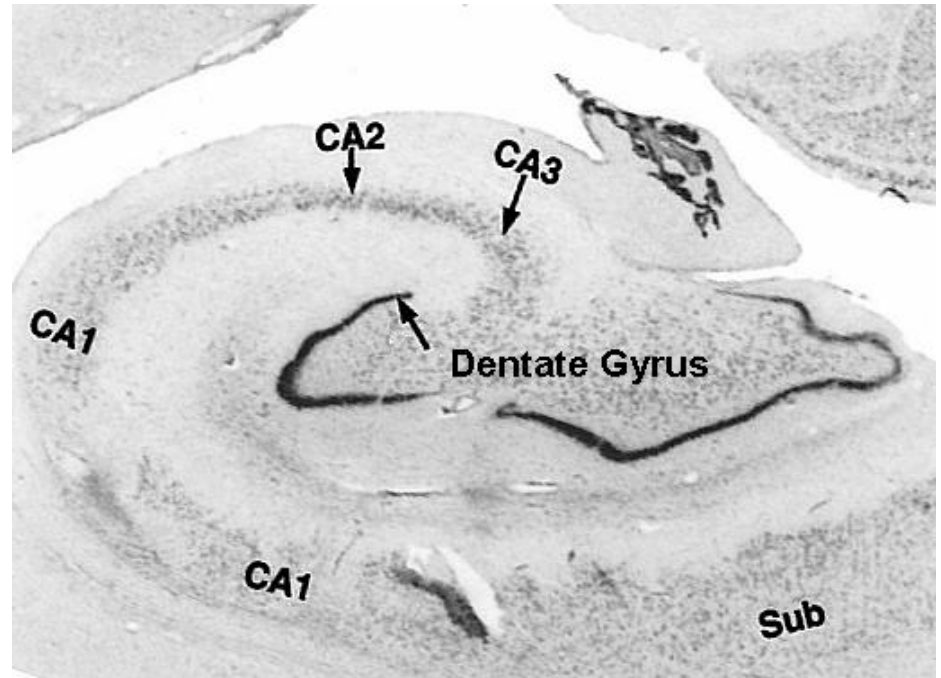

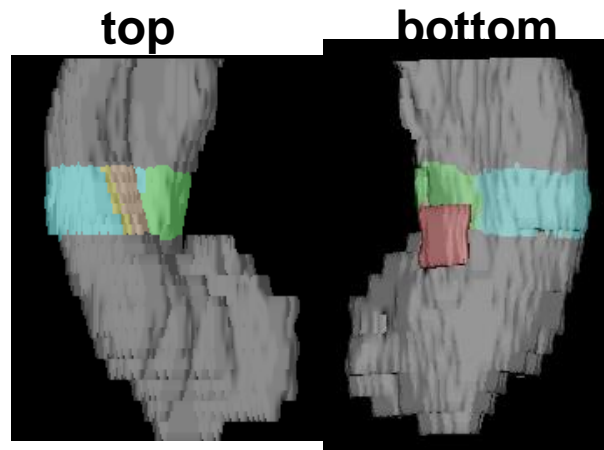

Results I: PTSD Effect on Hippocampus



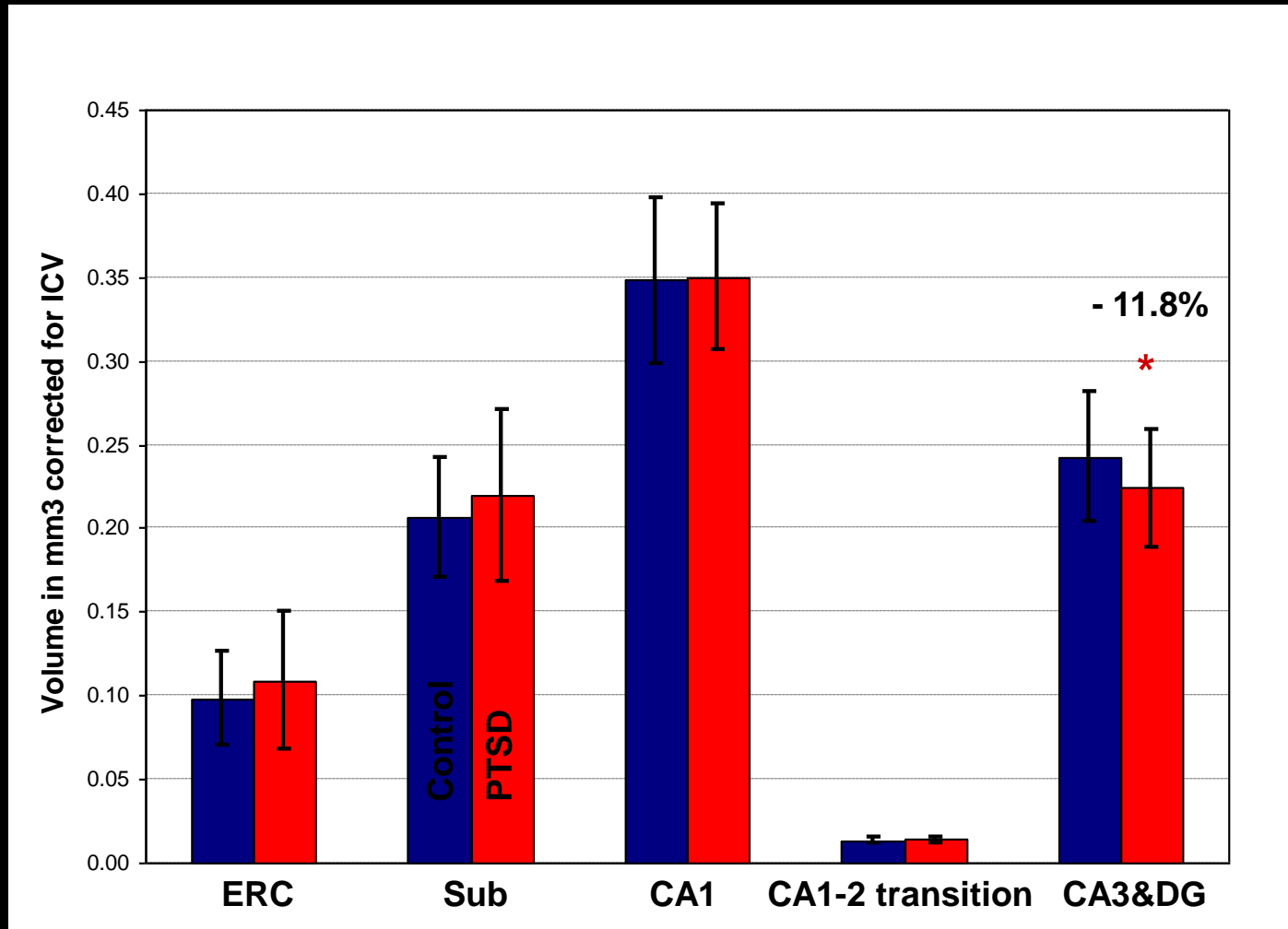

Wang et al. Arch Gen Psychiatry 2010, 67: 296 - 303

Voxel-Based/Deformation Morphometry

- Automated
- Suited for discerning patterns of structural change
- Explore location and extent of variation
- Use nonlinear registration or “warping” of images
 - Within: capture changes in brain over time
 - Between: measure deviation from atlas brain
 - relate anatomy to clinical/functional variables
- Statistics are computed on each voxel
- Low power

Voxel-wise Morphometry

- Produce a map of statistically significant differences among populations of subjects.
 - e.g. compare a patient group with a control group.
 - or identify correlations with age, test-score etc.
- Images are pre-processed so that corresponding regions of the brain are in spatial alignment

Pre-processing for Voxel-Based Morphometry (VBM)



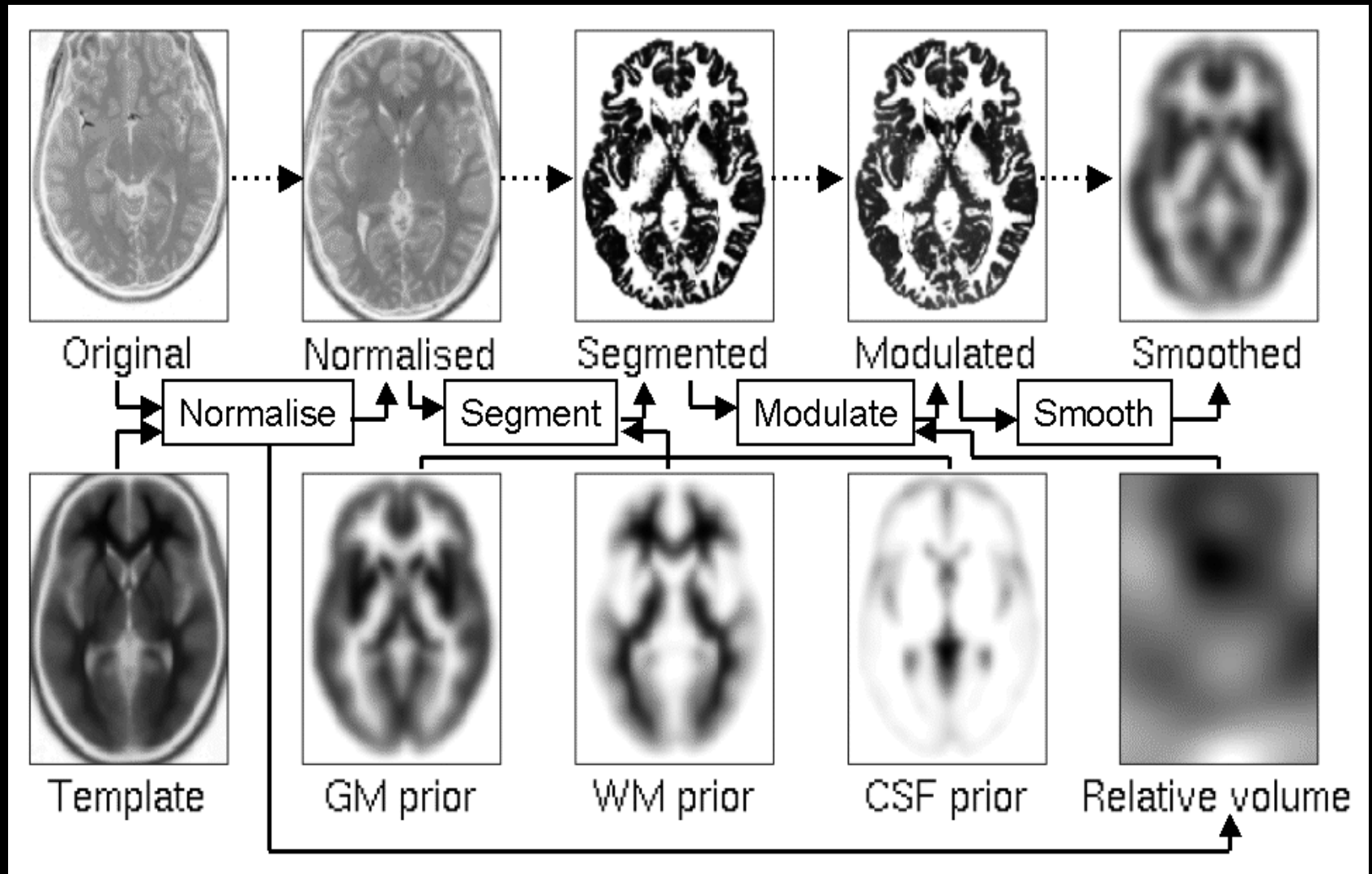

Voxel-wise Statistics



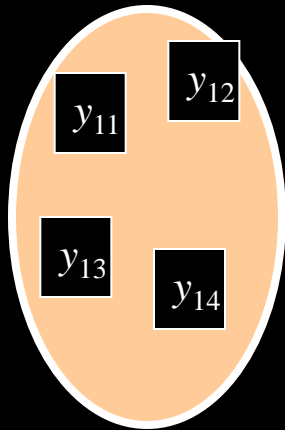

Map 1;
diagnosis 0
age 65
score 16



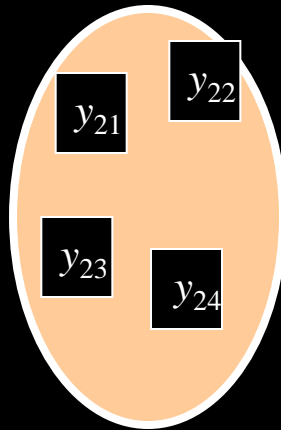

Map 2;
diagnosis 1
age 68
score 8



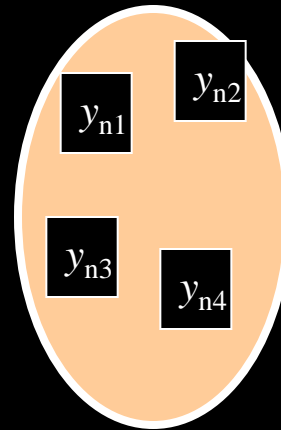

Map n;
diagnosis 1
age 73
score 4

$$\begin{bmatrix} y_{11} \\ y_{21} \\ \vdots \\ y_{n1} \end{bmatrix} = \begin{bmatrix} 0 & 65 & 16 & 1 \\ 1 & 68 & 8 & 1 \\ & & \ddots & \\ 1 & 73 & 4 & 1 \end{bmatrix} \begin{bmatrix} \beta_{diag1} \\ \beta_{age1} \\ \beta_{score1} \\ \beta_{int1} \end{bmatrix}$$

$$\begin{bmatrix} y_{12} \\ y_{22} \\ \vdots \\ y_{n2} \end{bmatrix} = \begin{bmatrix} 0 & 65 & 16 & 1 \\ 1 & 68 & 8 & 1 \\ & & \ddots & \\ 1 & 73 & 4 & 1 \end{bmatrix} \begin{bmatrix} \beta_{diag2} \\ \beta_{age2} \\ \beta_{score2} \\ \beta_{int2} \end{bmatrix}$$



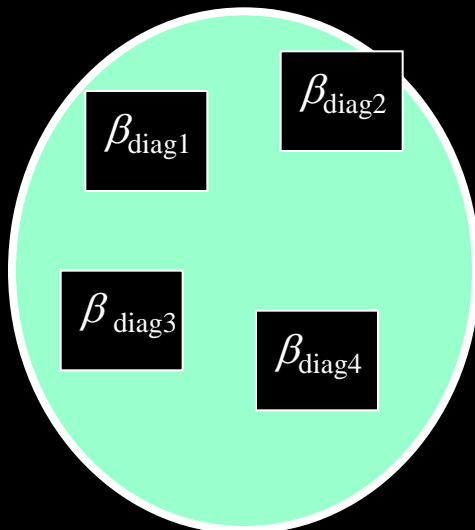

**coefficient maps
for each variable**



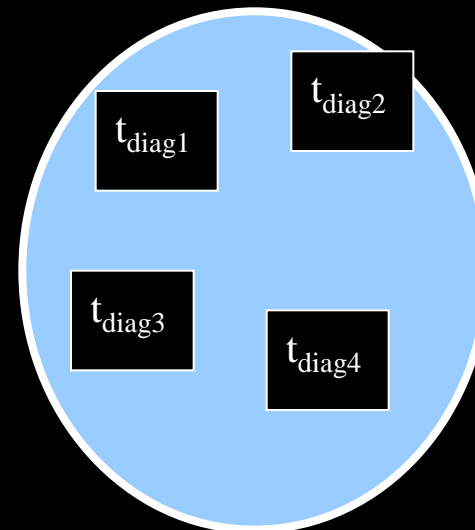

**statistic maps
for each variable**

AD and FTD Gray Matter Density

AD



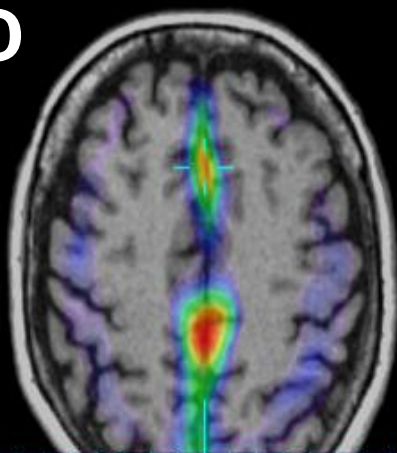

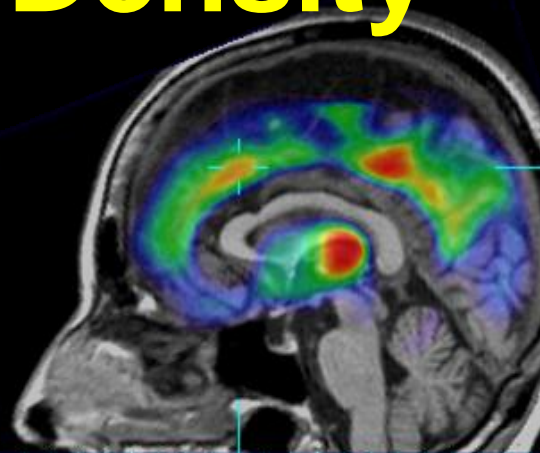

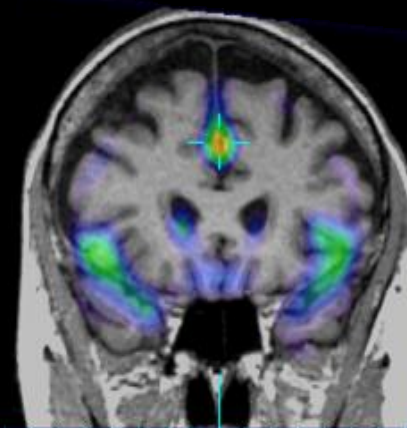

10.0mm
Ref

Ref

FTD



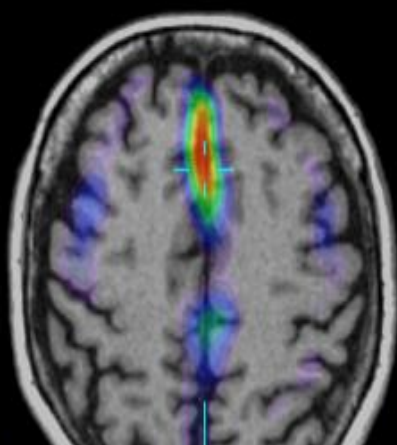

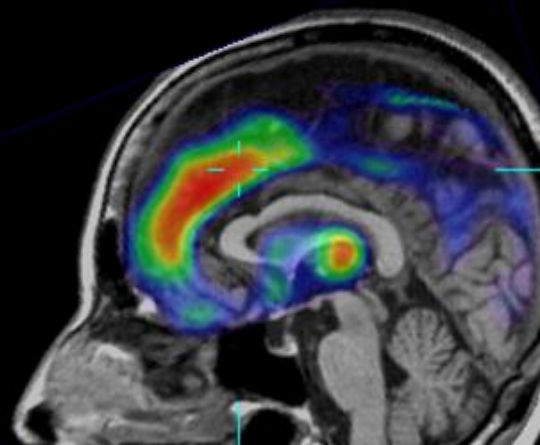

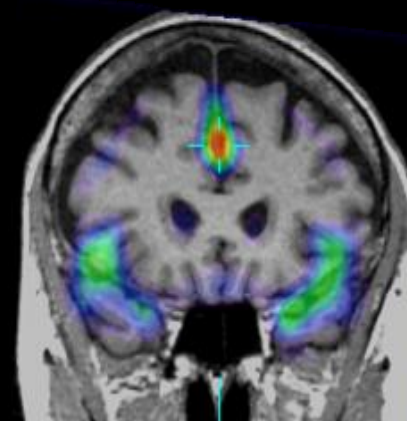

10.0mm

Reduction in Mean Local Gray Matter Density

5%



20%

12mm Gaussian Density Filter

20mm B-Spline Warp

Some Explanations of the Differences



Thickness



Folding



Misclassification



Misregistration



Limitations of VBM

- Voxel based morphometry (VBM)
 - confuses tissue volume loss and displacement
 - relies on the automated segmentation of images
 - regions of abnormal WM may be incorrectly classified as GM
 - segmentation of subcortical structures can be problematic due to mixing of GM and WM
- VBM is a flawed method for investigating white matter (WM) loss or subcortical involvement.

Ambiguities in Interpreting VBM results

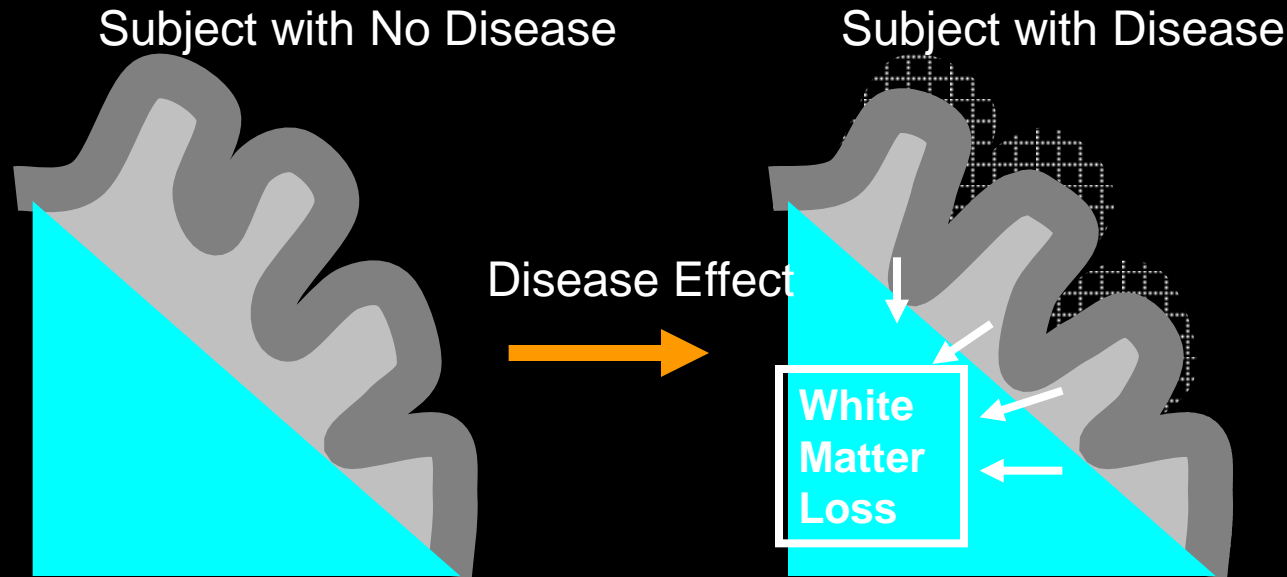

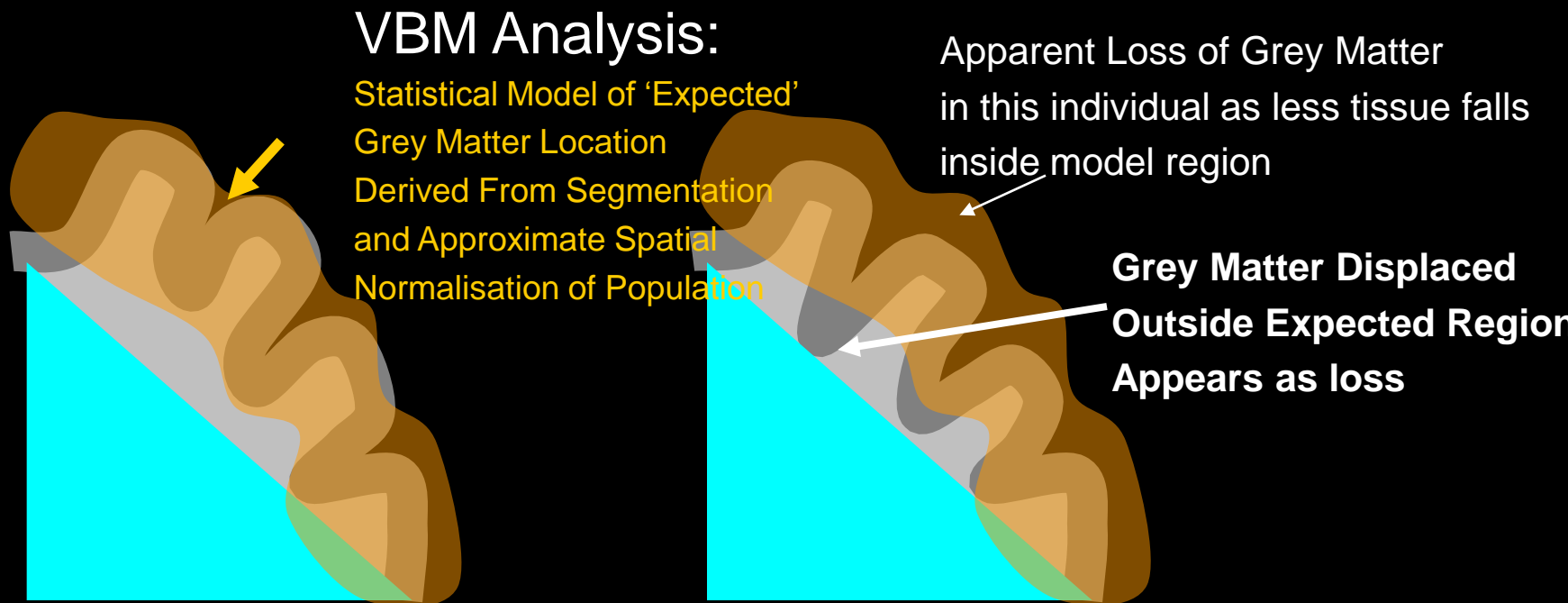

Comparing VBM to Deformation Morphometry

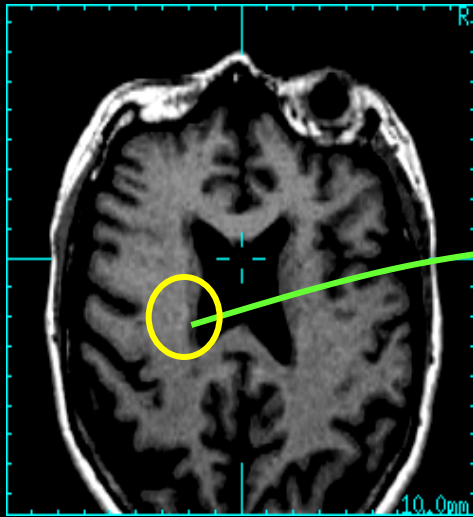

Coarse Non-Rigid Transformation

Compare Regional Stats: e.g. Gray Matter Density

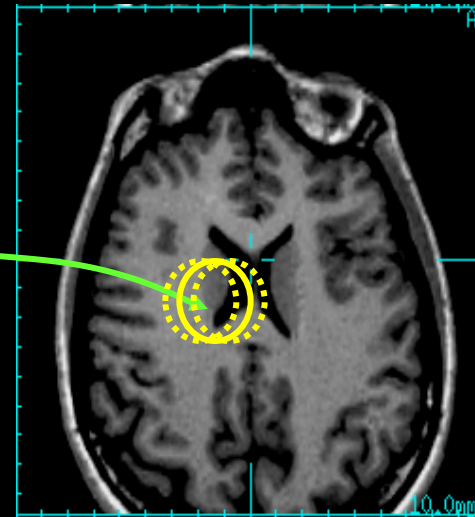

Voxel Morphometry



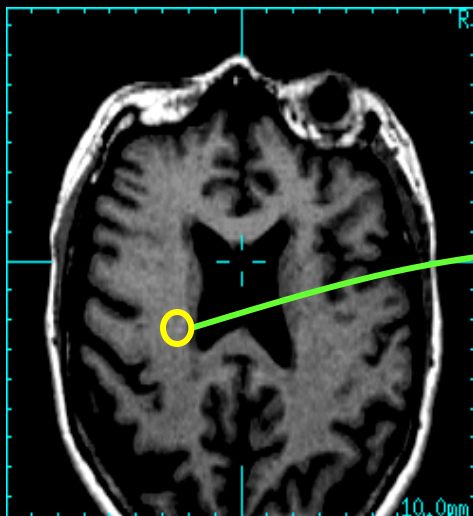

Fine+Accurate Nonlinear Transformation

Transformation Describes All Differences



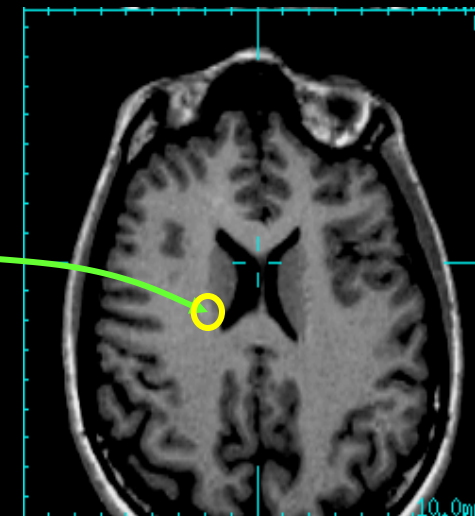

Deformation or Tensor Morphometry

Creating Deformation Maps

Step 1: Nonlinear Registration

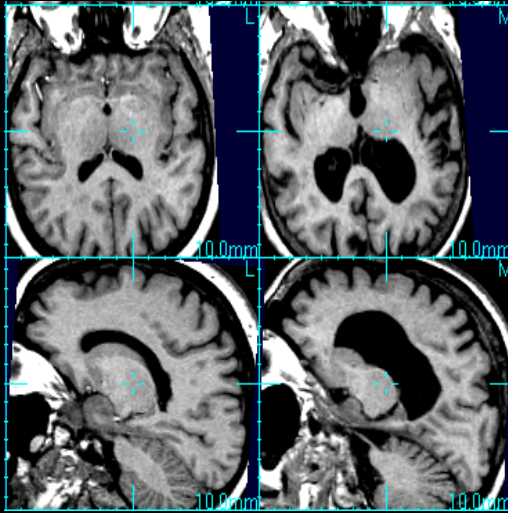

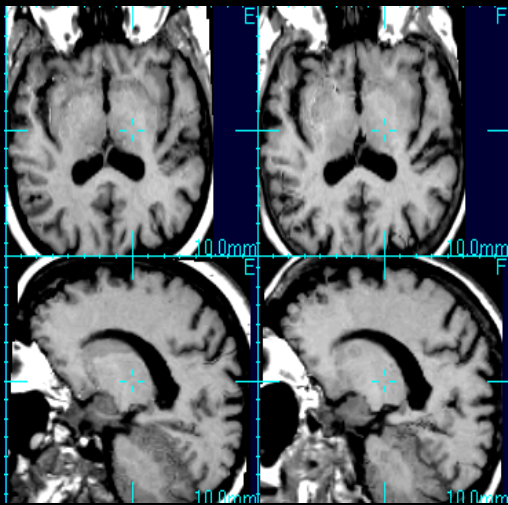

Step 2: Determinant of Jacobian Matrix at each voxel, giving the pointwise volume change at each point

$$|J(x_1, y_1, z_1)| = \begin{vmatrix} \frac{dx_1}{dx_2} & \frac{dx_1}{dy_2} & \frac{dx_1}{dz_2} \\ \frac{dy_1}{dx_2} & \frac{dy_1}{dy_2} & \frac{dy_1}{dz_2} \\ \frac{dz_1}{dx_2} & \frac{dz_1}{dy_2} & \frac{dz_1}{dz_2} \end{vmatrix} = \frac{V_1}{V_2}$$



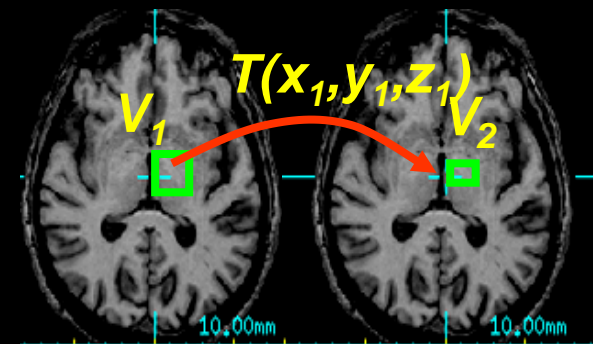

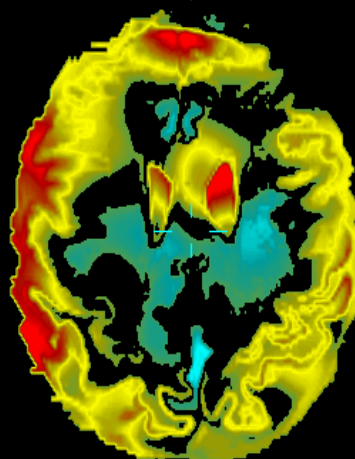

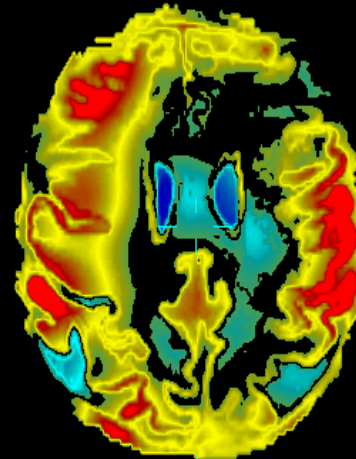

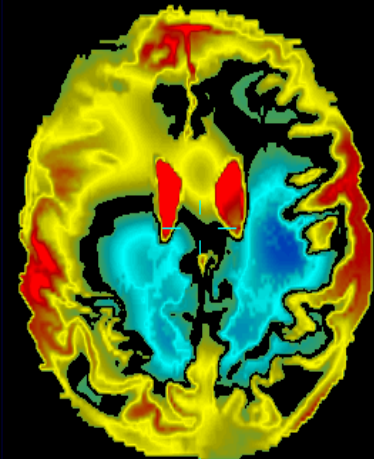

More about the Jacobian



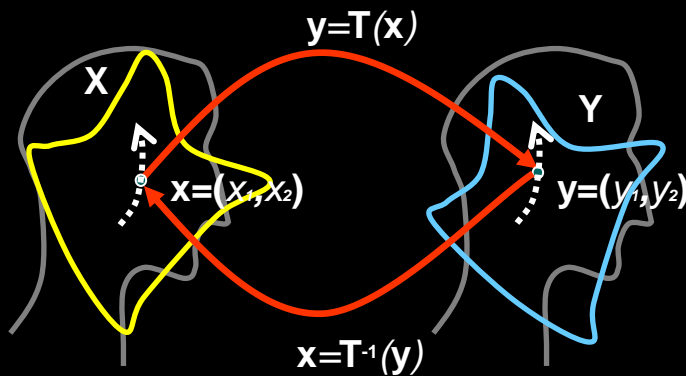

When moving in a path across one anatomy, how quickly are we moving in each axis in the other anatomy?

Summarized by the Jacobian Matrix of partial derivatives

$$|J(x_1, y_1, z_1)| = \frac{V_2}{V_1} > 1, \text{ voxel expansion}$$

$$|J(x_1, y_1, z_1)| = \frac{V_2}{V_1} < 1, \text{ voxel shrinkage}$$

Reference



Target



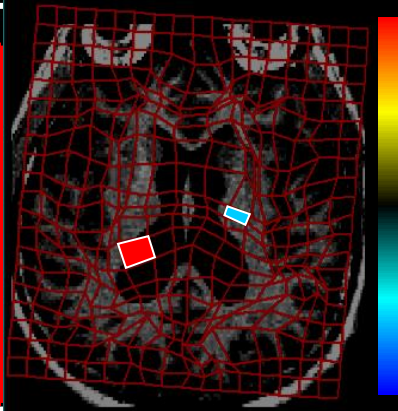

Jacobian or log Jacobian?

- $0 \leq |J| < \infty$; log transform normalizes distribution

$|J|$



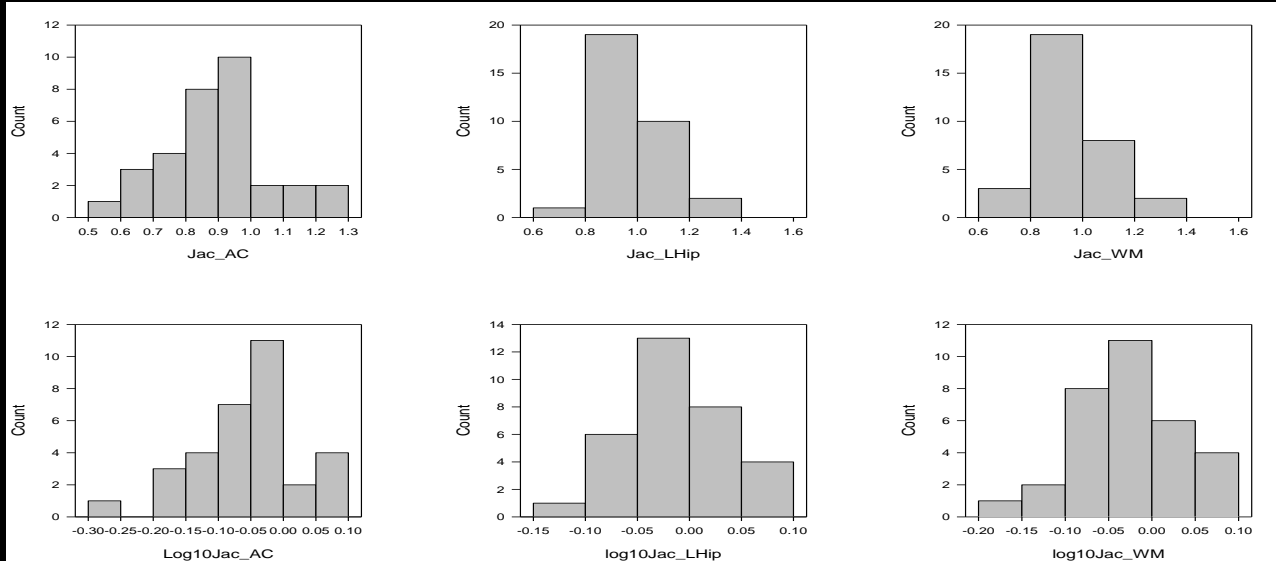

32 controls; all distributions pass tests for normality

- Equal probabilities to expansions and shrinkages that are reciprocals, i.e.
 - $|J|=0.5$, $\log_{10}|J|=-0.3$
 - $|J|=2.0$, $\log_{10}|J|= 0.3$

Age
 β -map



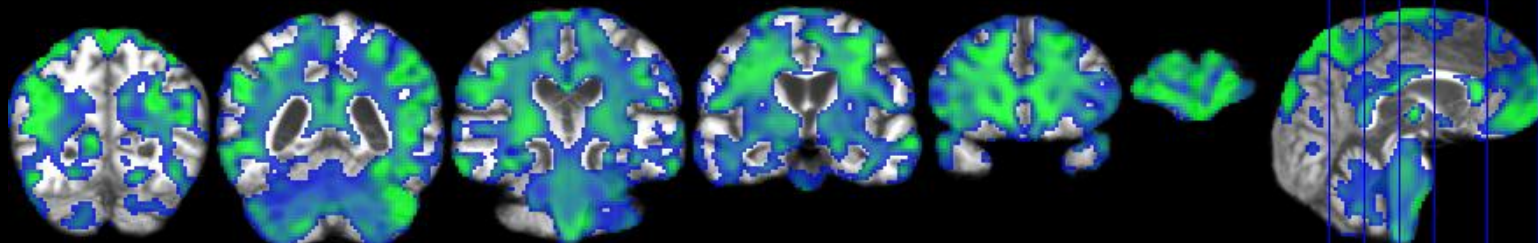

$\log_{10}|J|$



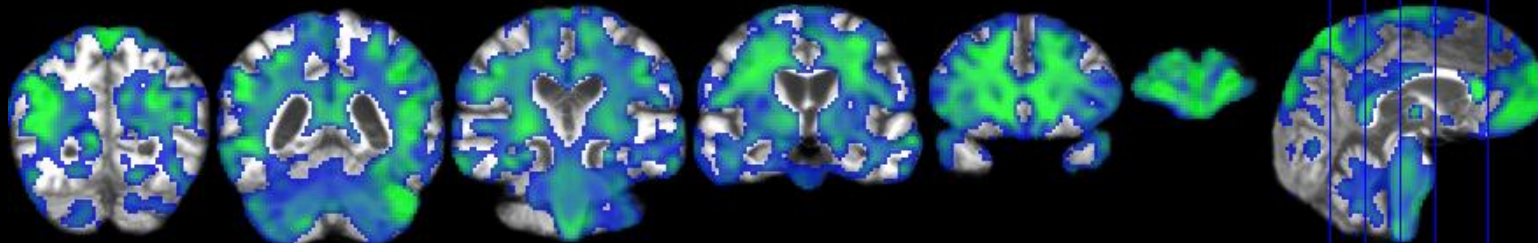

Age
T-map



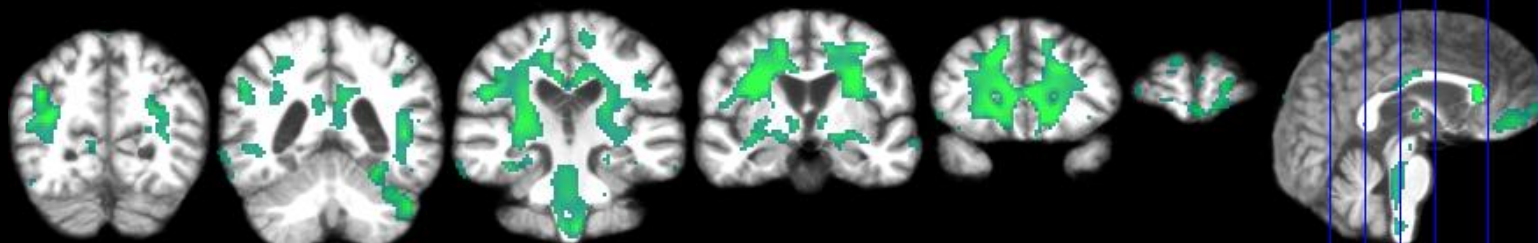

$\log_{10}|J|$



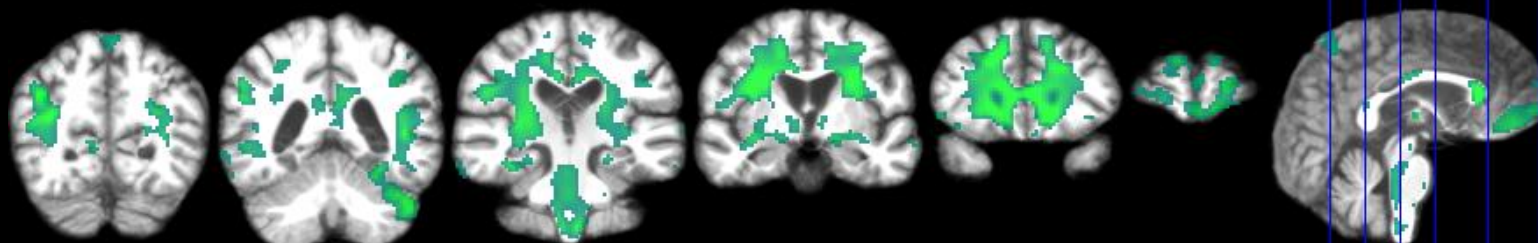

If your data are normal, choice of $|J|$ or $\log_{10}|J|$ matter of preference.

Group Comparisons of Between Subject Differences using Deformation Morphometry

FTD

- Clinical subtype of frontotemporal lobar degeneration
- Impairment of personal conduct and social behavior
- Sometimes presents with ALS
- Postmortem studies show that atrophy:
 - begins in frontal lobe,
 - extends into the anterior temporal lobes and basal ganglia,
 - eventually involves subcortical structures,
 - white matter is prominently affected.

Methods

	Age	CDR	MMSE
CN (N=22)	63 7	0	29.3 2.2
FTD (N=22)	63 6	1.12 0.69	23.1 7.0

- Deformation maps created from baseline MRI
- Dependent variables were deformation maps
- Independent variables: group and head size



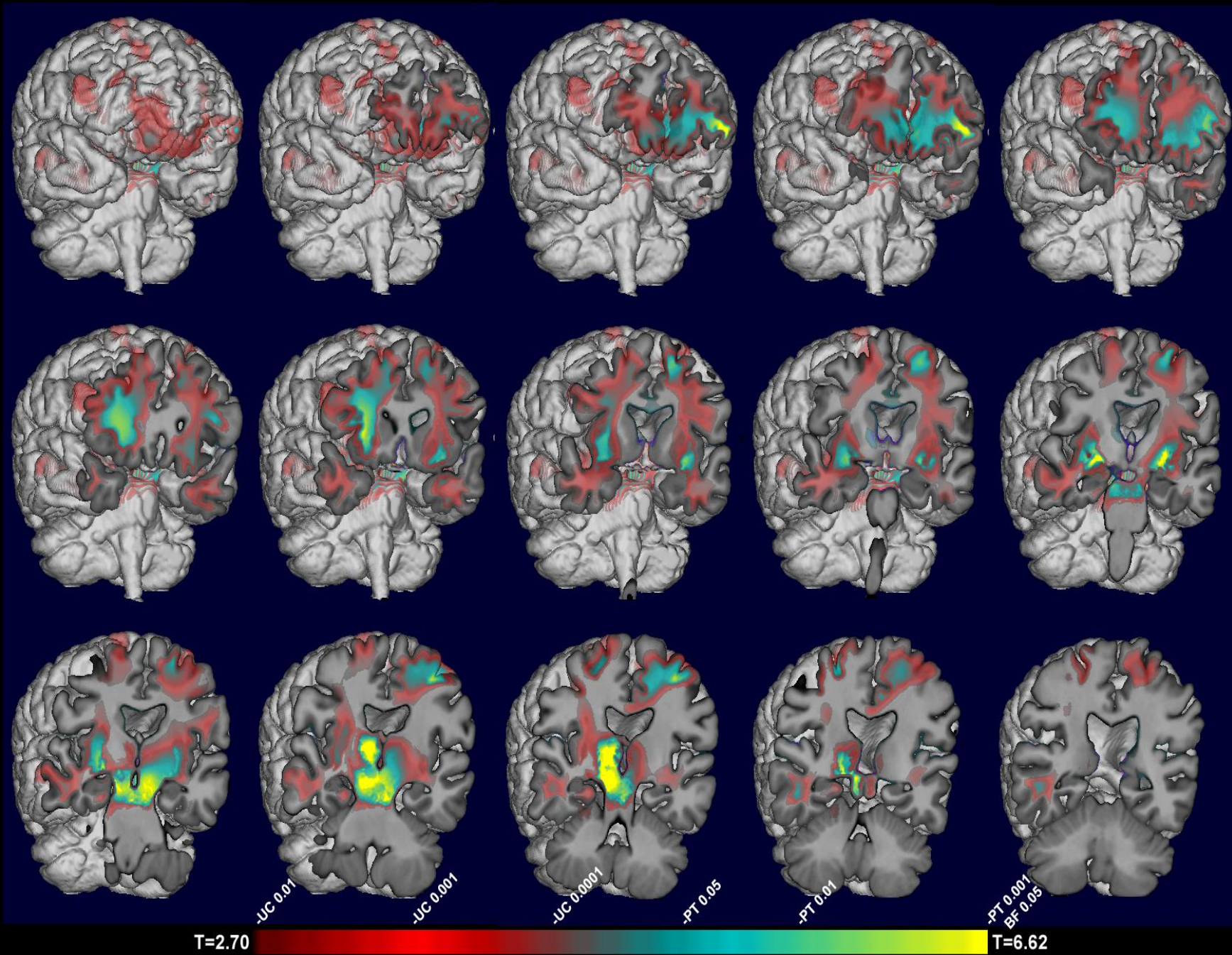

Don't Forget to Examine the Map of Estimated Effects!

ROI Estimates in Voxel Morphometry



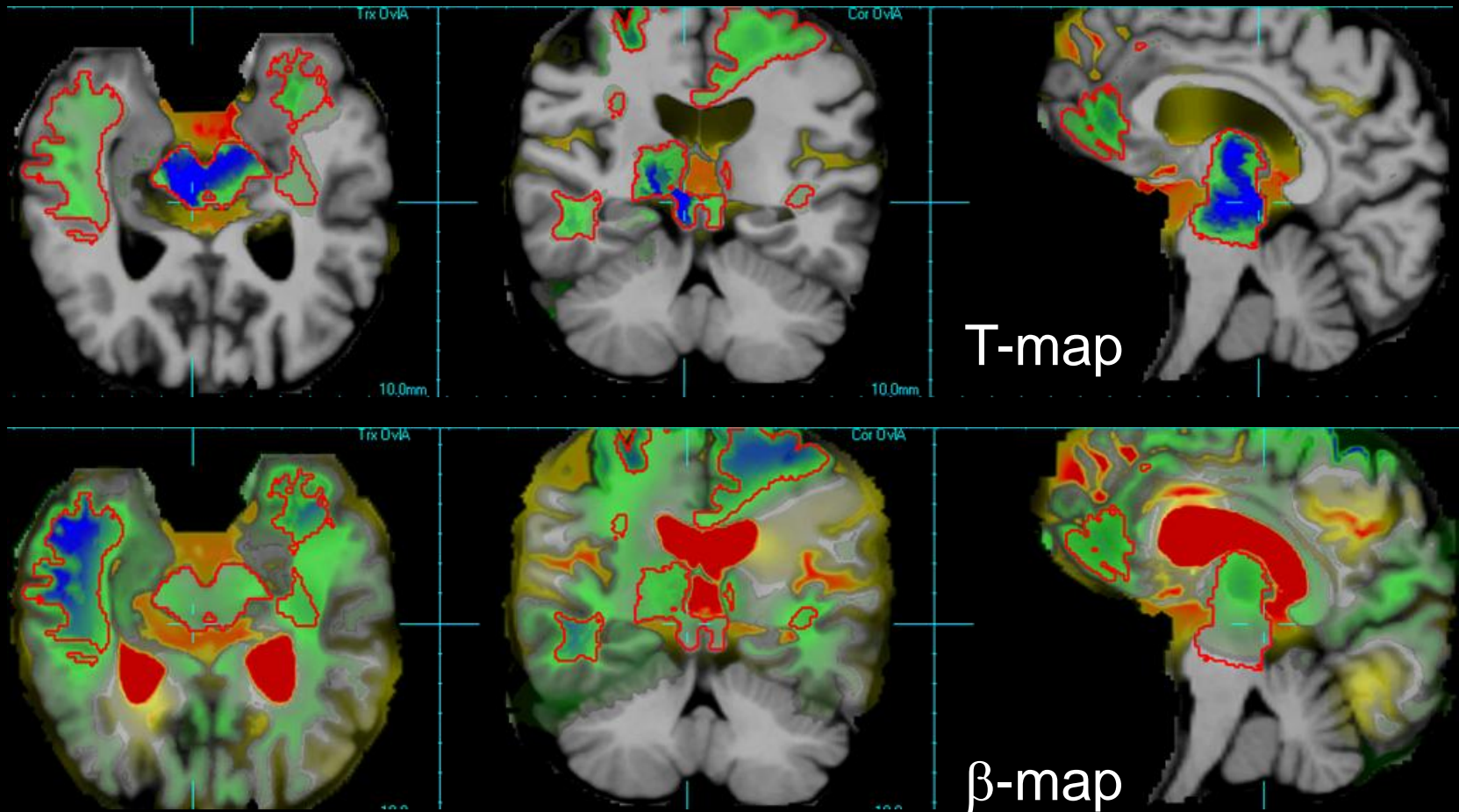

1-50% contraction/expansion

Magnitude of Atrophy

We observed tissue reductions of:

- 34% in the ventromedial frontal region
- 26% in the thalamic region
- 10% in the brainstem region
- 35% in the temporal region (not as significant)
 - Could be poor alignment of structures
 - Inconsistent spatial pattern of atrophy, consistent with considerable variability of clinical features of FTD
- No significant atrophy of parietal or occipital lobes

Validation:

ROI Volumes on 10 FTD vs 10 CN

	CN	FTD	%Reduction	p-value
%Frontal Lobe	34.5 ± 1.0	31.9 ± 2.27	7.5	0.003
%Temporal Lobe	16.3 ± 1.0	16.3 ± 1.0	0	0.85
%Brainstem midsagittal	$0.086 \pm 7.65\text{E-}05$	$0.076 \pm 7.46\text{E-}05$	11.6	0.006

Volumes expressed as % of intracranial volume

Group Differences of Within Subject Changes for Longitudinal Studies

Deformation Morphometry

Creation of Maps of Longitudinal Deformation

Step 1: Within
subject
registration
between
timepoints



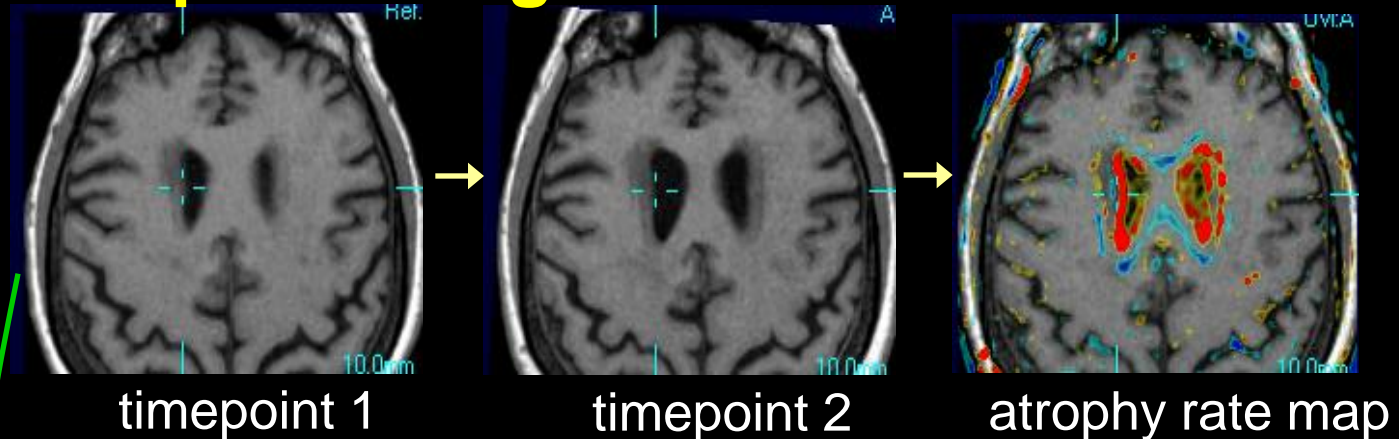

Step 2: Subject
to atlas
registration



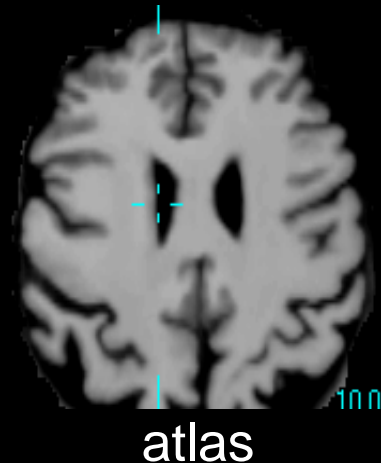

Step 3:
Combine
registrations

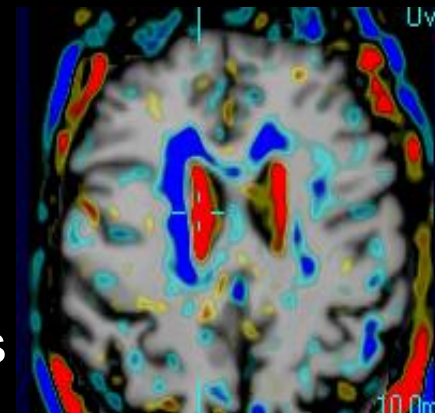

PTSD Question

- Samuelson reported greater cognitive decline in PTSD
 - Delayed facial recognition (WMS-III Faces II)
 - Working memory (Digit Span)
- Is there progressive brain shrinkage with PTSD?
- Longitudinal images and neuropsychological data were analyzed to:
 - Determine the extent to which PTSD accelerates brain atrophy

Example PTSD-

Interscan Interval 4.1 yrs



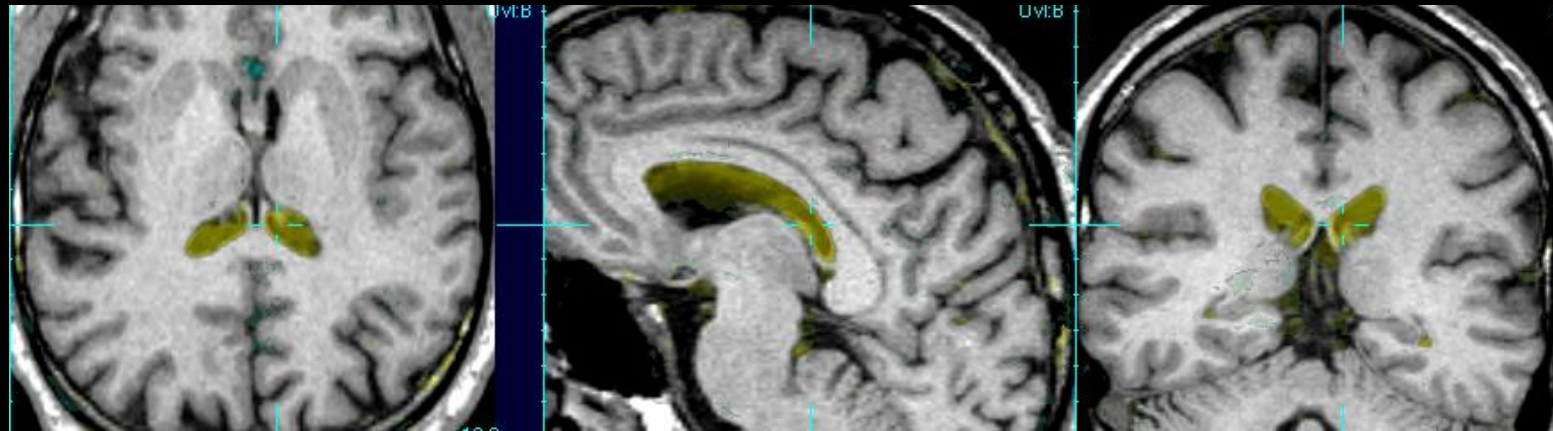

atrophy rate map



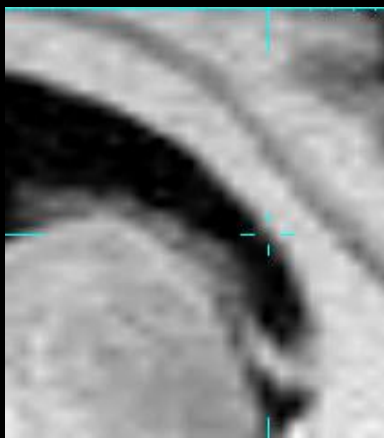

timepoint 1



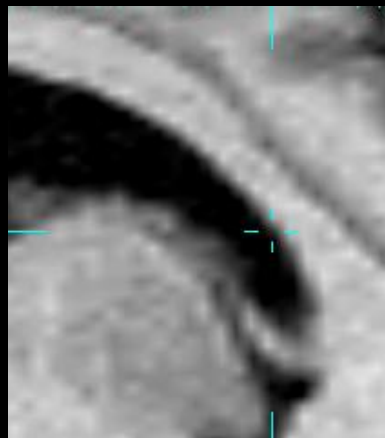

timepoint 2

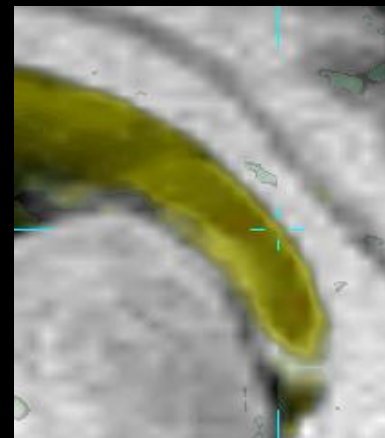

atrophy rate map



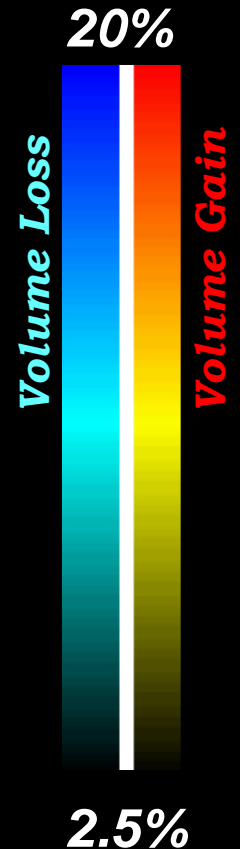

Example PTSD+

Interscan Interval 3.9 yrs



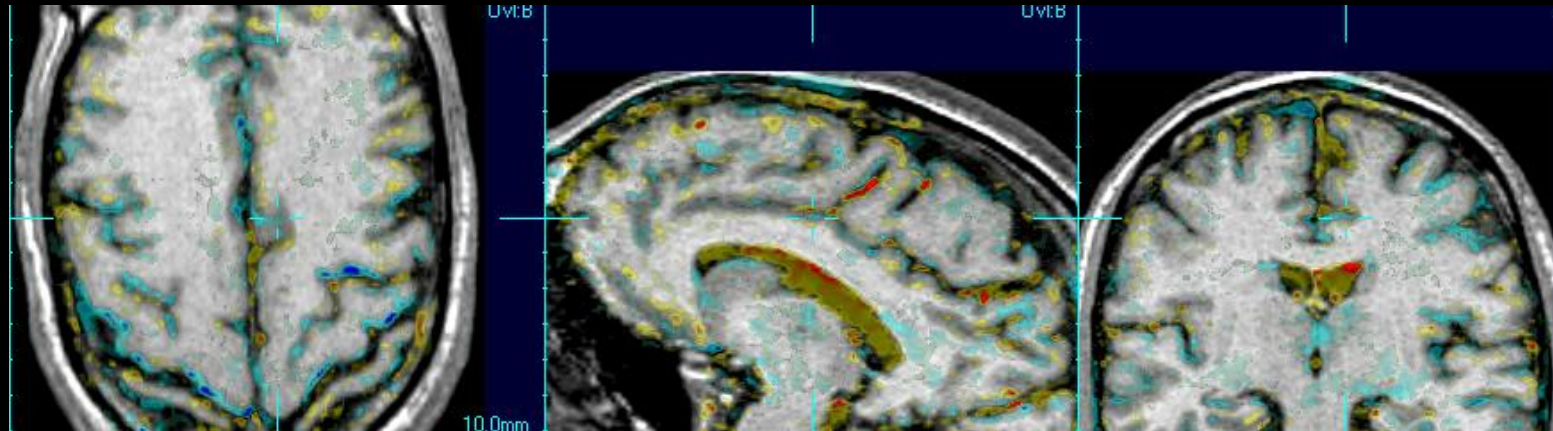

atrophy rate map



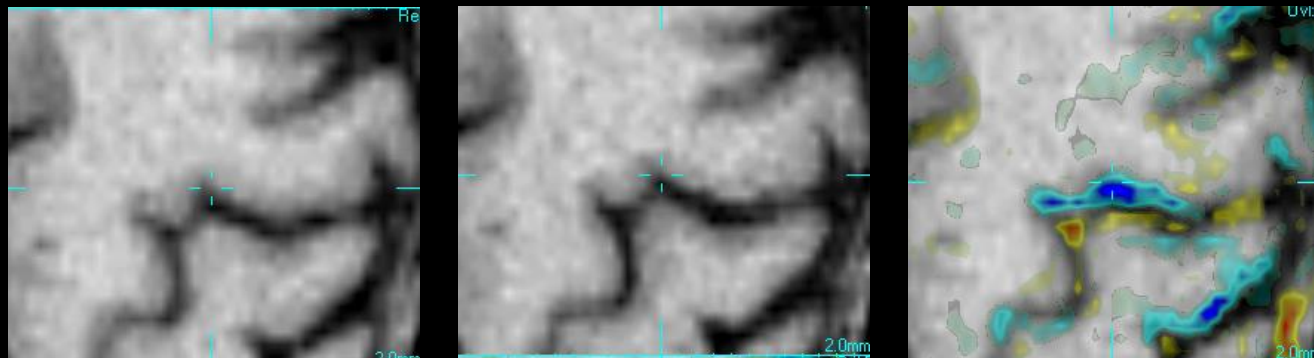

timepoint 1

timepoint 2

atrophy rate map

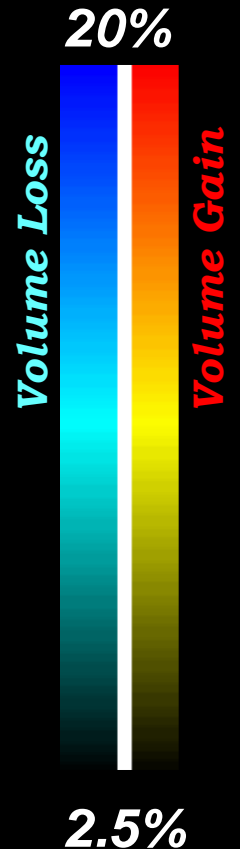

Average Rate of Atrophy



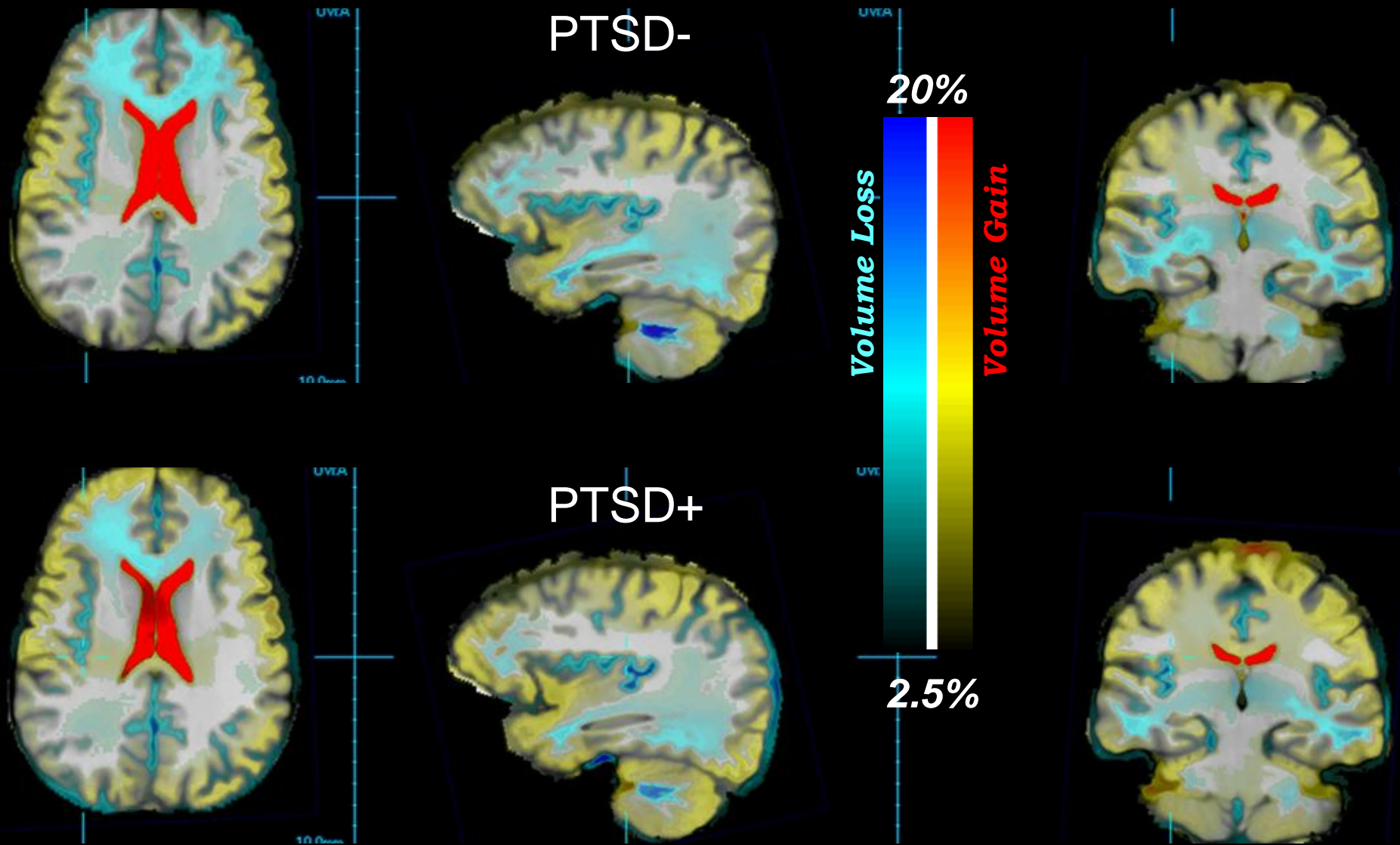

PTSD- vs. PTSD+

Map of T-statistics



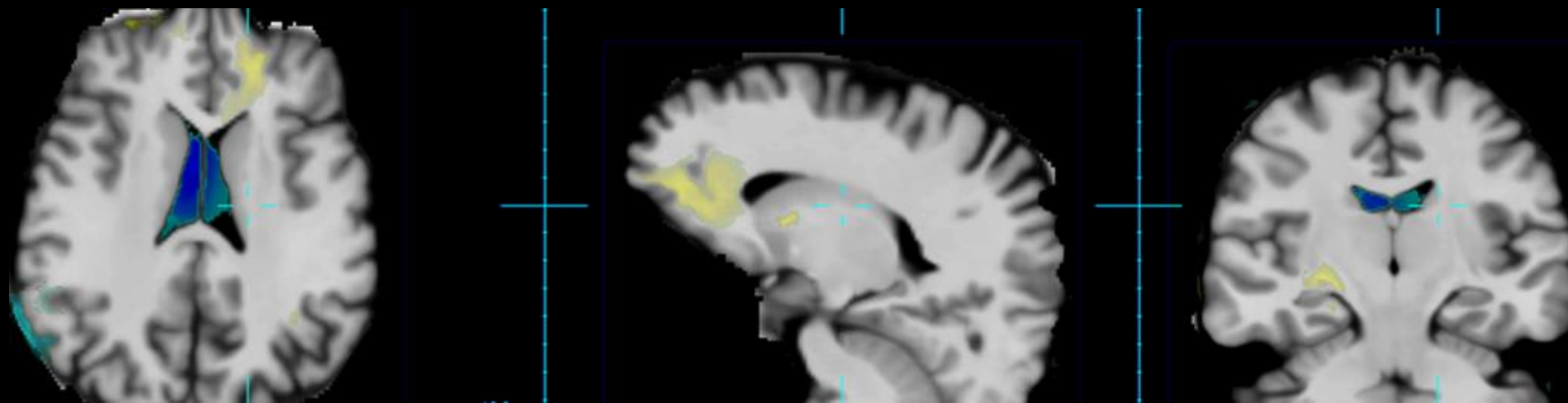

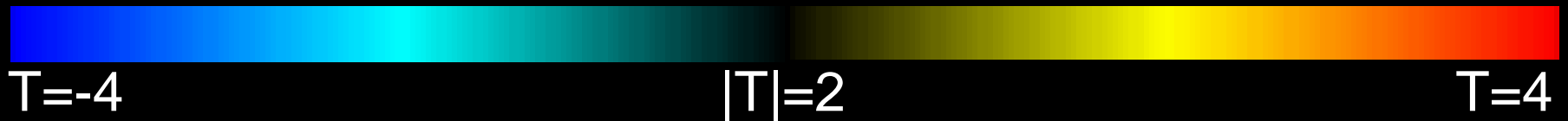

Yellow shows regions of slower brain aging in PTSD+ patients

Blue shows regions of faster brain aging in PTSD+ patients

Small regions of low significance showing opposite effects from expected!

What next?

- Must be greater variability in atrophy rates among PTSD+



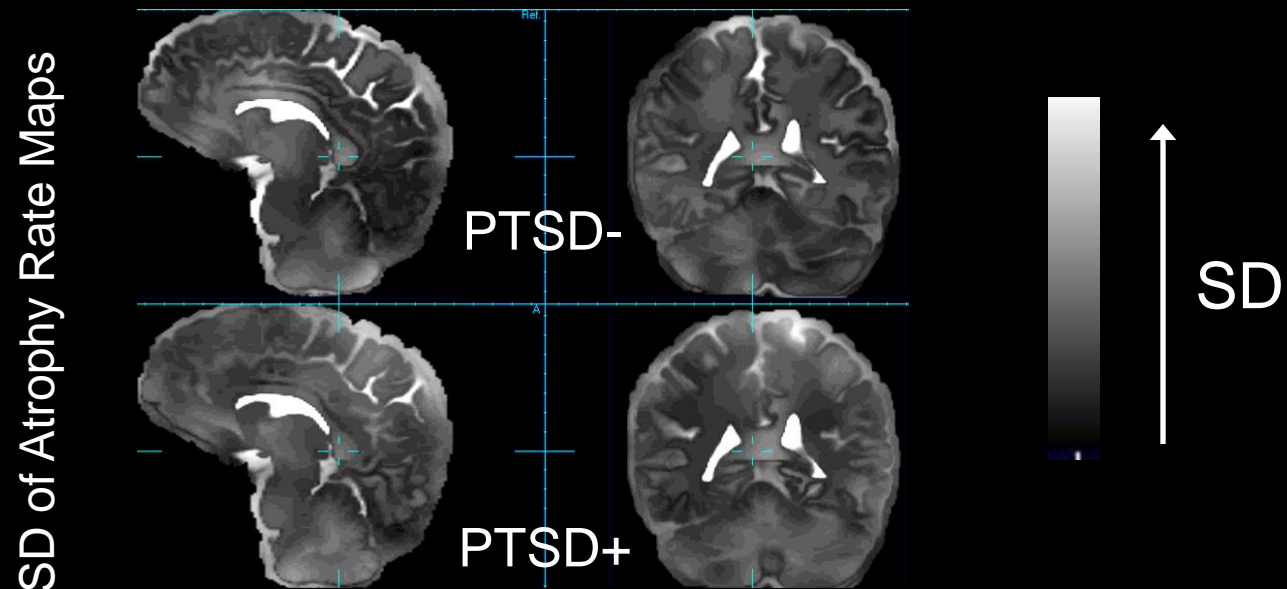

- Can we determine measures associated with atrophy rate, account for variability, see PTSD effect?

Atrophy Rate Predictors in PTSD+

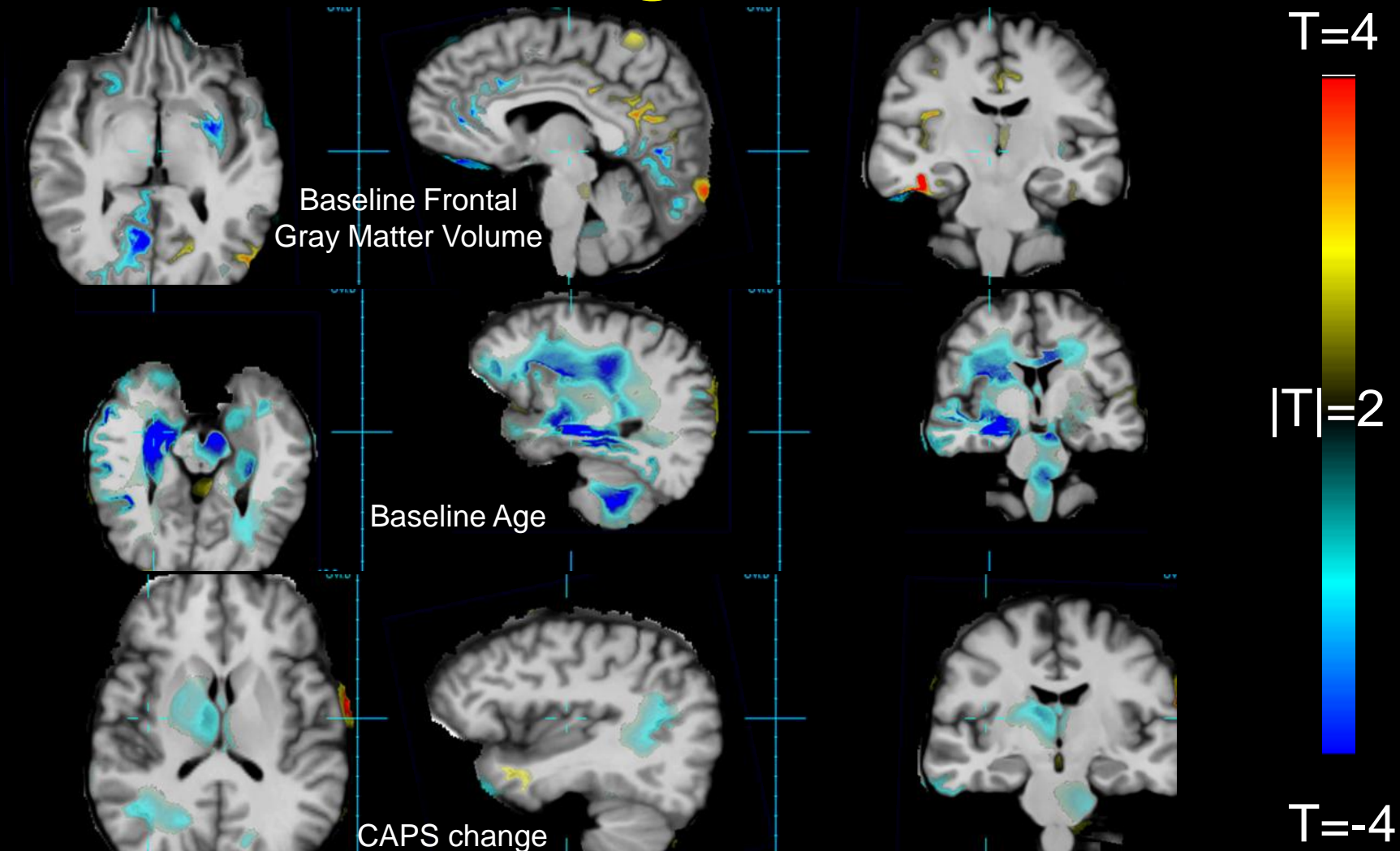

Blue: \uparrow volumes, \uparrow age, or $\uparrow\Delta$ CAPS associated with greater atrophy

Change in CAPS

- Although all patients still diagnosed as PTSD+ at followup
 - Large variation in course of disease
 - 47 point CAPS increase to 40 point CAPS decrease
 - 6 patients went from full to partial diagnosis
- Subgroup
 - 11 Improvers had 15-40 point CAPS decrease
 - 5 Stable subjects had 6-14 point CAPS decrease
 - 9 Decliners had 2-47 point CAPS increase
- Compare Improvers and Decliners to PTSD-covarying for baseline FGM and age

Average Atrophy Rate Maps



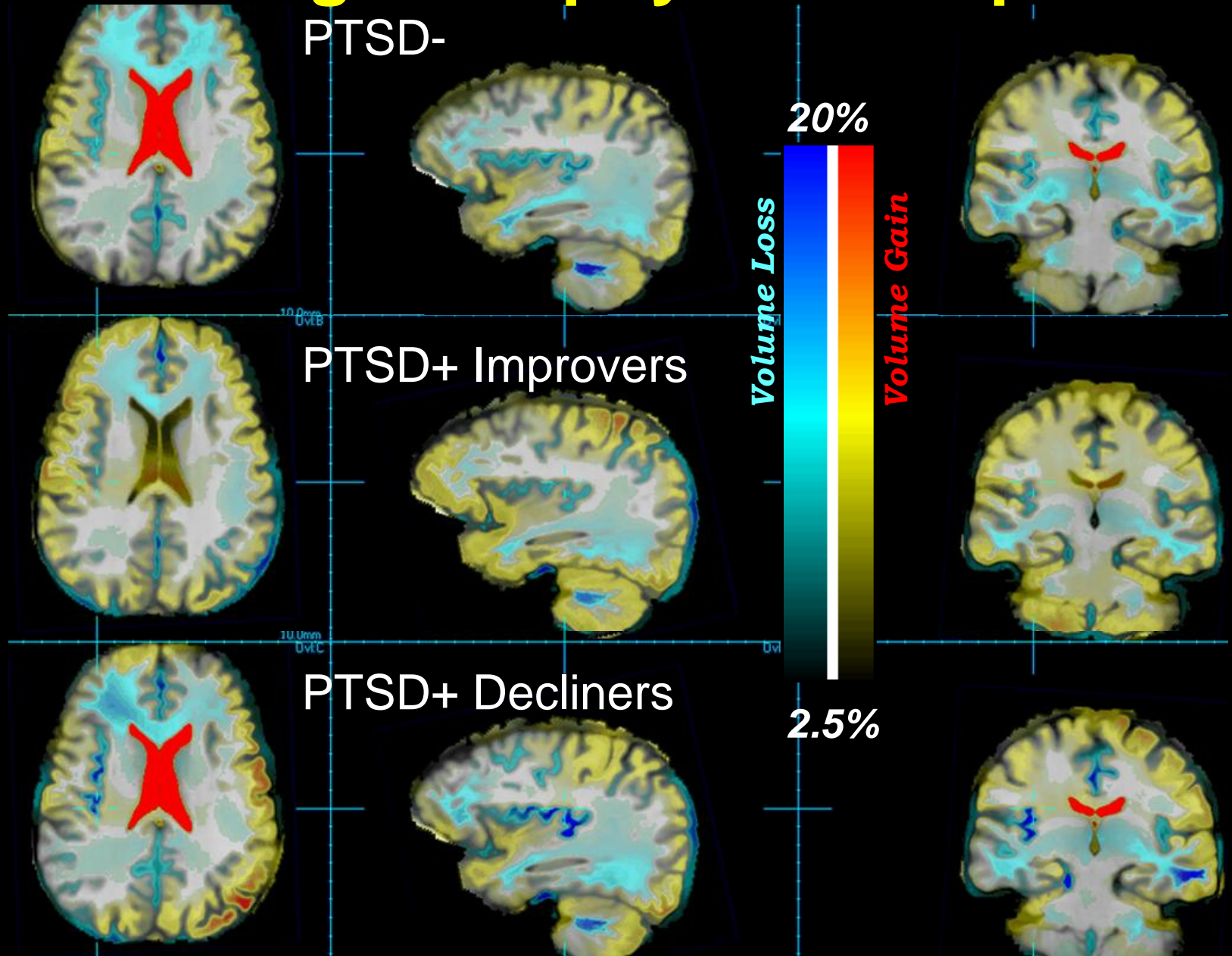

Longitudinal Change in PTSD



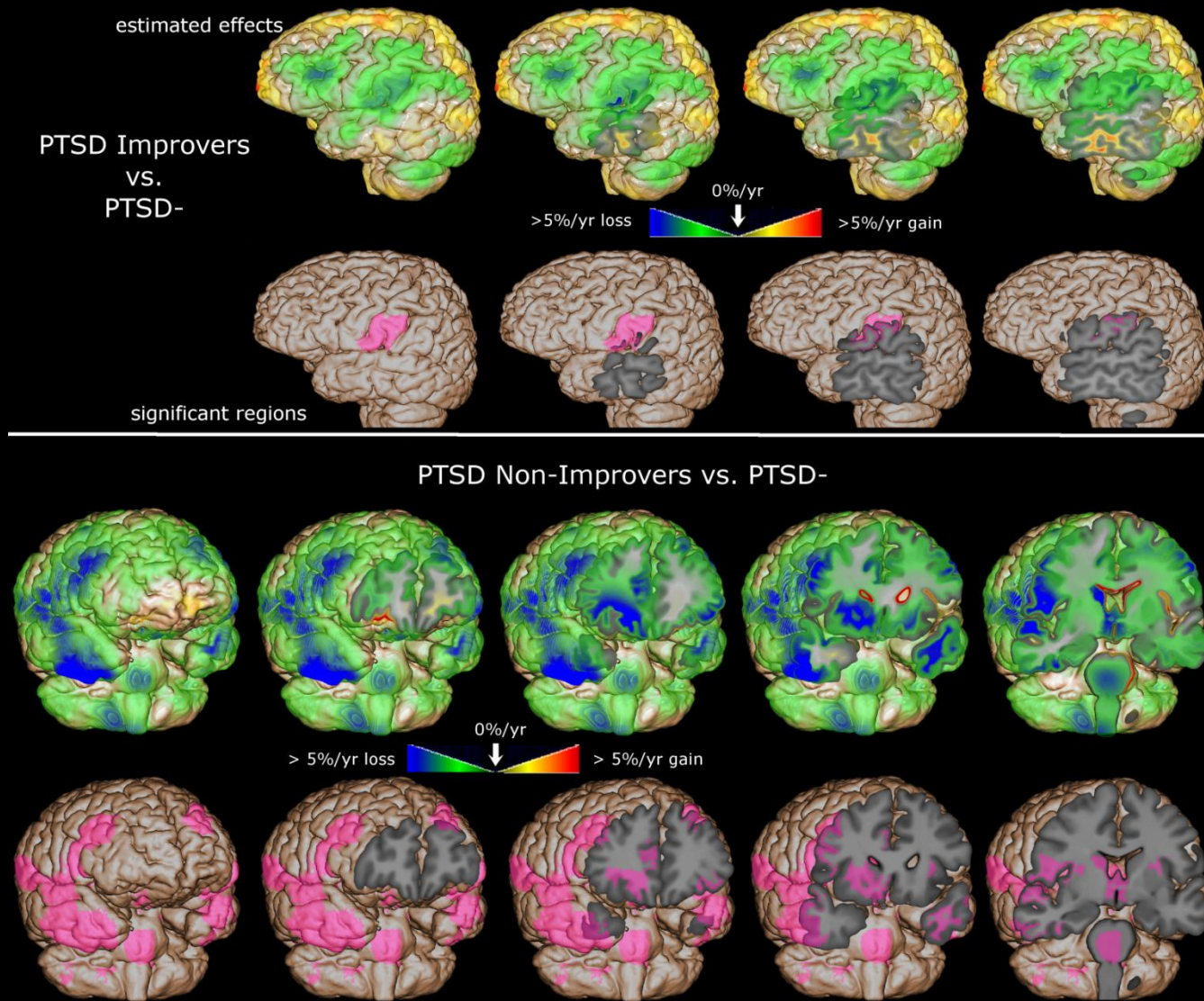

Bibliography: deformation morphometry

- Cardenas et al. 2009, J Neurovirol. Jun 4:1-10.
- Pieperhoff et al. 2008, J Neurosci 28(4):828-42.
- Kim et al. 2008, NeuroImage 39(3):1014-1026.
- Cardenas et al., Arch Neurol 64(6):873-877.
- Leow et al. 2009, NeuroImage 45(3):645-655.
- Aljabar et al. 2008, NeuroImage 39(1):348-358.

Structure/Function Relationships

Goals

- Identify patterns of brain atrophy associated with cognitive impairment and future cognitive decline in non-demented elders
- 71 elders studied at baseline and 1 yr
- Examine brain anatomy underlying verbal memory, semantic memory, and executive function

Cognition

- Verbal memory
 - Show list of words
- Semantic memory
 - Object naming
- Executive function
 - Decision making, planning

Cognitive Change

Table 1: Neuropsychological test scores at baseline and 1 year follow-up.

	Delayed Verbal Memory	Semantic Memory	Executive Function
Baseline			
Mean \pm SD	99.1 \pm 22.0	108.7 \pm 13.9	104.3 \pm 16.7
(min, max)	(62.1, 139.2)	(72.6, 142.8)	(67.8, 133.3)
1 year follow-up			
Mean \pm SD	93.6 \pm 20.9*	107.1 \pm 13.7	102.7 \pm 17.2**
(min, max)	(62.1, 139.2)	(64.8, 135.2)	(61.7, 131.6)

*follow-up < baseline, p=0.0007

**follow-up < baseline, p=0.03

Anatomy Predicting Cognitive Performance



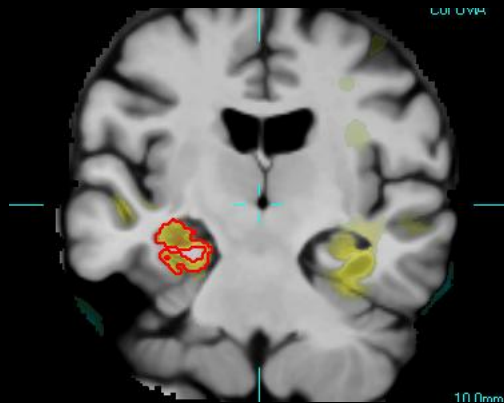

Baseline Memory



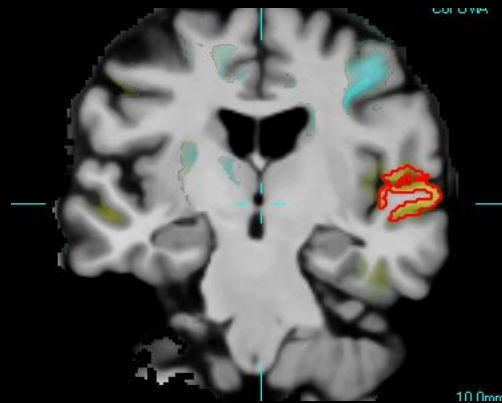

Baseline Object Naming



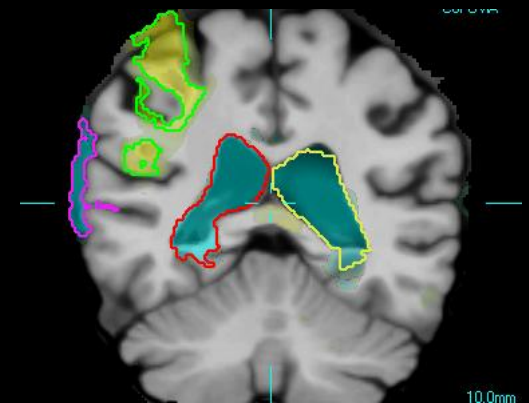

Baseline Executive Function



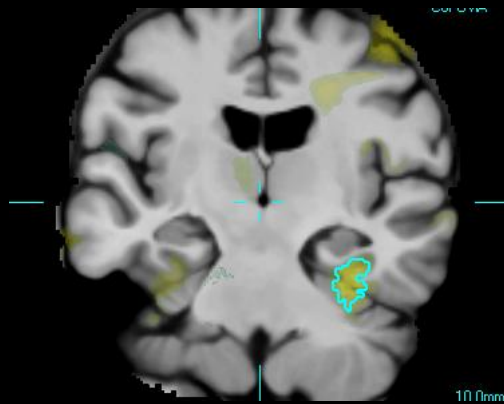

Memory Decline



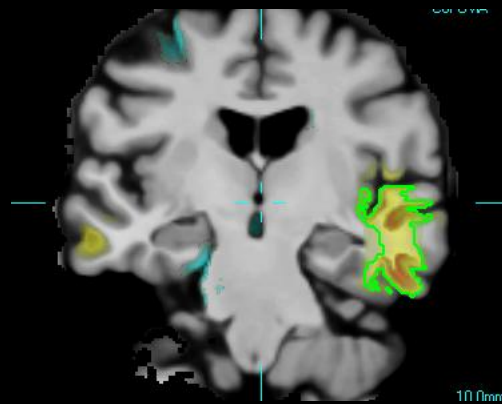

Object Naming Decline

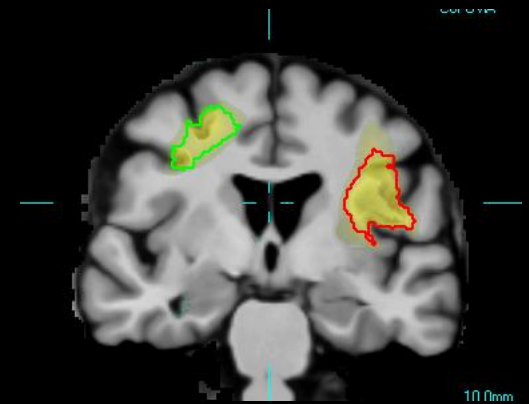

Executive Function Decline

Red/yellow voxels->smaller tissue volume predicts worse cognition or cognitive decline
Blue voxels->greater CSF volume predict worse cognition or cognitive decline

Limitation of Jacobian Determinant

- Information about shape change largely lost
- Orientation specific characteristics lost
- 2D Example:

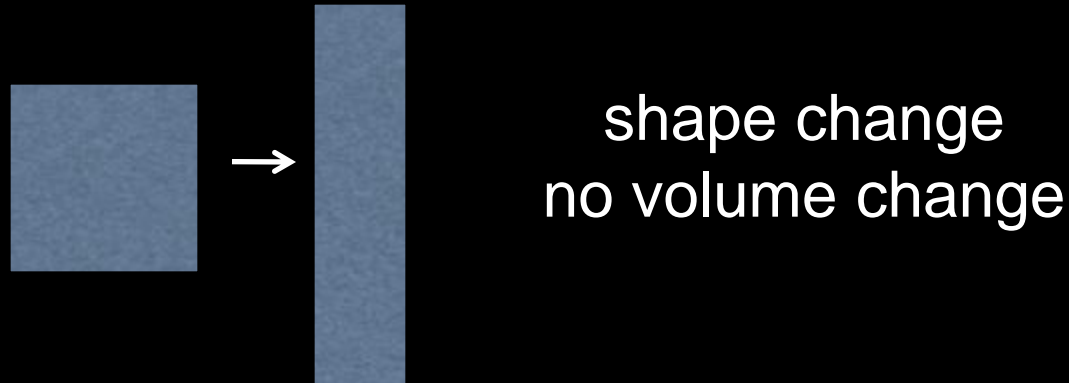

- Possible solution: examine deformation tensors, full Jacobian matrix, displacement fields

Multivariate voxel-wise



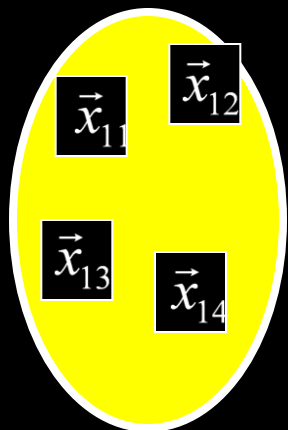

Map 1;
diagnosis 0
age 65
score 16



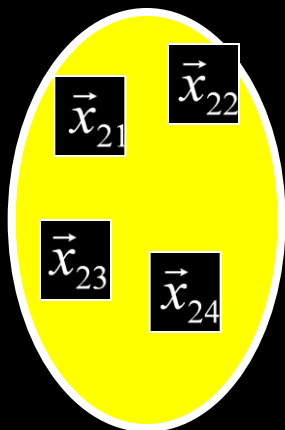

Map 2;
diagnosis 1
age 68
score 8



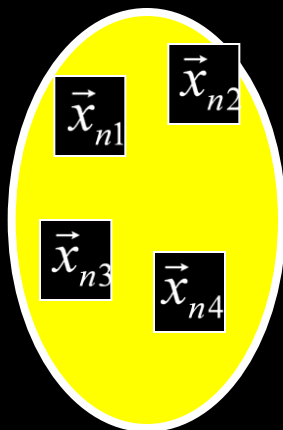

Map n;
diagnosis 1
age 73
score 4

$$\begin{bmatrix} \vec{x}_{11}^T \\ \vec{x}_{21}^T \\ \vdots \\ \vec{x}_{n1}^T \end{bmatrix} = \begin{bmatrix} 0 & 65 & 16 & 1 \\ 1 & 68 & 8 & 1 \\ & & \ddots & \\ 1 & 73 & 4 & 1 \end{bmatrix} \begin{bmatrix} \vec{\beta}_{y,diag1}^T \\ \vec{\beta}_{y,age1}^T \\ \vec{\beta}_{y,score1}^T \\ \vec{\beta}_{y,int1}^T \end{bmatrix}$$

$$\begin{bmatrix} \vec{x}_{12}^T \\ \vec{x}_{22}^T \\ \vdots \\ \vec{x}_{n2}^T \end{bmatrix} = \begin{bmatrix} 0 & 65 & 16 & 1 \\ 1 & 68 & 8 & 1 \\ & & \ddots & \\ 1 & 73 & 4 & 1 \end{bmatrix} \begin{bmatrix} \vec{\beta}_{y,diag2}^T \\ \vec{\beta}_{y,age2}^T \\ \vec{\beta}_{y,score2}^T \\ \vec{\beta}_{y,int2}^T \end{bmatrix}$$



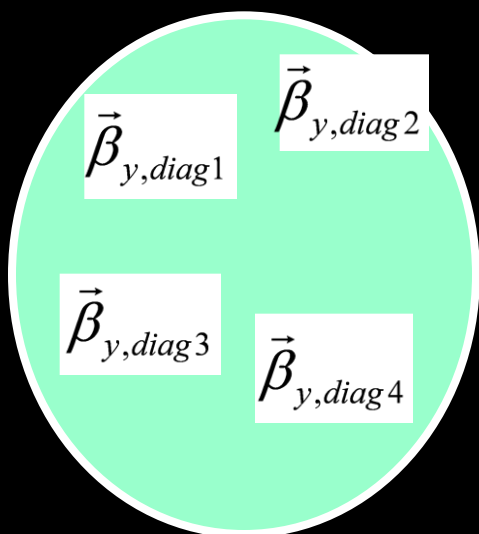

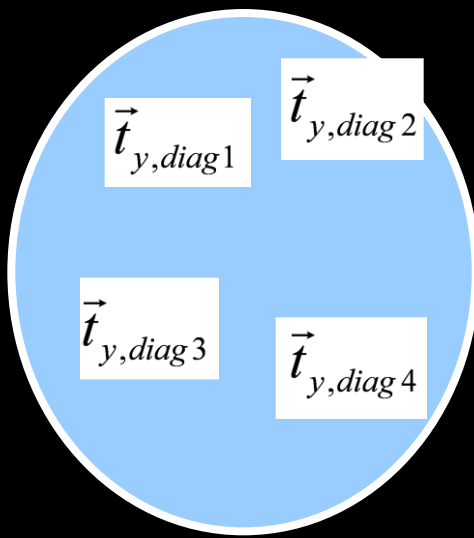

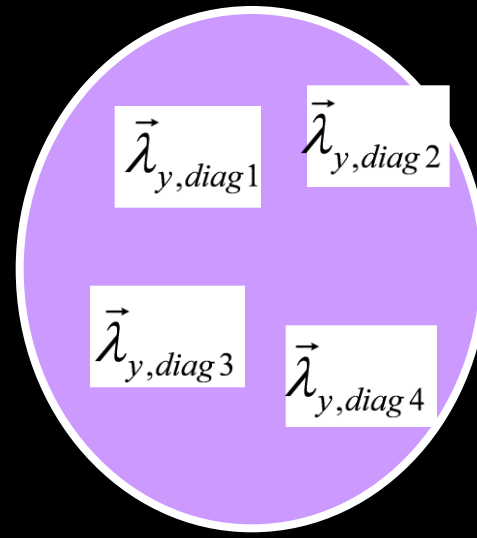

Deformation tensors in HIV

Lepore et al., 2008 IEEE TMI, 27(1):129-141

$$\log(S) = \log((J^T J)^{1/2})$$

S is positive definite symmetric; statistics on 6-vector

2D Corpus Callosum
Example: green shows
 $p < 0.05$



3D: p-value maps
Multivariate shows
comparable patterns
of atrophy with greater
sensitivity



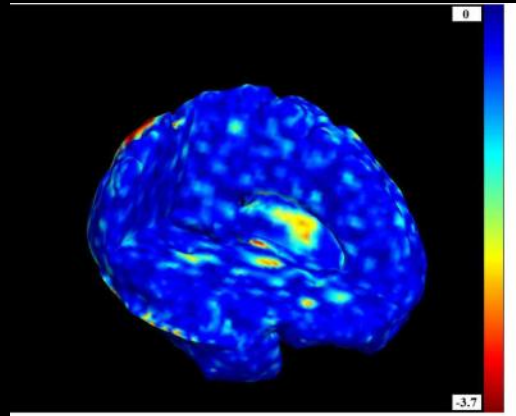

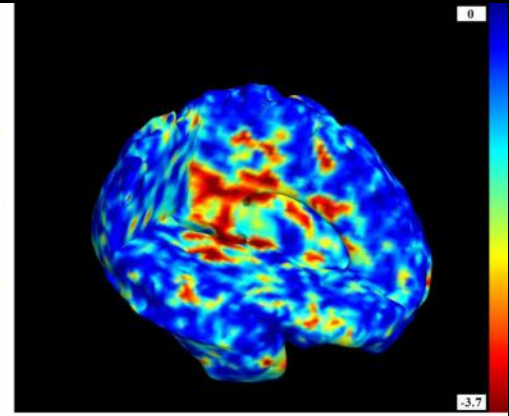

Note there is not complete overlap between methods; univariate and multivariate single modality analyses can be complementary!

Deformation tensors in alcohol recovery

Studholme and Cardenas., 2007 MICCAI LNCS, 4792:311-318

Statistics on 9-vector; all elements from Jacobian matrix encoding longitudinal change in reference coordinates

F-map full Jacobian

F-map $|J|$



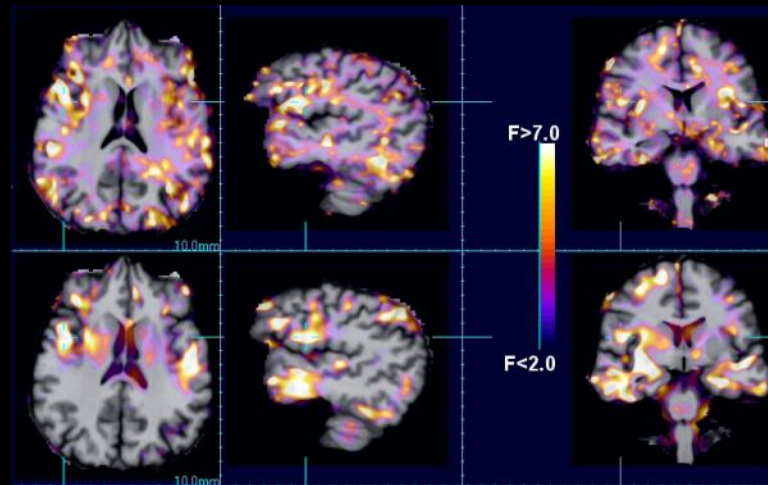

Effect maps: directional patterns of volume change revealed in deep WM and subcortical nuclei



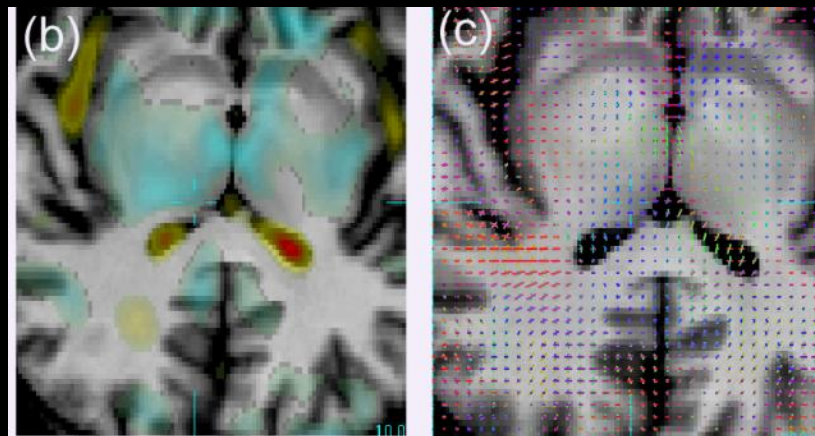

Bibliography: Multivariate Voxel-wise

- Gaser et al. 1999, NeuroImage 10:107-113.
- Gaser et al. 2001, NeuroImage 13:1140-1145.
- Thompson and Toga 1997, Medical Image Analysis 1:271-294.
- Worsley et al. 1998, Human Brain Mapping 6:364-367.

Multivariate Multimodality

Multivariate voxel-wise

- Many clinical imaging studies acquire more than one imaging modality
 - T1 structural
 - Spectroscopy
 - Diffusion tensor imaging (DTI)
 - Perfusion imaging
 - fMRI
- Push to integrate all imaging information
- In multivariate voxelwise analyses
 - Dependent variables are deformation maps and other imaging map (e.g., FA)
 - Sensitivity to effects may increase if dependent variables are related (e.g., GM perfusion and GM atrophy)

Multivariate Multimodality



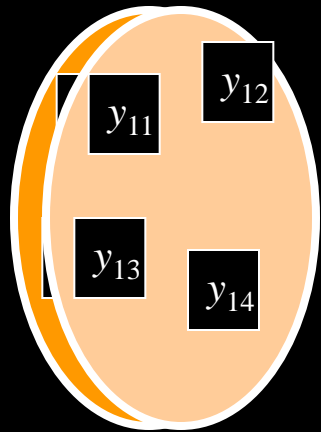

Map 1;
diagnosis 0
age 65
score 16



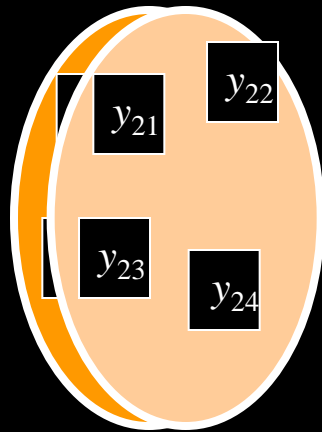

Map 2;
diagnosis 1
age 68
score 8



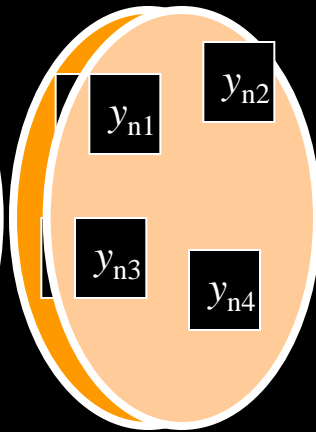

Map n;
diagnosis 1
age 73
score 4

$$\begin{bmatrix} y_{11} & z_{11} \\ y_{21} & z_{21} \\ \vdots & \vdots \\ y_{n1} & z_{n1} \end{bmatrix} = \begin{bmatrix} 0 & 65 & 16 & 1 \\ 1 & 68 & 8 & 1 \\ & & \ddots & \\ 1 & 73 & 4 & 1 \end{bmatrix} \begin{bmatrix} \beta_{y,diag1} & \beta_{z,diag1} \\ \beta_{y,age1} & \beta_{z,age1} \\ \beta_{y,score1} & \beta_{z,score1} \\ \beta_{y,int1} & \beta_{z,int1} \end{bmatrix}$$

$$\begin{bmatrix} y_{12} & z_{12} \\ y_{22} & z_{22} \\ \vdots & \vdots \\ y_{n2} & z_{n2} \end{bmatrix} = \begin{bmatrix} 0 & 65 & 16 & 1 \\ 1 & 68 & 8 & 1 \\ & & \ddots & \\ 1 & 73 & 4 & 1 \end{bmatrix} \begin{bmatrix} \beta_{y,diag2} & \beta_{z,diag2} \\ \beta_{y,age2} & \beta_{z,age2} \\ \beta_{y,score2} & \beta_{z,score2} \\ \beta_{y,int2} & \beta_{z,int2} \end{bmatrix}$$



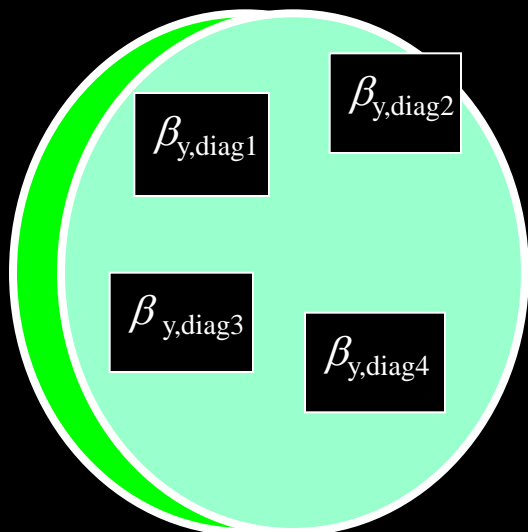

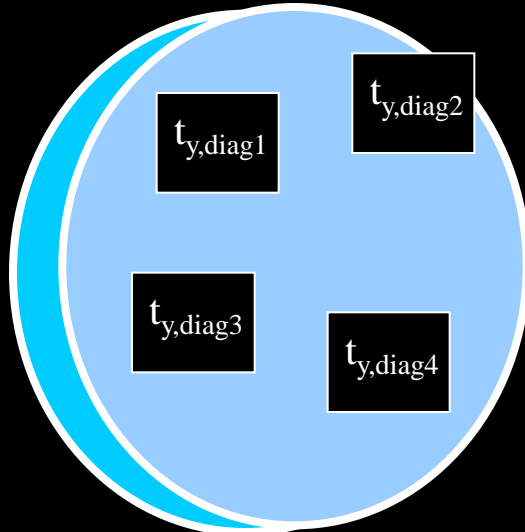

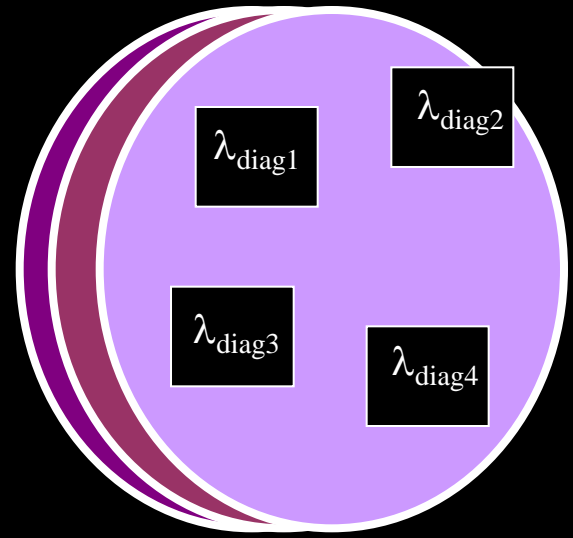

Motivation for Co-Analysis

- Our current implementation of nonlinear registration of structural images uses only T1; no “information” for alignment of within white matter
- DTI provides good imaging of white matter
- Deformation morphometry co-analysis with DTI may reveal more disease-related brain abnormalities than either modality alone
- Is “whole” greater than “sum of parts?”

Voxel-wise Statistical Models

- Univariate single modality
 - $FA = \text{group} + \text{age}$
 - $|J| = \text{group} + \text{age}$
- Univariate multimodality
 - $|J| = \text{group} + \text{age} + FA$
- Multivariate multimodality
 - $|J| \quad FA = \text{group} + \text{age}$

Mild Cognitive Impairment vs. Healthy Elderly



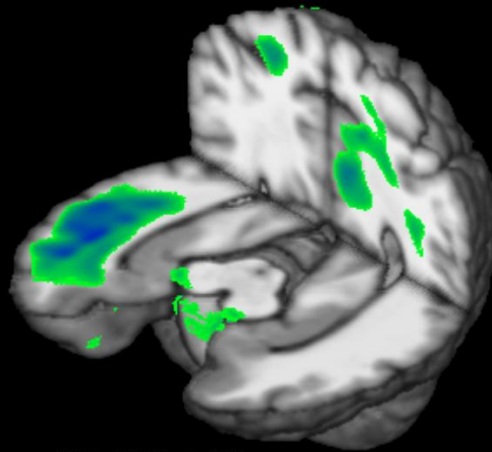

JAC: MCI < CN
univariate cluster $p < 0.025$



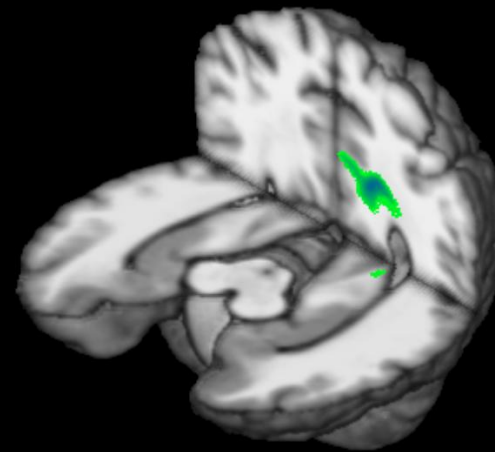

FA: MCI < CN
univariate cluster $p < 0.025$

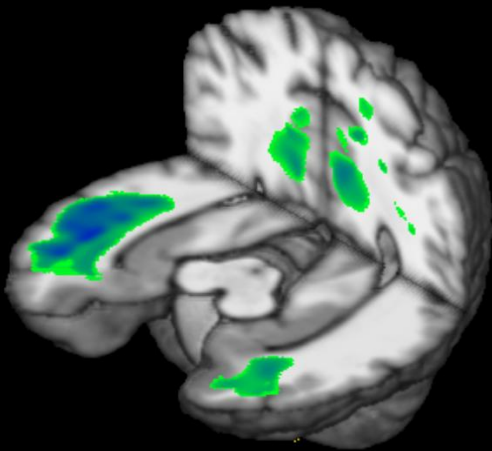

JAC: MCI < CN
multivariate cluster $p < 0.05$



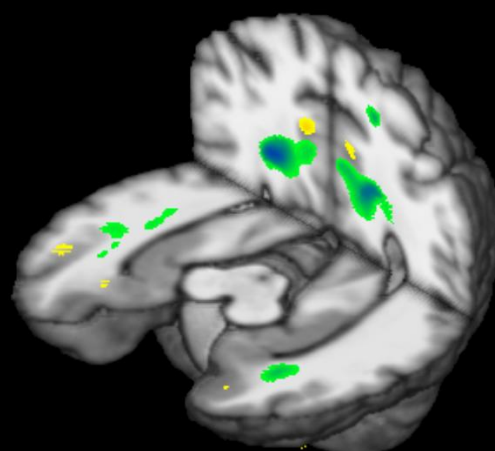

FA: MCI < CN
multivariate cluster $p < 0.05$

Overlap of Univariate and Multivariate Results



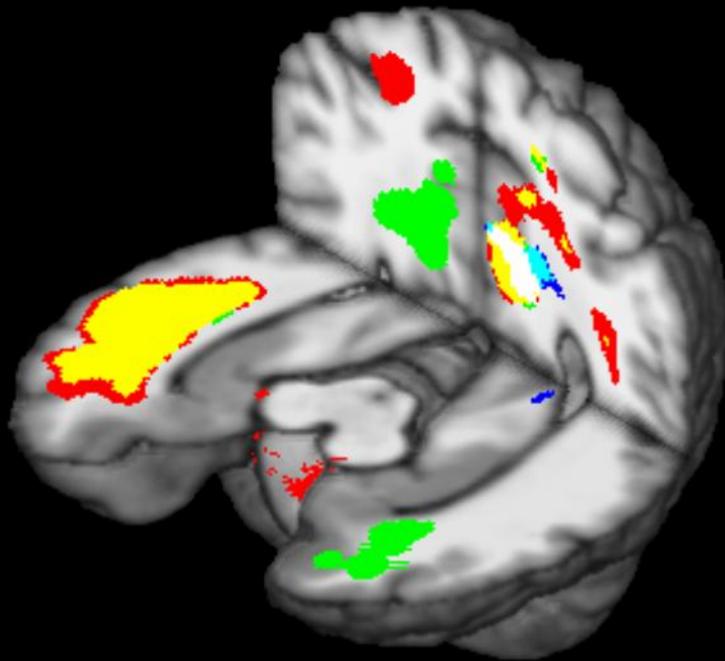

Significant clusters are colored:
Red: JAC
Blue: FA
Green: Multivariate
Yellow: JAC and Multivariate
Cyan: FA and Multivariate
White: All analyses

Regions in green highlight better sensitivity of multivariate

Bibliography: Multivariate multimodality

- Friese et al. 2010, J Alzheimers Dis 20(2):477-490.
- Avants et al. 2008, Acad Radiol 15(11): 1360-1375.

Summary

- Computational anatomy is powerful for measuring
 - differences between subjects
 - Group differences in within subject longitudinal change
- Can relate anatomy to clinical and functional variables
- Can facilitate analysis with or in other imaging modalities

Acknowledgments

- Colin Studholme, Ph.D.
- Linda Chao, Ph.D.
- Dieter Meyerhoff, Dr. rer. Nat.
- Norbert Schuff, Ph.D.
- Michael Weiner, M.D.
- Adam Boxer, M.D.
- Bruce Miller, M.D.
- Dan Mungas, Ph.D.
- Johannes Rothlind, Ph.D.
- Charles Marmar, M.D.
- Thomas Neylan, M.D.
- Stefan Gazdzinski, Ph.D.
- Tim Durazzo, Ph.D.
- Diana Truran