# High-Resolution Diffusion Tensor Imaging and Clinical Applications

**Michael A. Yassa, Ph.D.**

Department of Psychological and Brain Sciences  
Johns Hopkins University



# Overview

---

- Anatomy of the hippocampus and the perforant path
- Role of the perforant path in encoding new memories
- High-resolution DTI methods and quantifying perforant path diffusion signal
- Perforant path DTI and hippocampal function
- Quantifying dendritic integrity using high-res DTI. Is it possible?
- Future directions

# The hippocampus and perforant path

The rat hippocampus

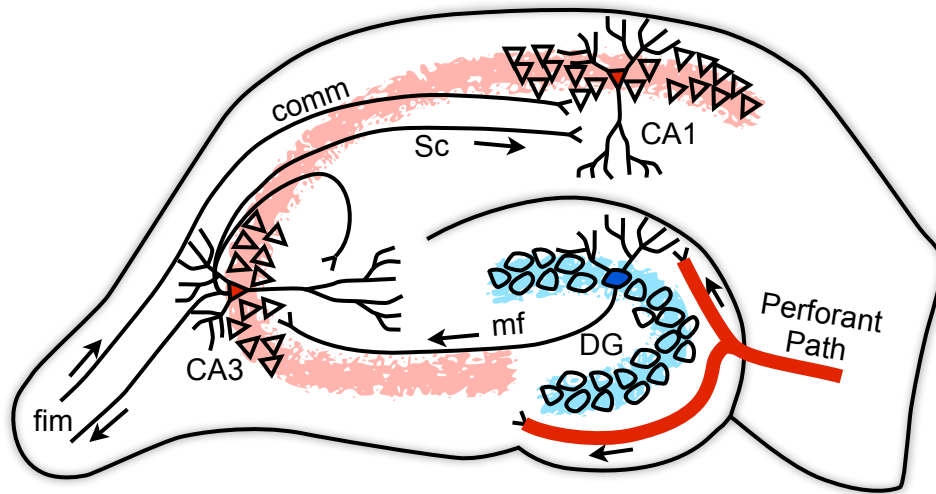

The primate hippocampus

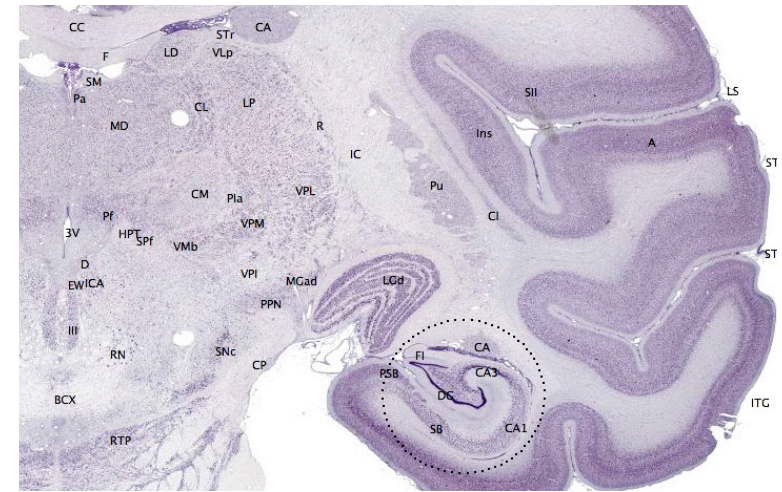

## The perforant path

- Brings input from EC Layer II to the DG and CA3.
- Necessary for normal memory function.



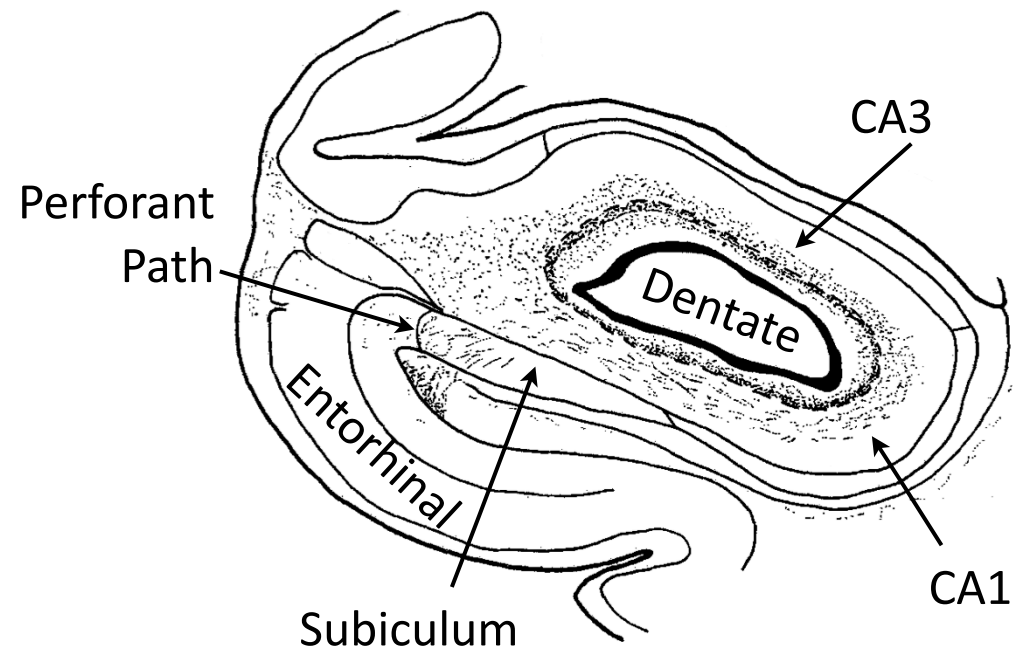

# PP is necessary for normal memory

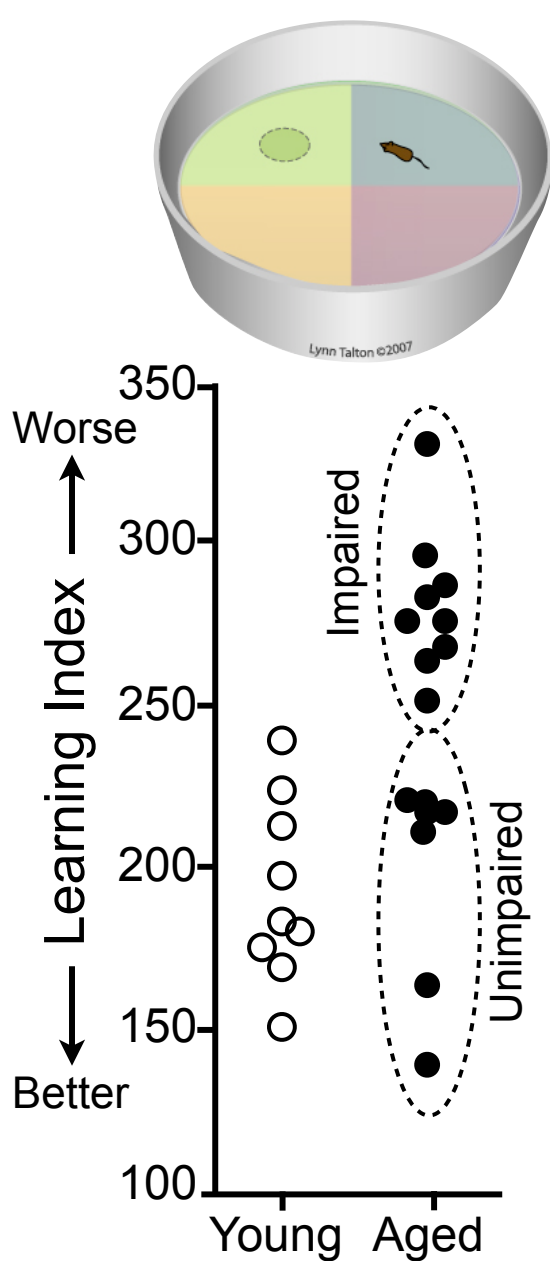

## SYN-IR in PP terminal zones



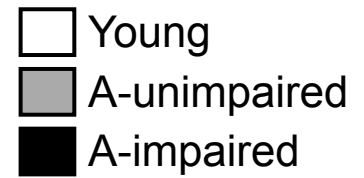

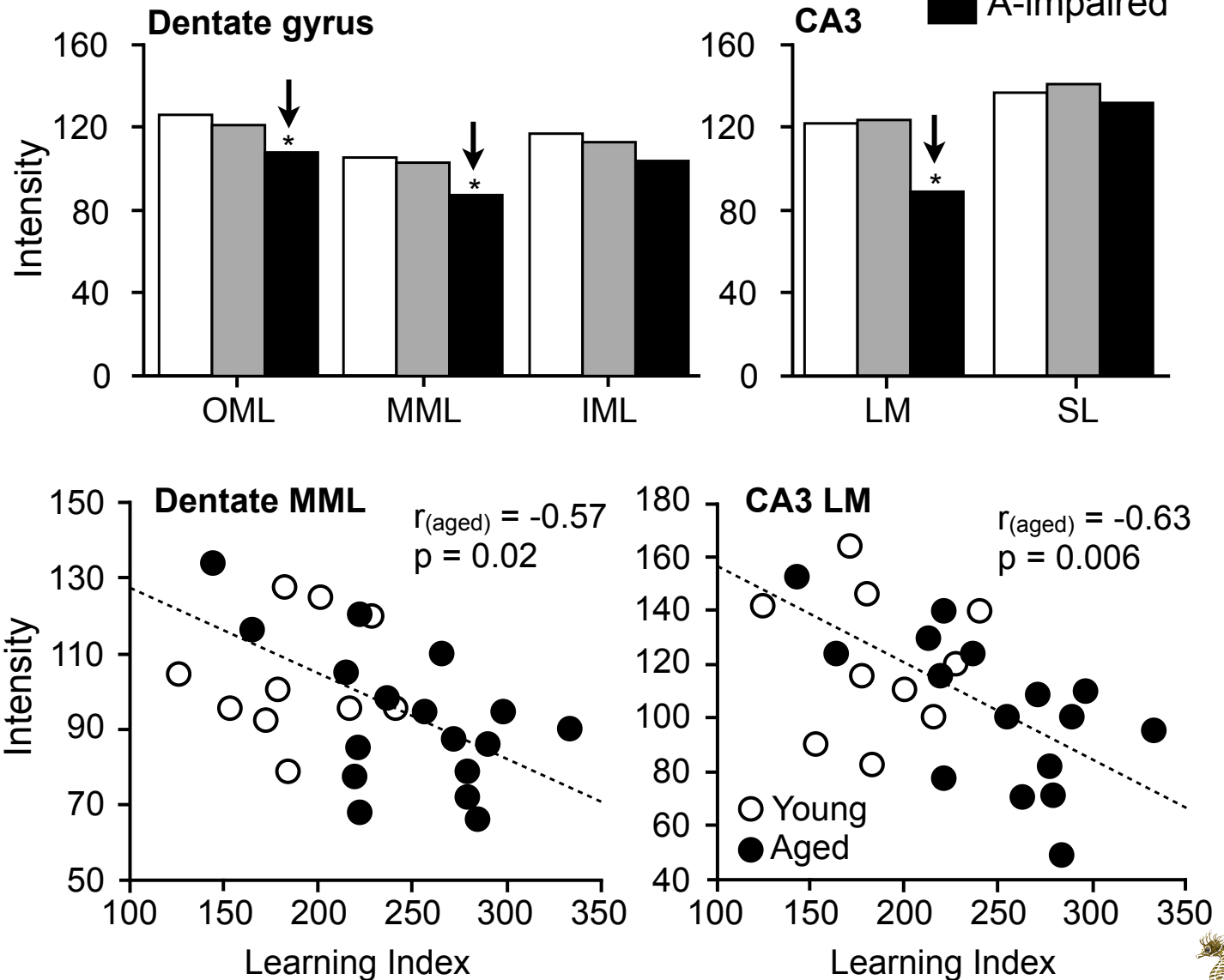

# The perforant pathway in AD

- PP destroyed in Alzheimer's
- Massive cell loss in Layer II EC
- Tangle pathology



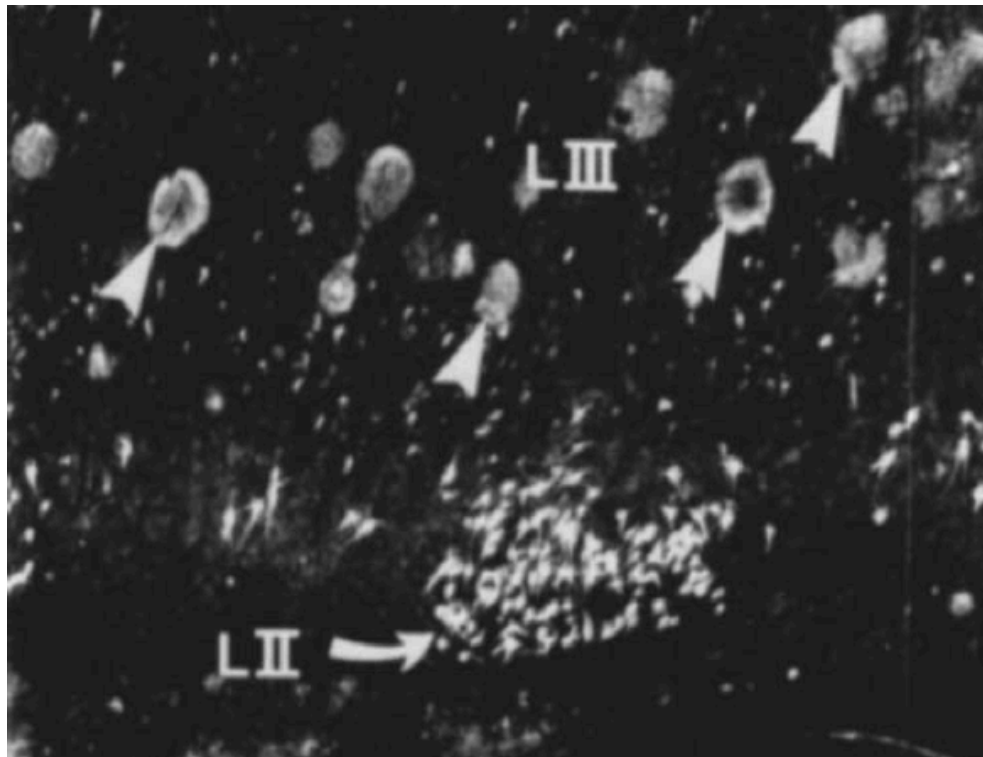

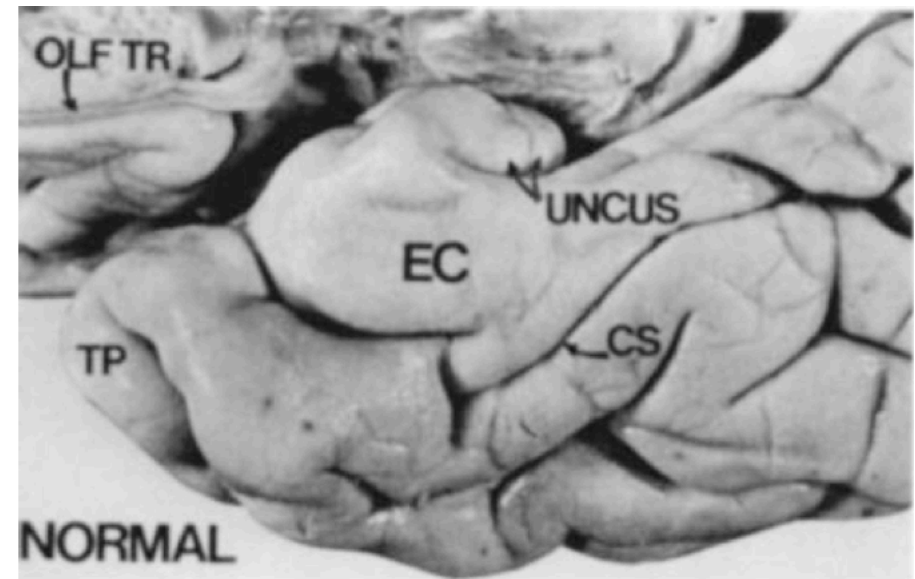

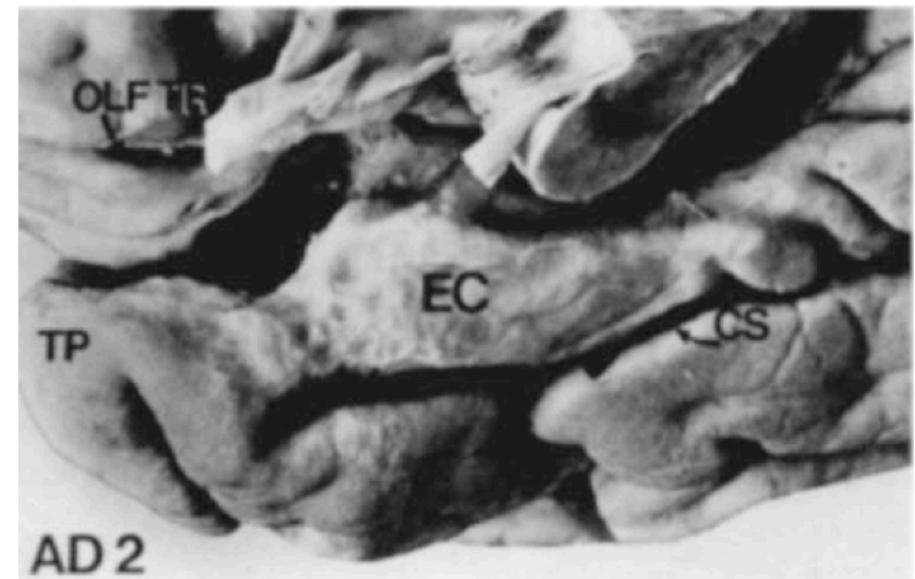

# Motivation for PP imaging

- Suspect that it **changes slowly with aging** and that this change may predict **memory deficits** (shown in rats, but not in humans).
- We know it **changes dramatically in the course of Alzheimer's** but picking up earliest/subtle change may help us identify disease early → **potential biomarker**.

- **The Problem:**



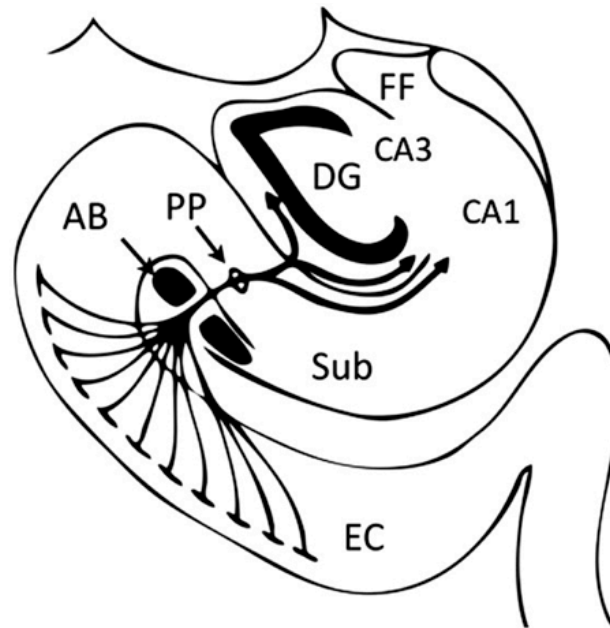

- ▶ Only a few mm thick
- ▶ Zone is rich with other fibers in the angular bundle
- ▶ Problem for previous investigations



# High-Resolution DTI Protocol

- 3T Philips with SENSE (r=2.5)
- 15 coronal slices
- Resolution: 0.66 x 0.66 x 3 mm
- 32 directions
- Flip angle = 90 deg
- TR/TE = 2,717 ms / 67 ms
- $b = 1,200 \text{ s/mm}^2$
- Partial K = 60%
- 12 runs (4.5 mins each)
- Co-planar high-res T2 FSE

Hippocampal slab



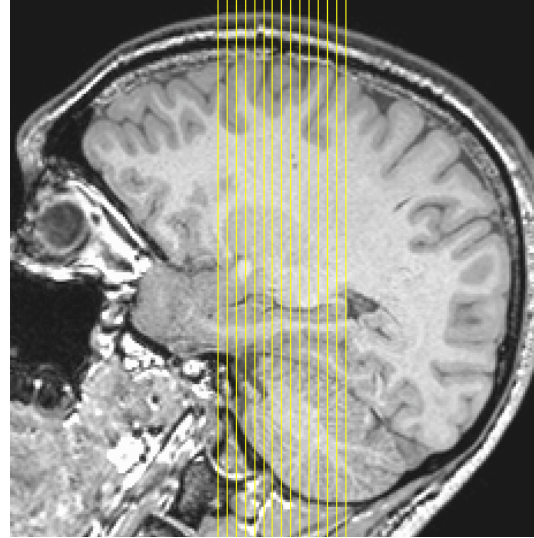

T2 FSE



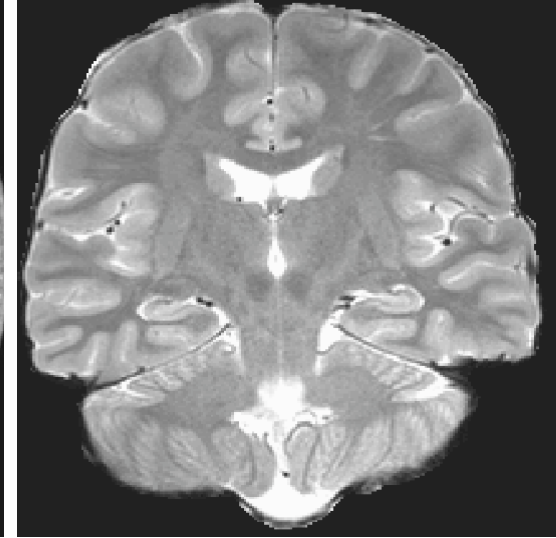

Mean B0



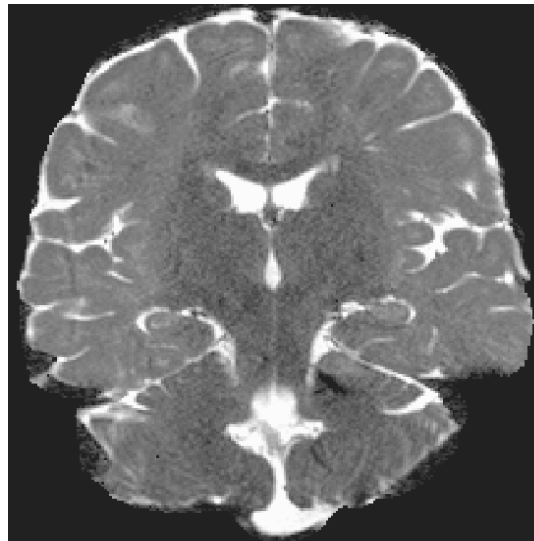

Mean FA map



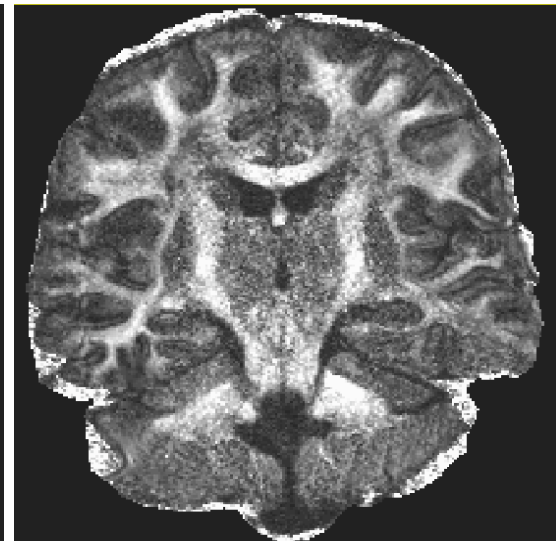

# Processing and Analysis

- **FMRIB's Diffusion Toolbox (FSL FDT)**
  - Motion and eddy current correction
  - Tensor solving
  - Extract principal eigenvectors/eigenvalues and scalar maps
  - Bedpostx and Probtrackx for tractography
- **PPTool** (In-house software programmed in MATLAB)
  - Define canonical PP location based on anatomy
  - Quantify how well the principal EV correlates with this

$$PPproj = \frac{\left| \vec{p} \cdot \left( \vec{V}_1 \times FA^2 \times L_1 \right) \right|}{\sqrt{\left( \vec{p} \cdot \vec{p} \right)}}$$

$\vec{p}$  = Perforant Path Direction

$\vec{V}_1$  = Principal Eigenvector

$L_1$  = Principal Eigenvalue

$FA$  = Fractional Anisotropy

# Visualizing the perforant path in vivo

High-res DTI Tensor visualization overlaid on FA map



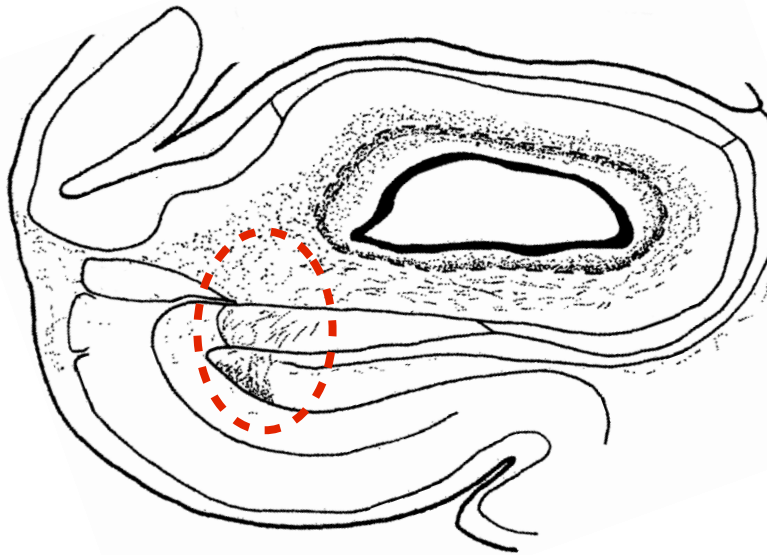

Witter and Amaral, *J. Comp. Neurol.*, 1991



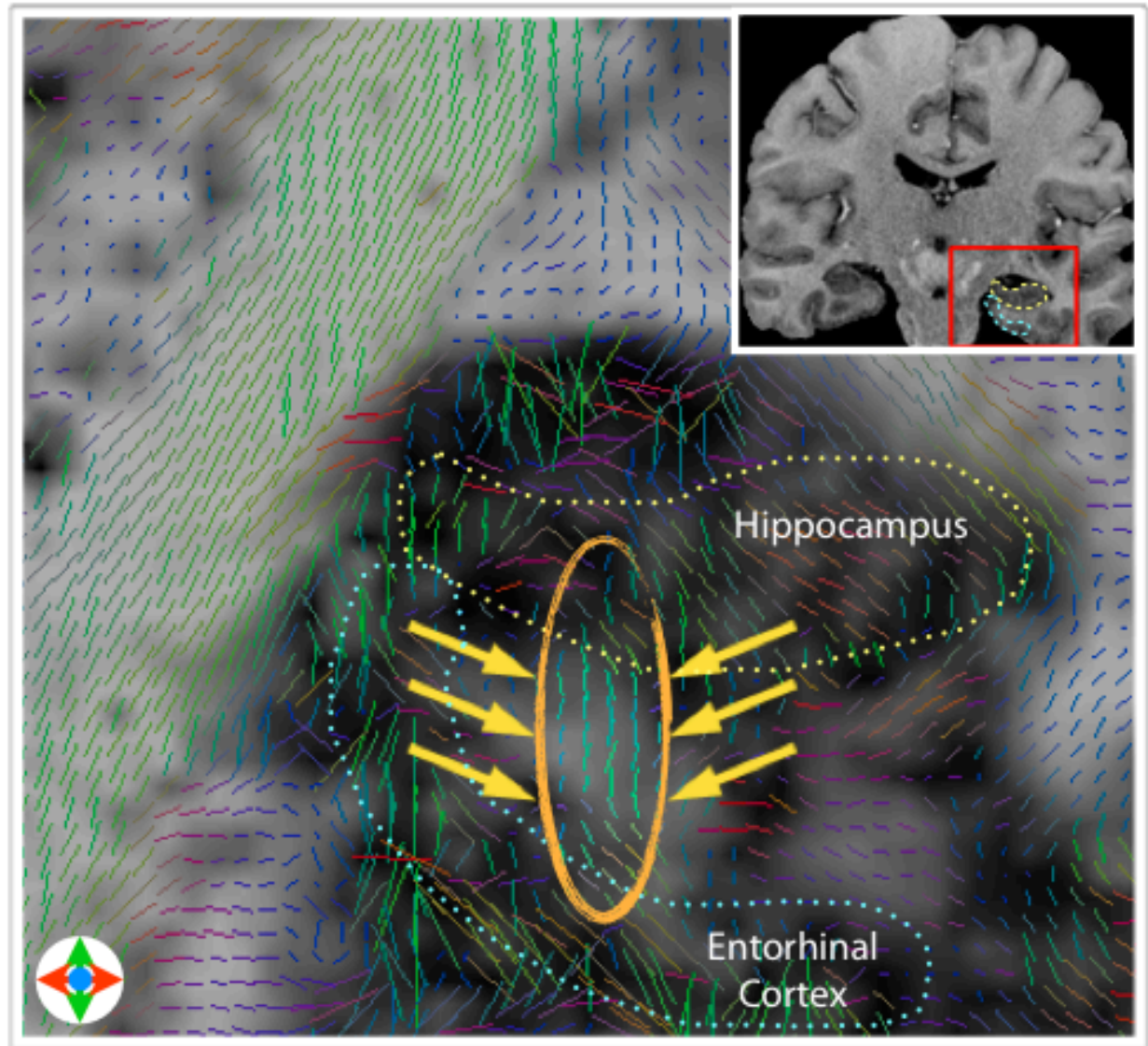

# Tractography of the perforant path

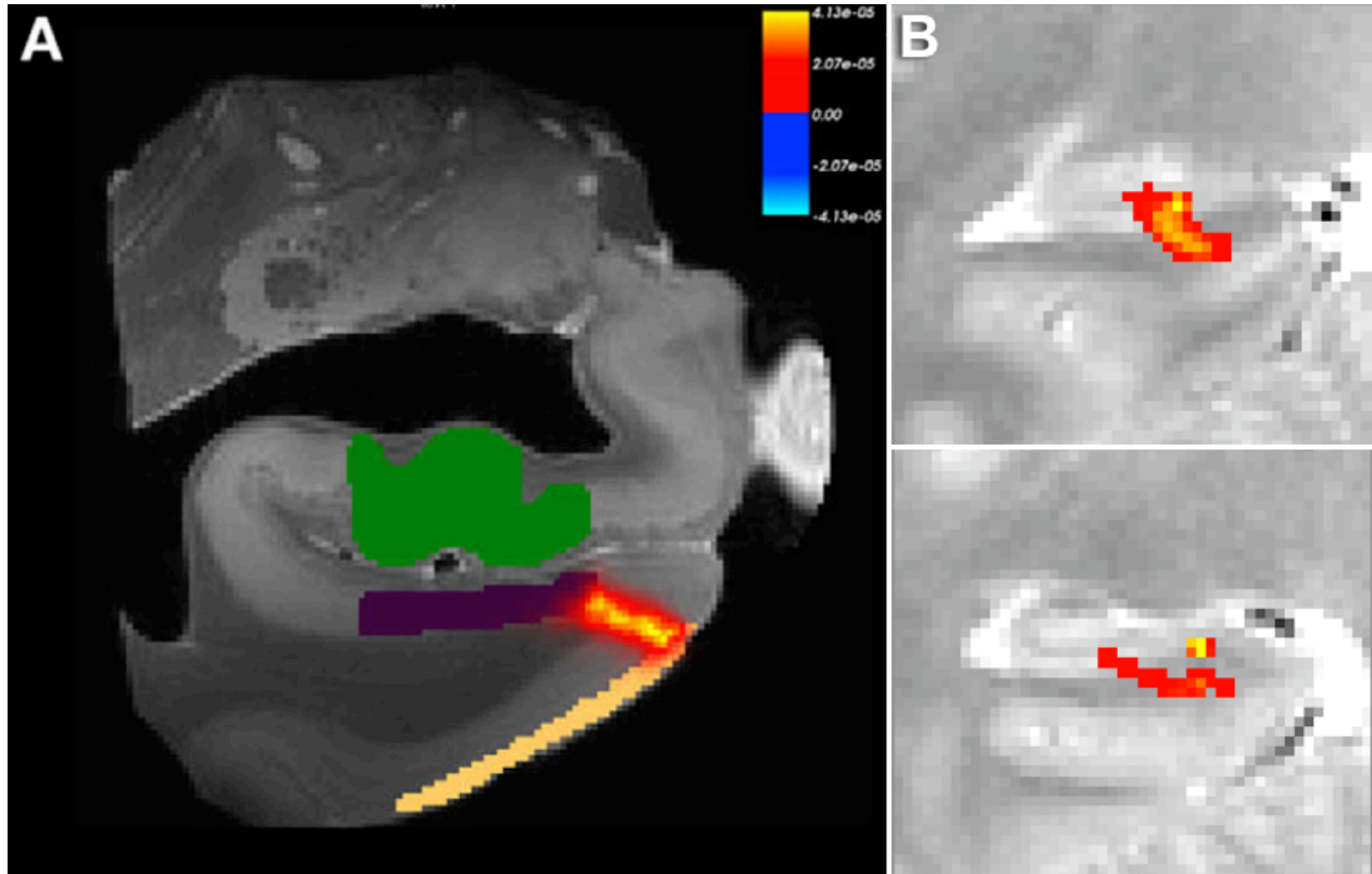

Probabilistic tractography of the perforant path in *ex vivo* human tissue - 4.7 Tesla, 40 hours, 0.2 mm isotropic scan (Augustinack et al., 2010)

Replication *in vivo* using high-res DTI - 3 Tesla, 54 minutes,  $0.6 \times 0.6 \times 3$  mm scan



# Quantifying the perforant path



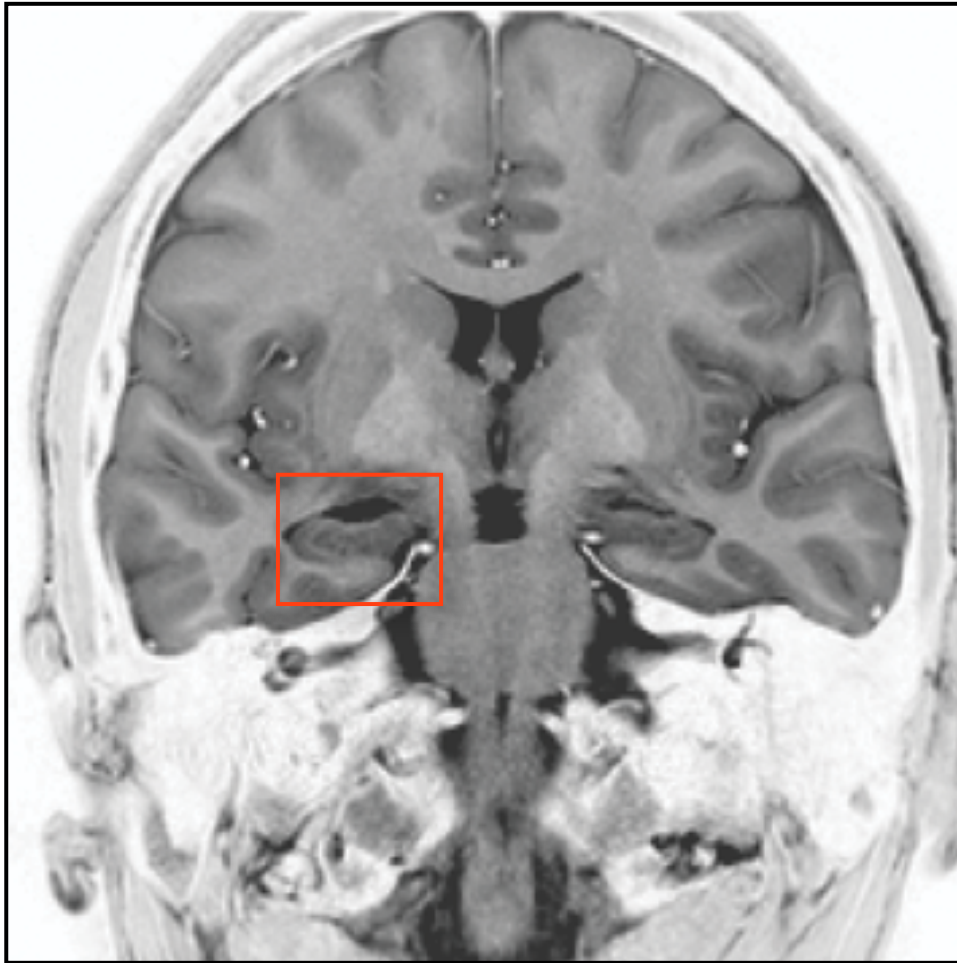

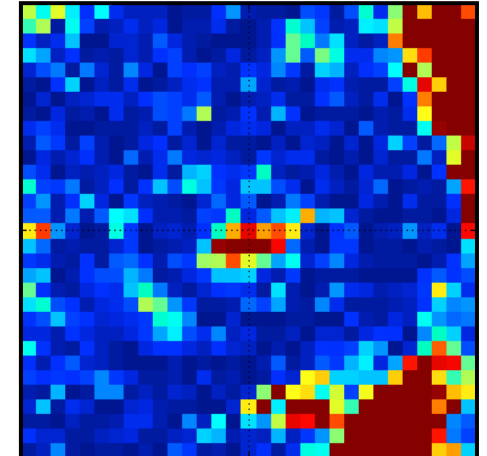

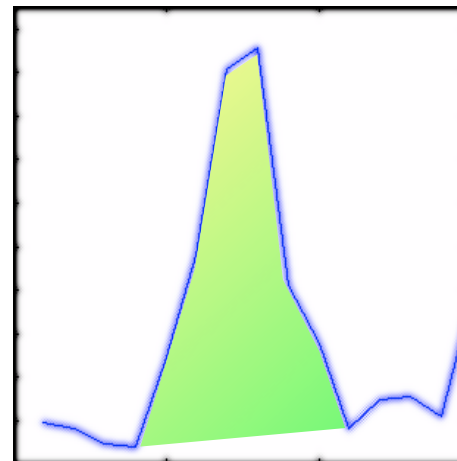

$$PP_{proj} = \frac{\left| \vec{p} \cdot \left( \vec{V}_1 \times FA^2 \times L_1 \right) \right|}{\sqrt{\left( \vec{p} \cdot \vec{p} \right)}}$$

*Operationalize PP signal as  
area under the curve*

# Degraded perforant path with aging

## Perforant path

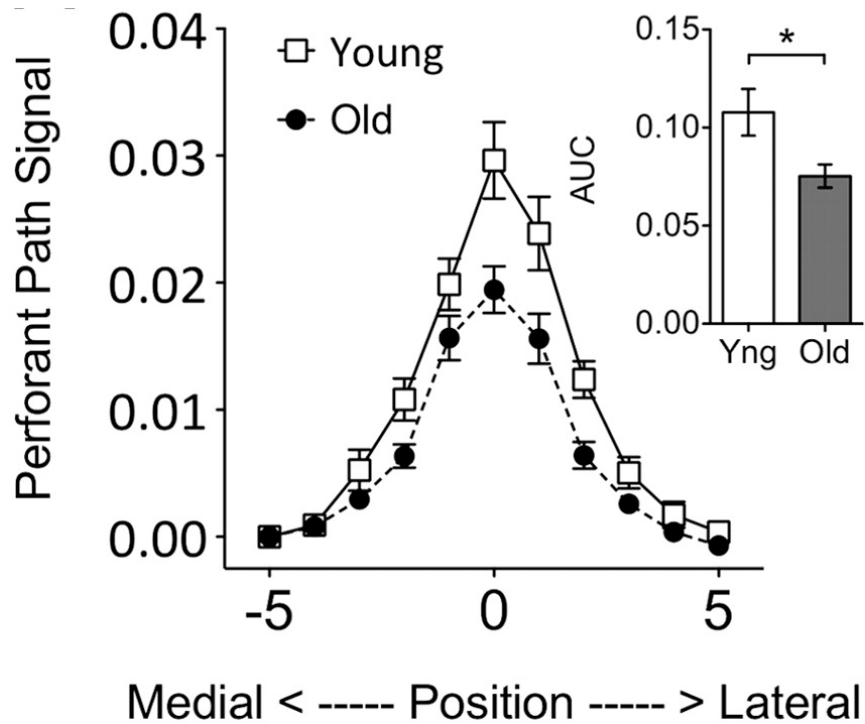

## Control: Alveus

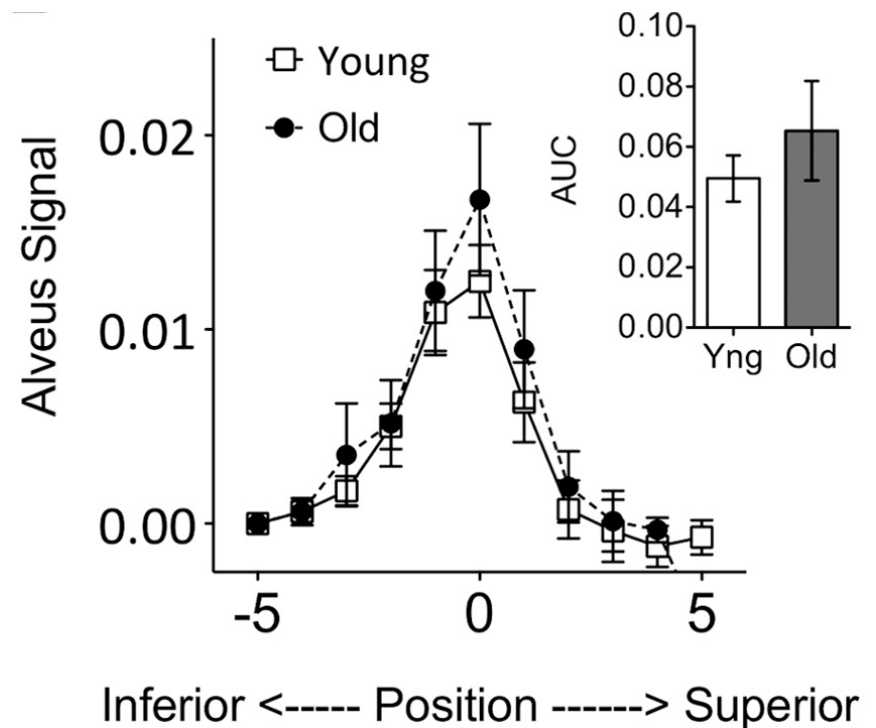

# Relationship to memory

## Mnemonic Discrimination



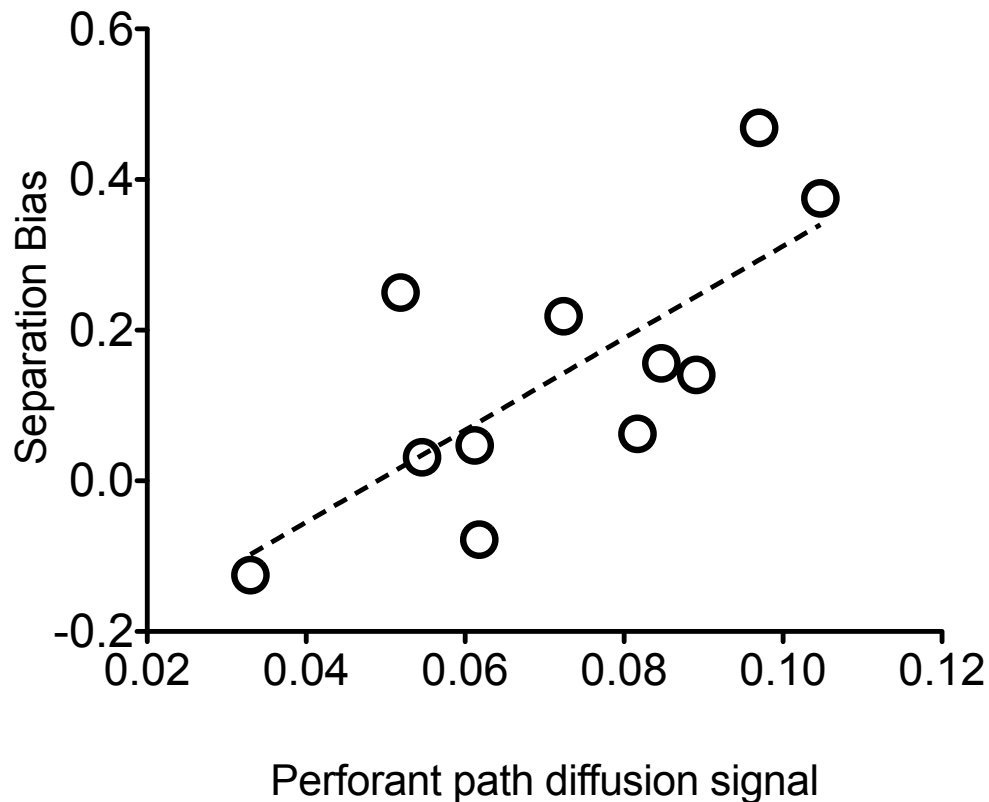

## Word List Delayed Recall



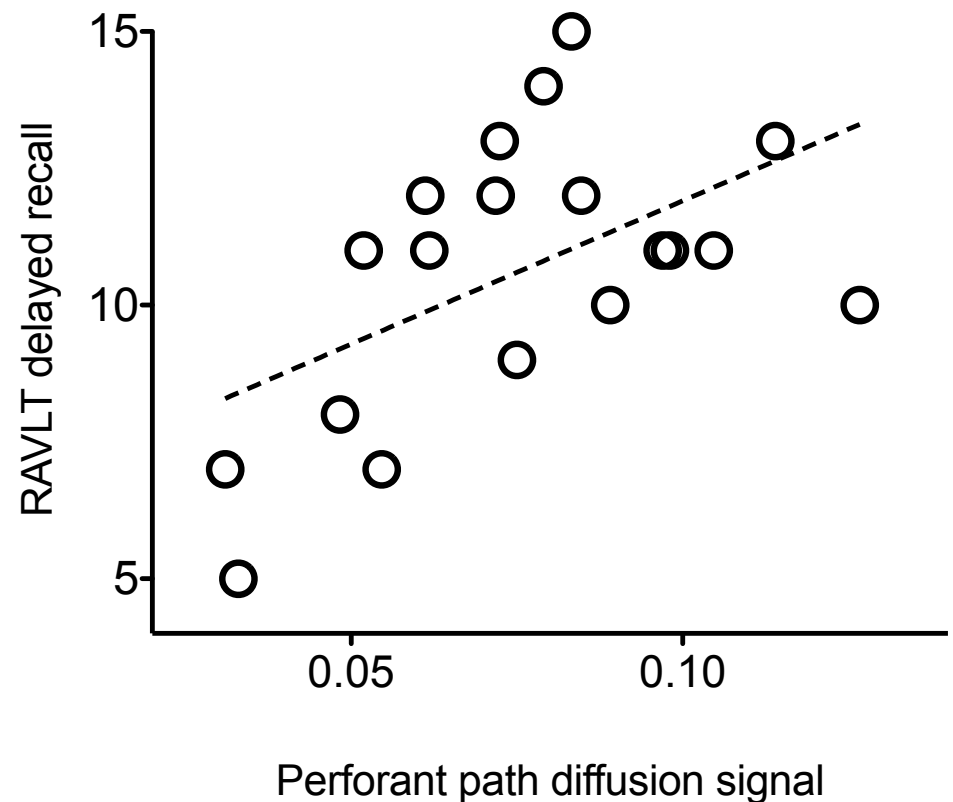

# Interim summary

---

- Can use hi-res DTI to image and quantify the perforant path
- Perforant path diffusion signal changes with age and is linked to memory deficits.
- What about the **dendrites** in the molecular layer in CA3/DG? These are the synaptic targets of the perforant path.
- **Dendritic integrity** is thought to also degrade with age but has not been investigated. Can we use hi-res DTI to **image dendritic diffusion**?
- CA1 and CA3 pyramidal cells have **long apical dendrites** that are highly organized.



# DTI can reveal dendritic organization



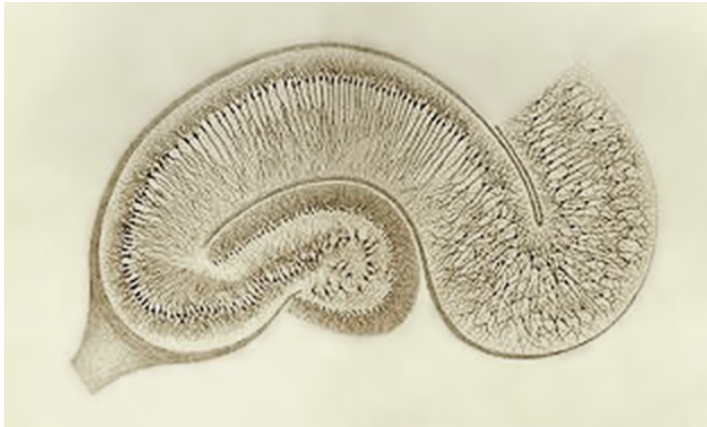

Golgi's hippocampus



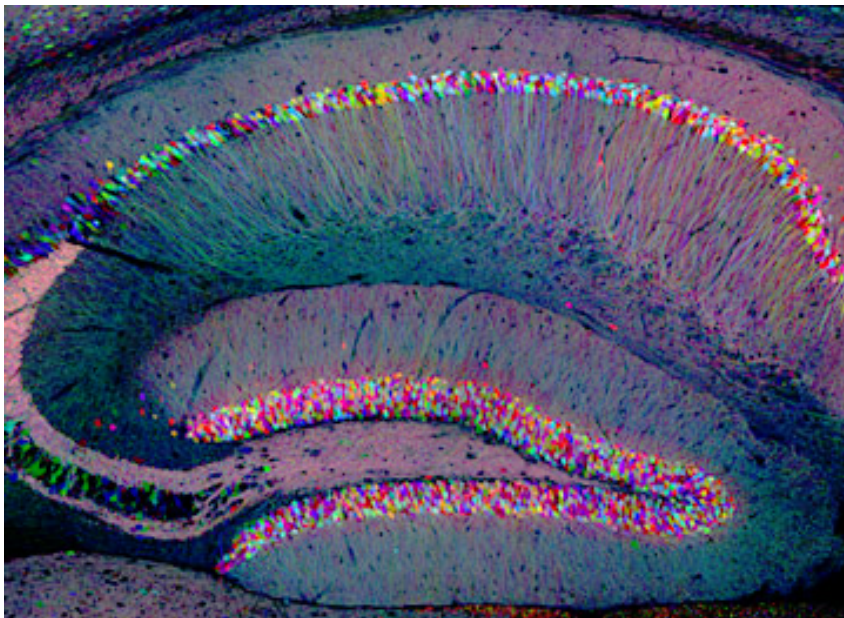

“Brainbow” hippocampus  
Courtesy of Family Weissman, Harvard.



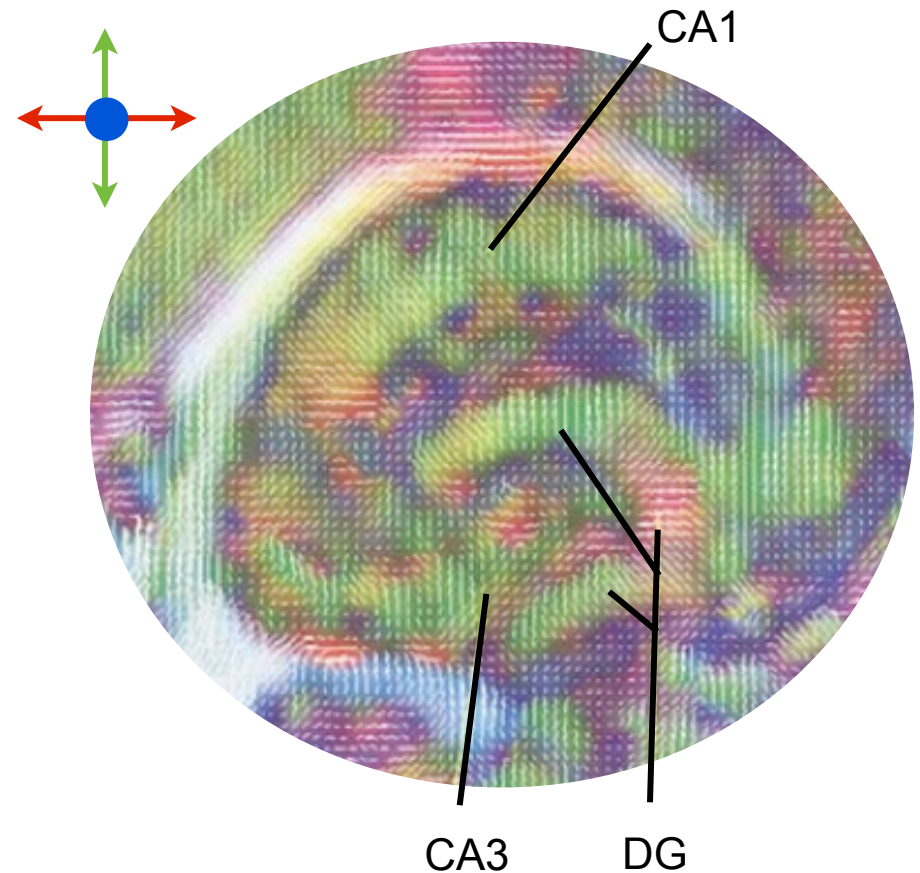

9.4 Tesla DTI of rodent hippocampus  
Zhang et al. 2002



# Hi-res DTI of dendritic fields



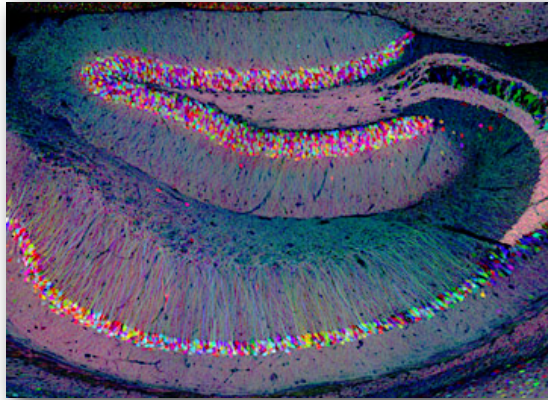

Hippocampal tensor maps



Cortical tensor maps



# Dendritic FA is linked to CA3 function



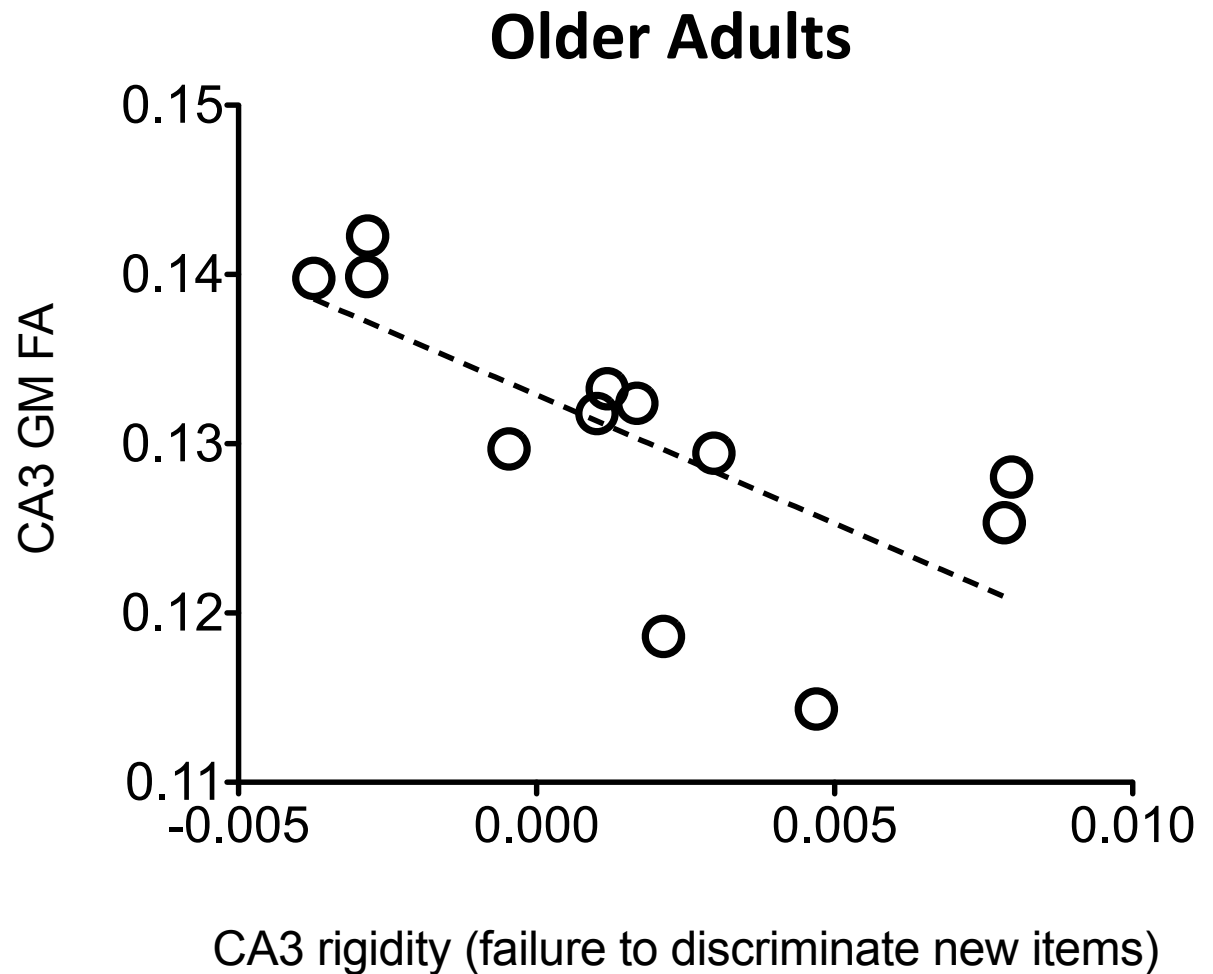

# Biomarkers for cognitive decline?

---

- Can be extended to **Alzheimer's disease** both as biomarkers for early diagnosis and as outcome measures for interventions.
- Still have issues with **standardization** across scanners and across sites → critical for large scale clinical trials.
- DTI may not be the best tool for perforant path. **DSI/HARDI** may be better suited for this.
- Validation with post-mortem **histology**.
- So far the data has been promising, but we have a long way to go!



# Acknowledgments



CENTER FOR THE NEUROBIOLOGY OF  
**LEARNING & MEMORY**  
UNIVERSITY OF CALIFORNIA, IRVINE

## UC Irvine Group

- Craig Stark
- Shauna Stark
- Aaron Mattfeld
- Joyce Lacy
- Tugan Muftuler



JOHNS HOPKINS  
MEDICINE

## Collaborators

- Michela Gallagher
- Marilyn Albert
- Susumu Mori
- Jim Pekar
- Craig Jones
- Rene Vidal



YASSA LAB JHU

- Kristen Thompson
- Daniel Borota
- Allen Chang
- Samuel Ji
- Maria Ly
- Adam Triguí
- Joe Watabe

National Institute  
on Aging ■ ◆ ★ ✨



<http://learnmem.jhu.edu>

