

# Diffusion Tensor Imaging: Parkinson's Disease and Atypical Parkinsonism

David E. Vaillancourt

court1@uic.edu

Associate Professor at UIC

Departments of Kinesiology and Nutrition,  
Bioengineering, and Neurology



Biomedical Technology Research Center 2011 Workshop  
San Francisco, CA

# Characteristics of Parkinson's disease

- **Prevalence rate PD** (Moghal et al., 1994)
  - general population = 0.3%
  - 50-70 = 1%
  - > 65 = 3%
- **Primarily a motor disorder**
  - Tremor, bradykinesia, and rigidity
  - Affects activities of daily living such as eating, cooking, grooming
  - Also affects cognition, depression, anxiety, sense of smell
- **Structural and physiological changes**
  - Loss of neurons in SNc (McGeer et al., 1977)
  - PET studies show reduced dopamine uptake in the striatum (Brooks, 1990)

# Major problems for current research

- There is **no definitive diagnosis** for PD, PSP, MSA, and ET while the person is alive
- It can be **difficult** to diagnose these diseases early
- Important to diagnose these diseases **early** and **accurately** because the prognosis is different
- **Symptomatic** treatments for PD, PSP, MSA, and ET are already different
- **Disease modifying** treatments could be different

# What to focus on today

- Diffusion tensor imaging of the substantia nigra:
  - Early stage drug naïve Parkinson's disease
  - Healthy aging
  - Atypical Parkinsonism and Essential Tremor

# Cell Loss in PD

**Caudate Nucleus**

**Putamen**

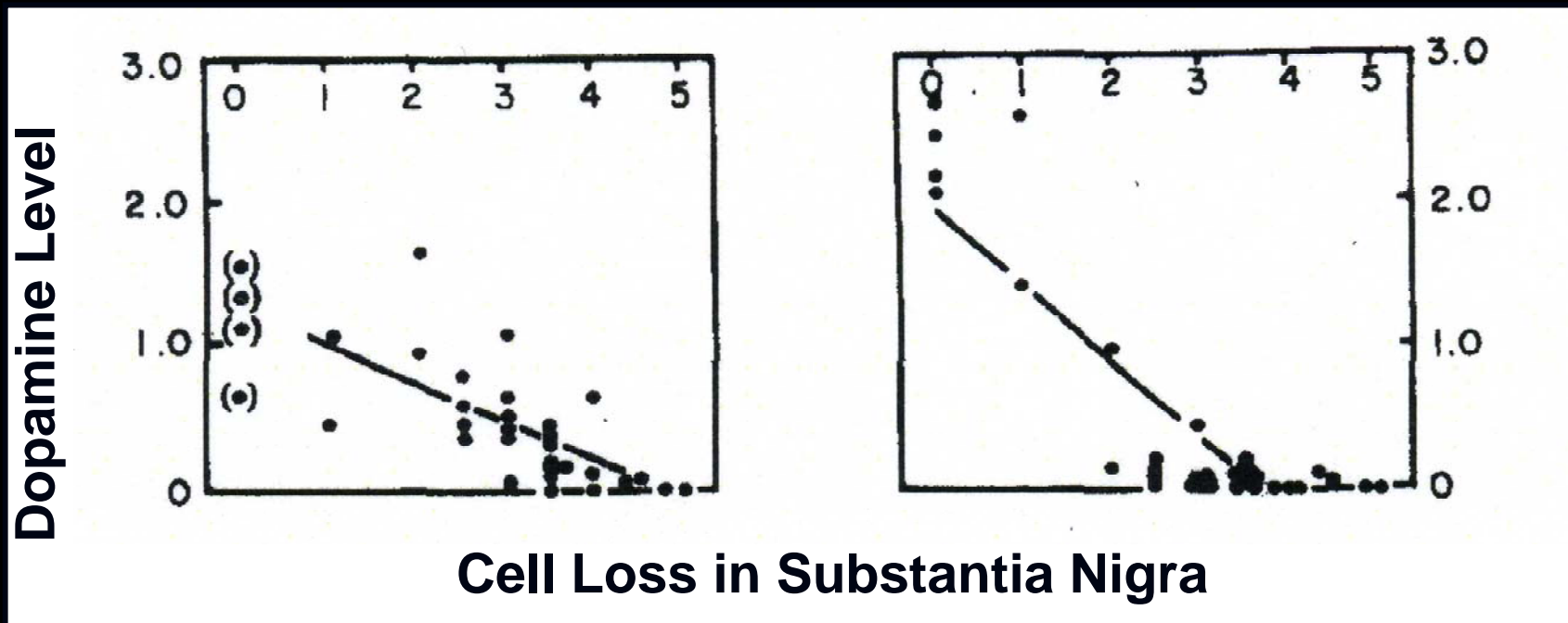

# Dopamine cell loss correlates with DTI in mouse model of PD





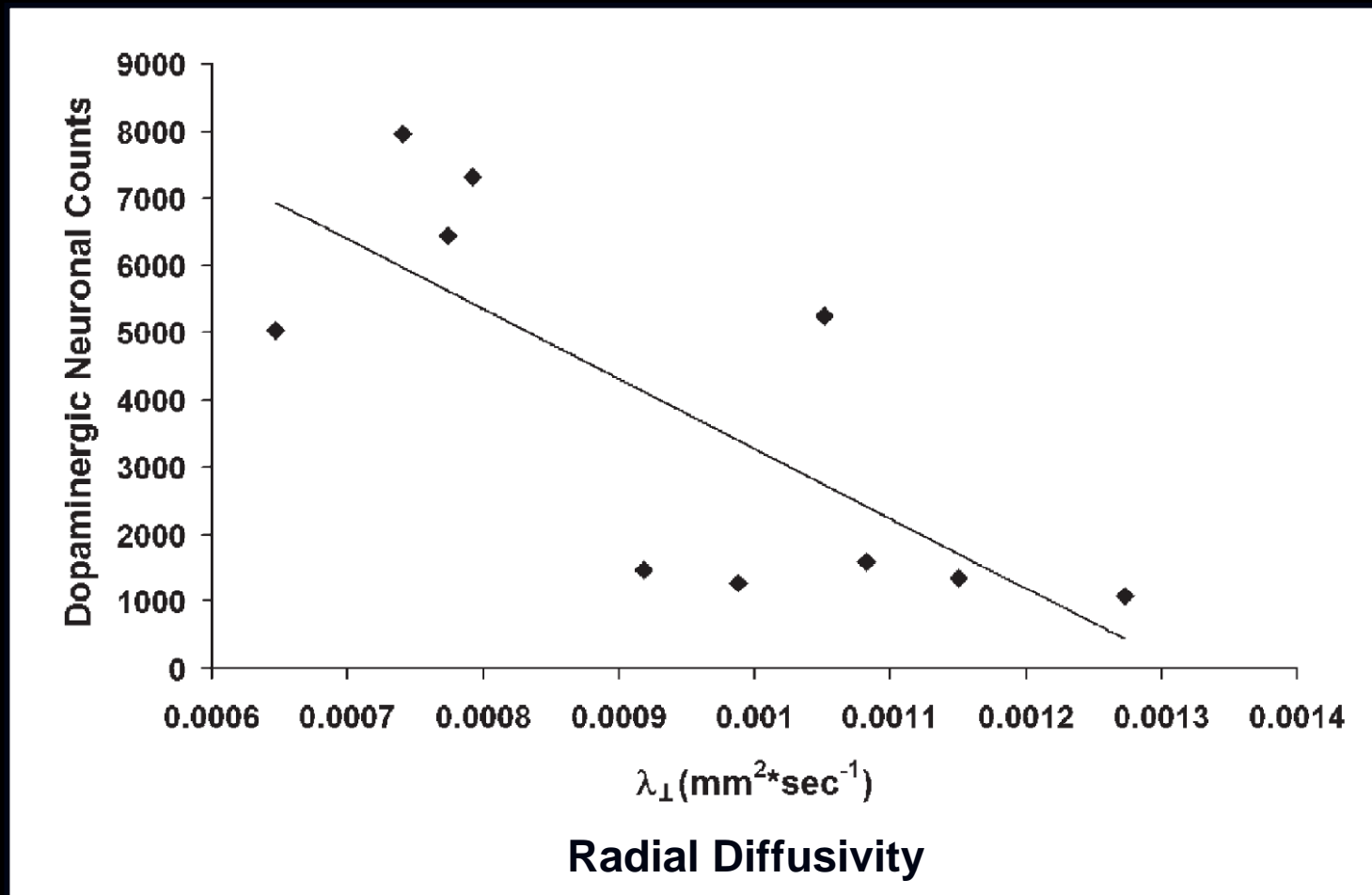

# Ventrolateral tier of the substantia nigra most depleted in PD



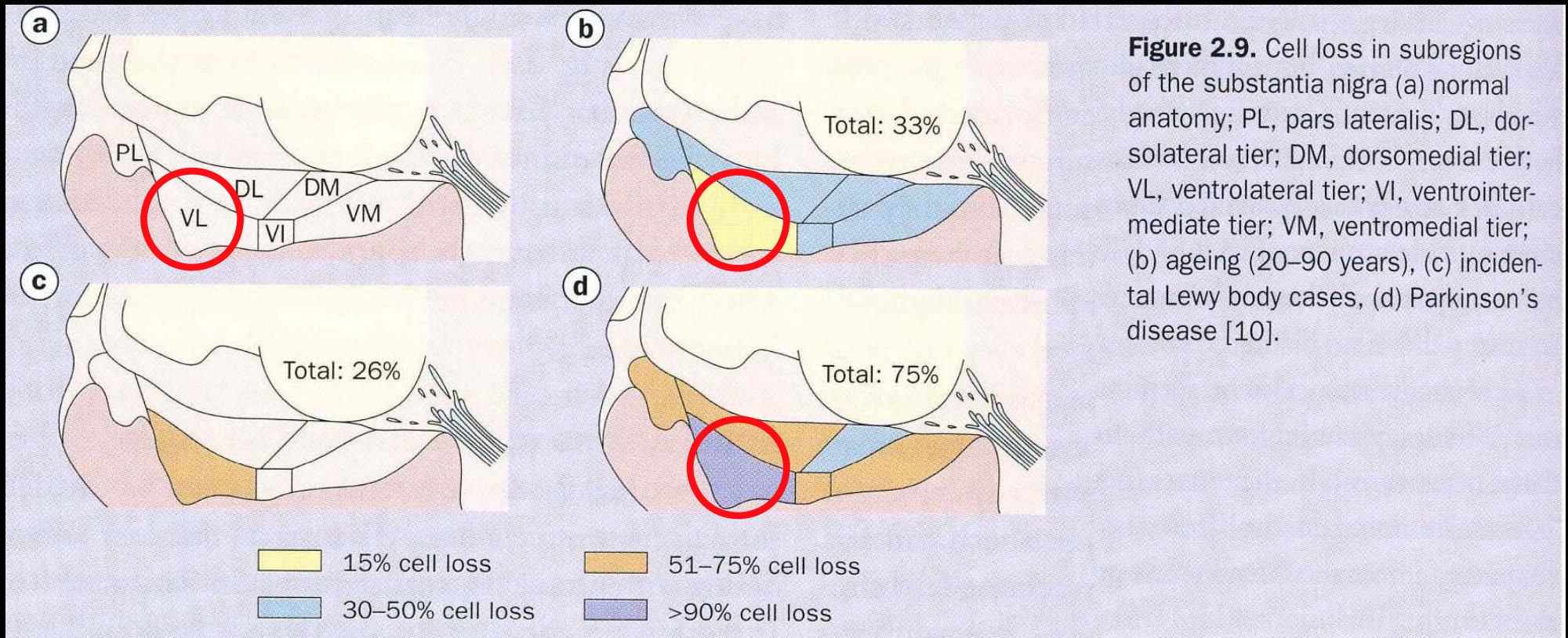

Differs from **age related** neuron loss which has a sparing of ventral lateral tier with aging

# Study design

- 14 early stage, de novo PD patients
  - Average age: 57 years
  - UPDRS motor range = 4 to 32
  - UPDRS mean 17
- 14 age and sex matched control subjects
- DTI sequence
  - 3T GE; 8-channel head coil; matrix = 256x256; 4mm slices; 15 slices; NEX = 4; b = 0, 1000; TR = 4500 ms; TE = 82 ms; 27 directions;

# A Dorsal B0 Image

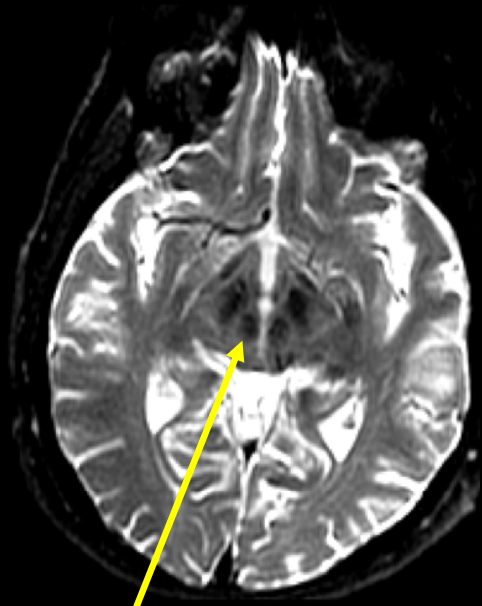

Red Nucleus

# Rostral to caudal degeneration pattern



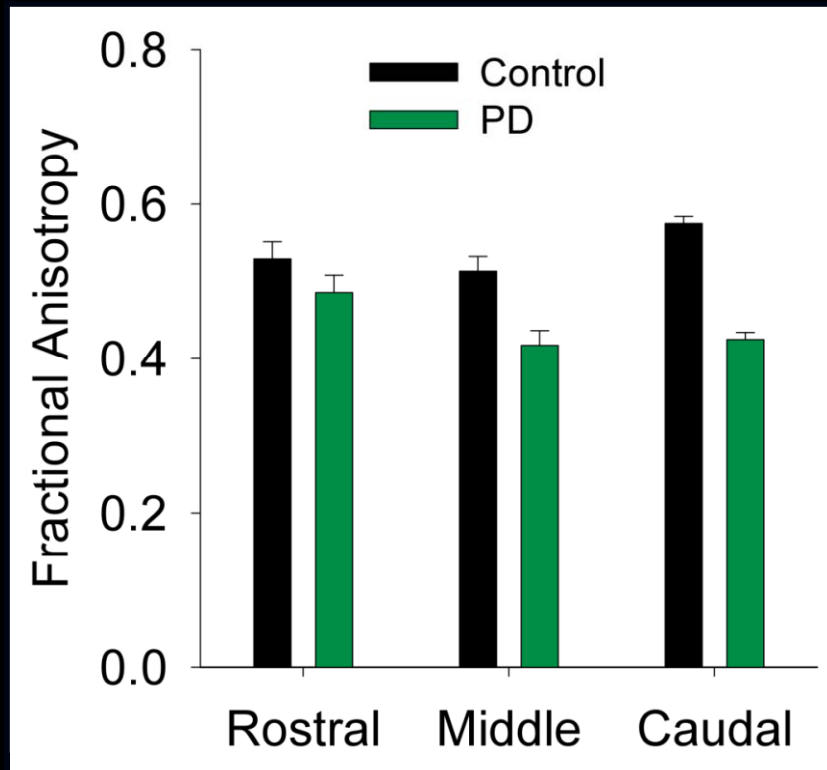

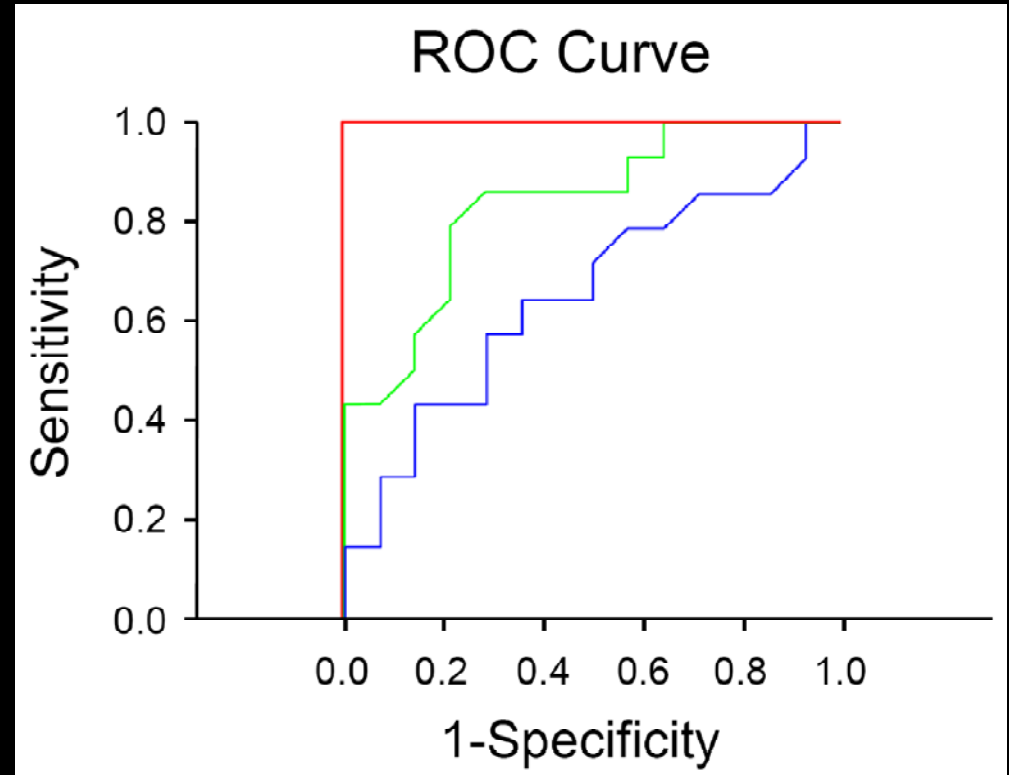

# Individual patients have reduced FA



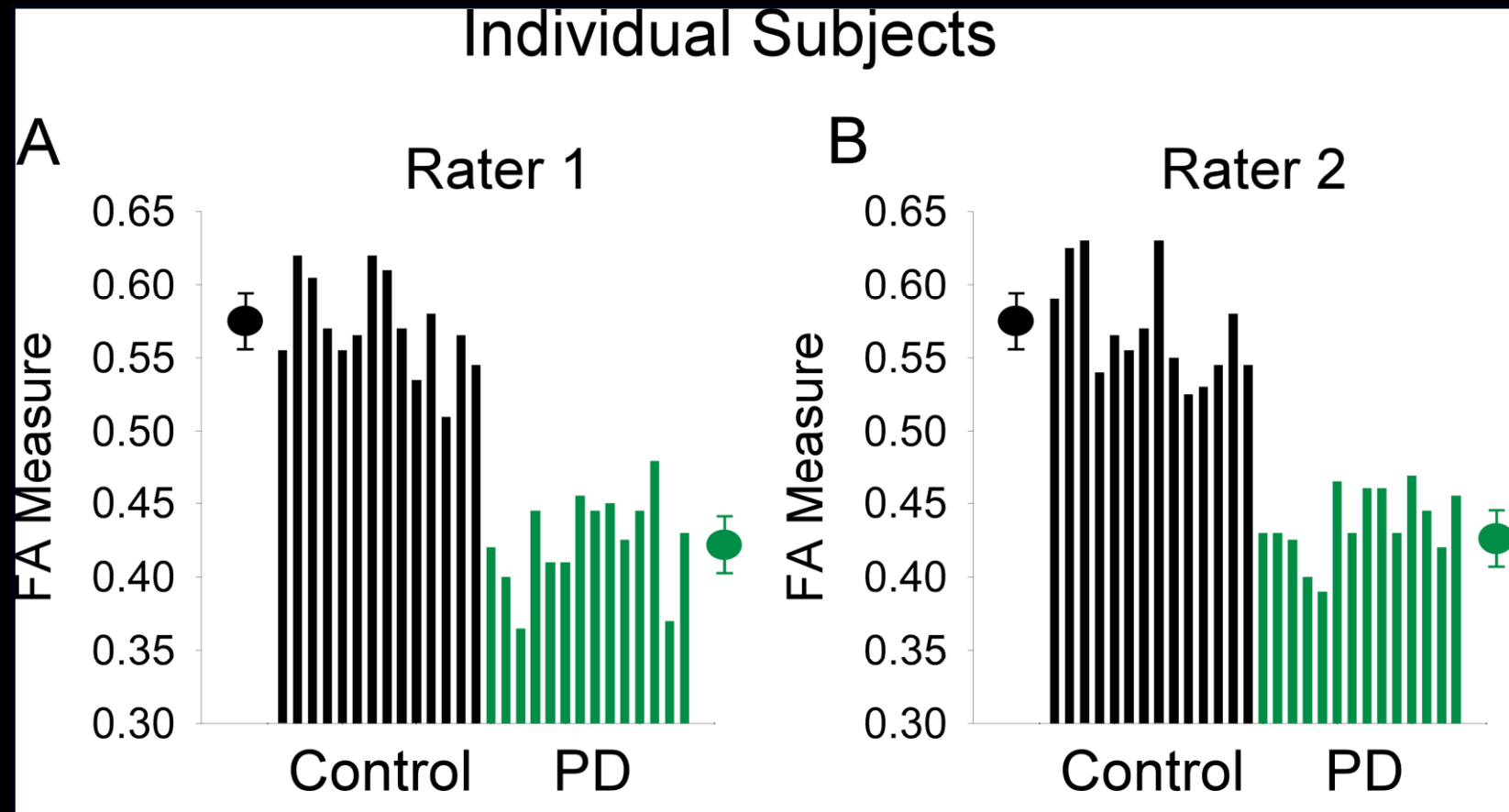

*\*Caudal regions provide 100% sensitivity and 100% specificity*

# Combined DTI and R2\* MRI based imaging

- 30 patients with PD
- 22 control subjects
- DTI and R2\*
- Used voxel-based and ROI methods
- Increased R2\* in SN
- Reduced FA in SN and thalamus



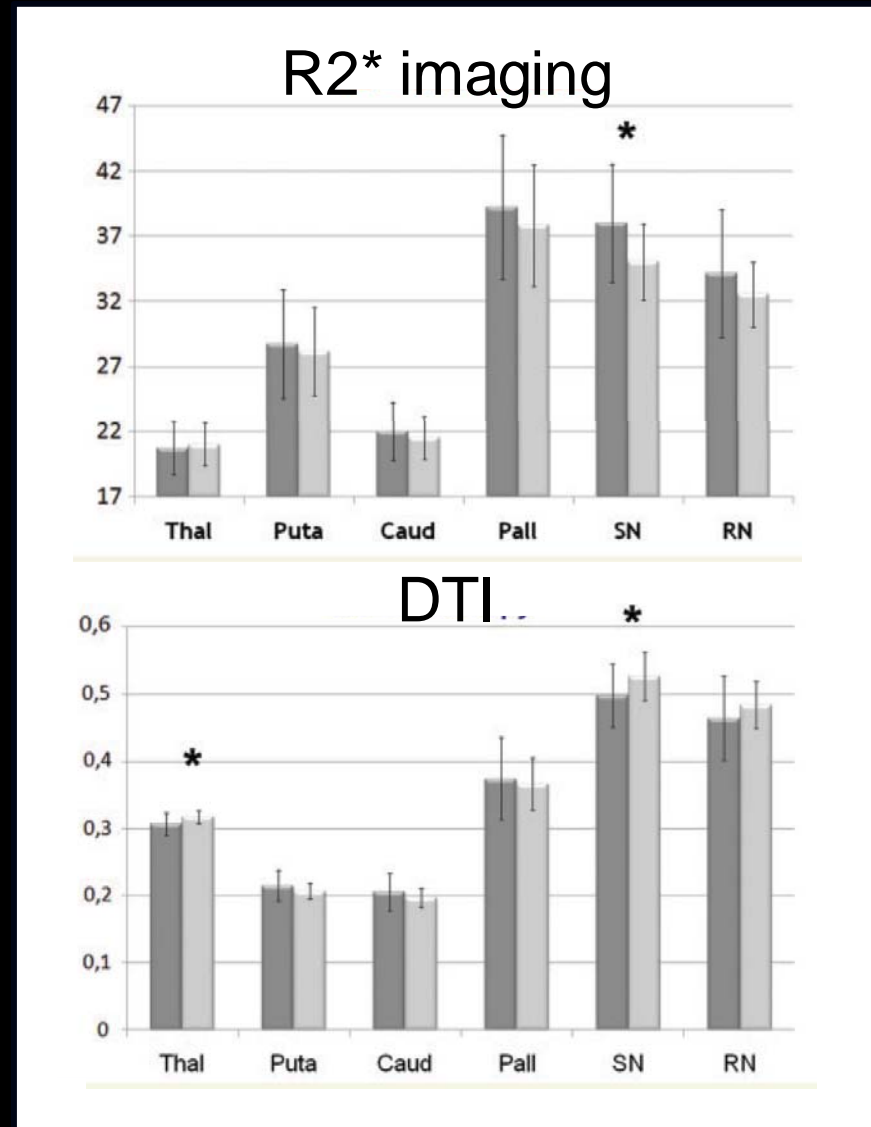

# Combined DTI and R2\* MRI based imaging has high sensitivity

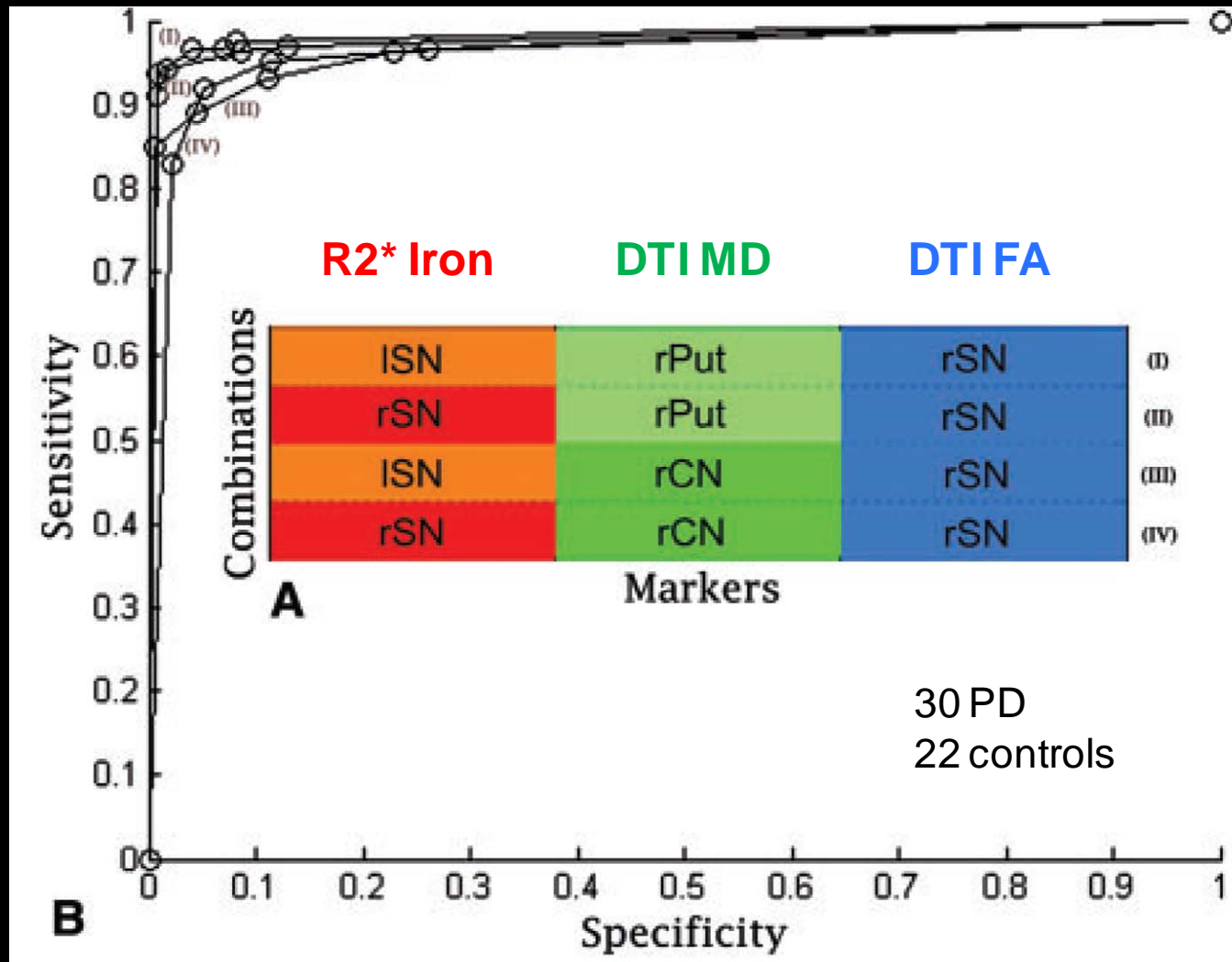

Also supported by Du et al. (In press) in Movement Disorders

Peran et al., Brain, 2010



# Dorsal tier of the substantia nigra most depleted in aging



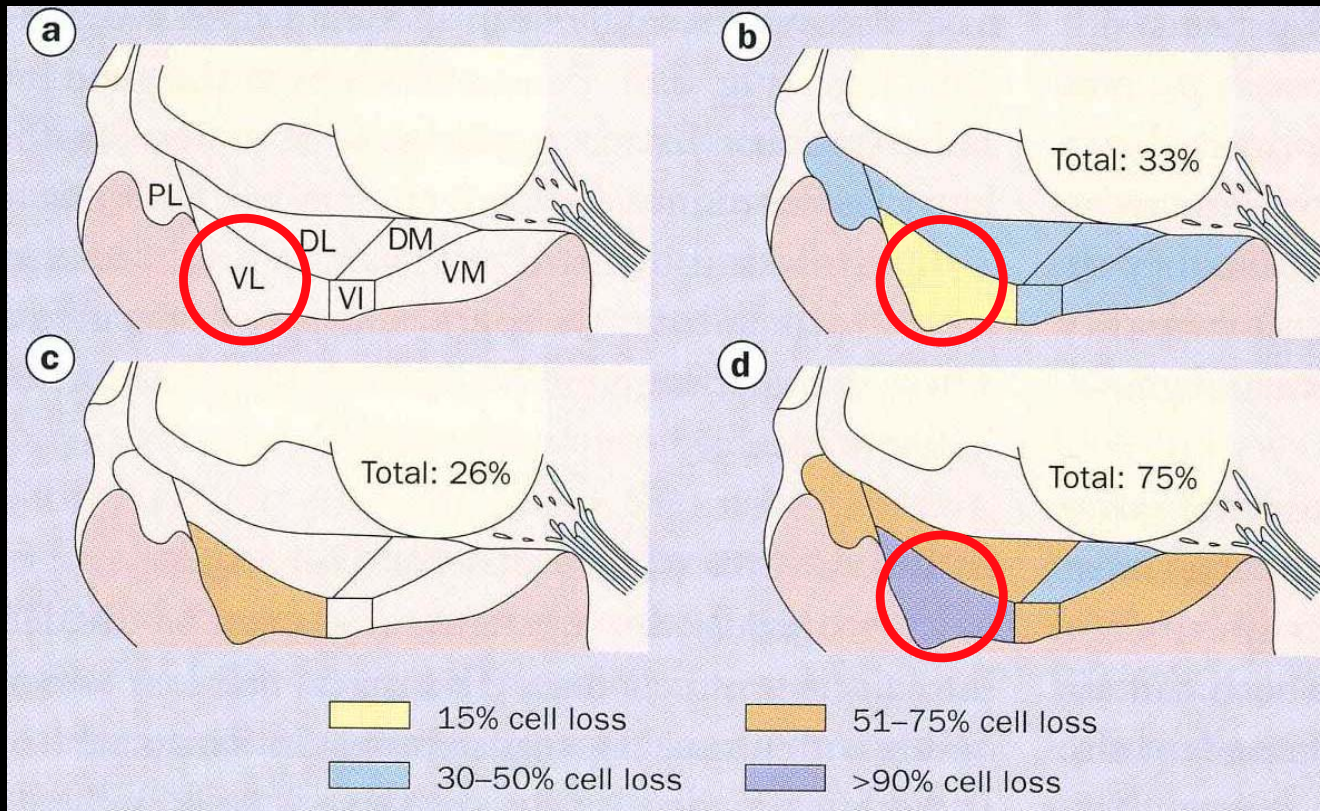

**Figure 2.9.** Cell loss in subregions of the substantia nigra (a) normal anatomy; PL, pars lateralis; DL, dorsolateral tier; DM, dorsomedial tier; VL, ventrolateral tier; VI, ventrointermediate tier; VM, ventromedial tier; (b) ageing (20–90 years), (c) incidental Lewy body cases, (d) Parkinson's disease [10].

# Healthy aging affects dorsal SN



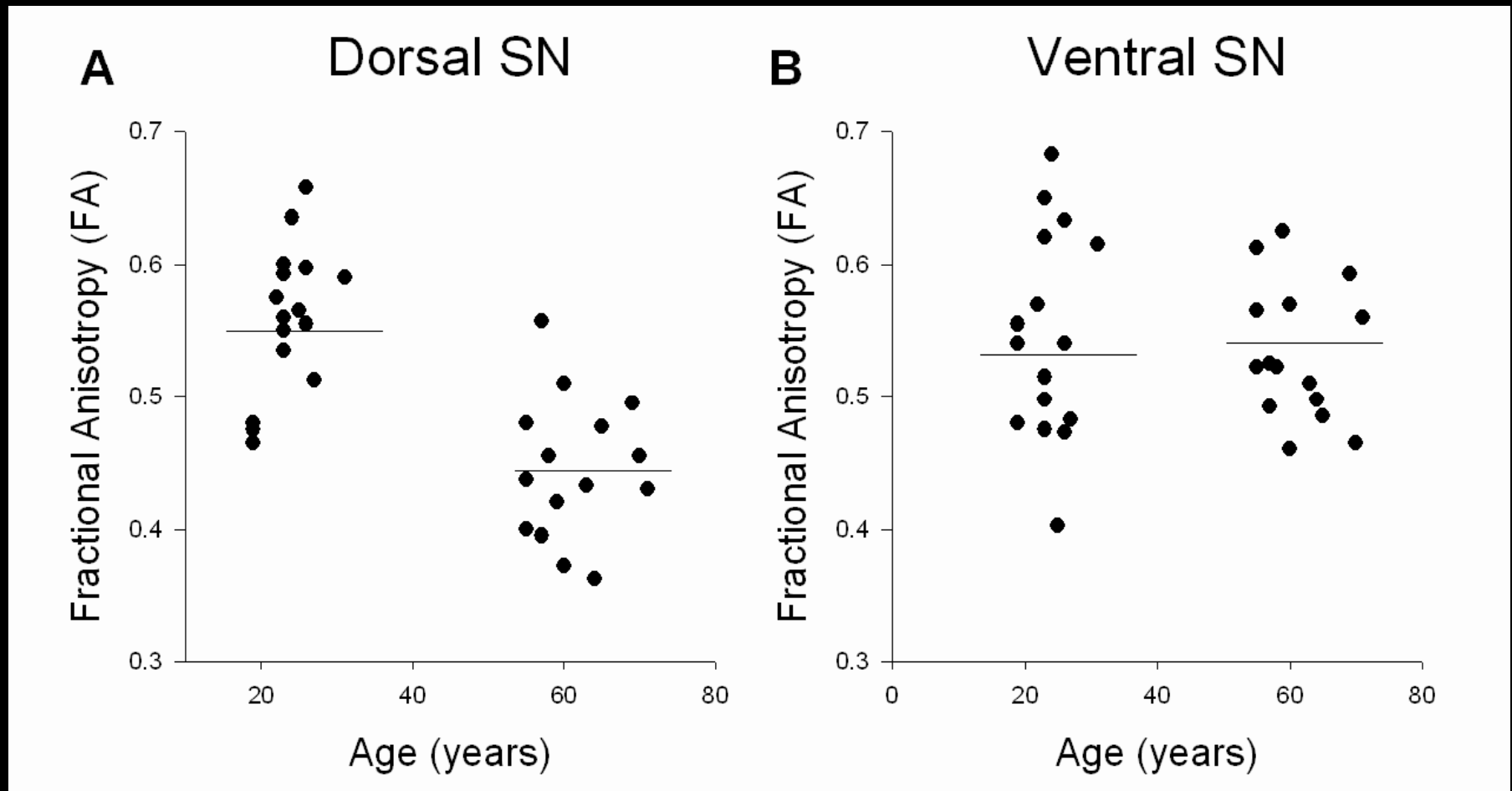

**\*\*Could be different for ages greater than 71 years**

# Thalamus and PD

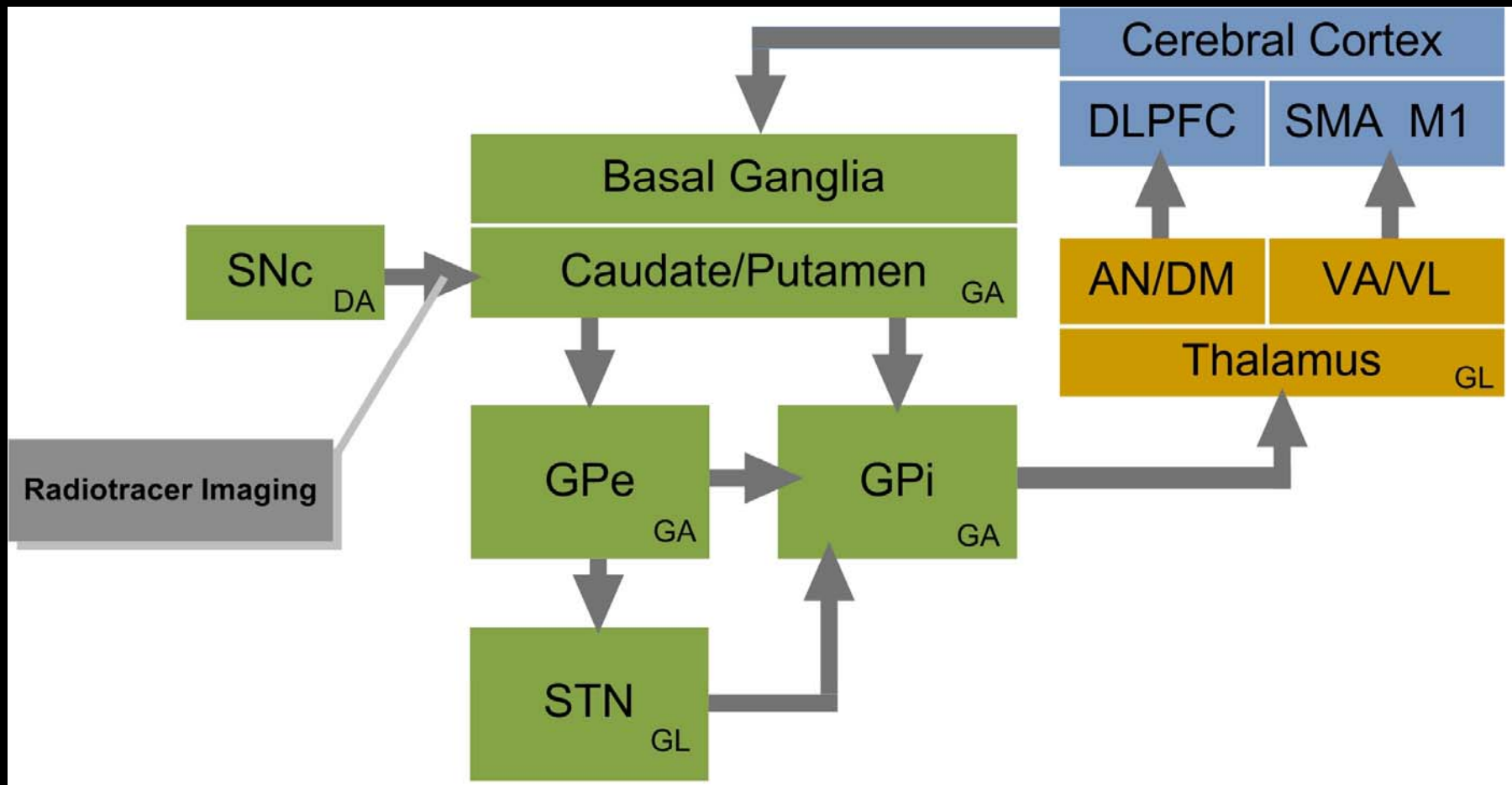

# Thalamus and PD

## A. Seed Voxel Placement

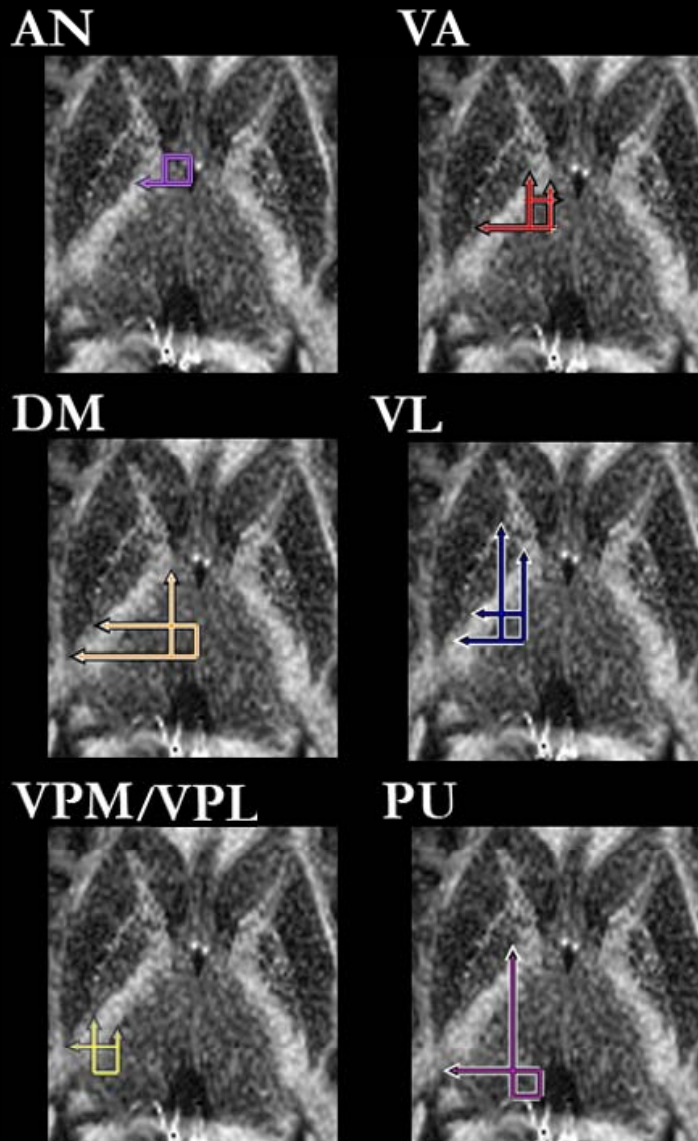

## B. Fiber Tracking

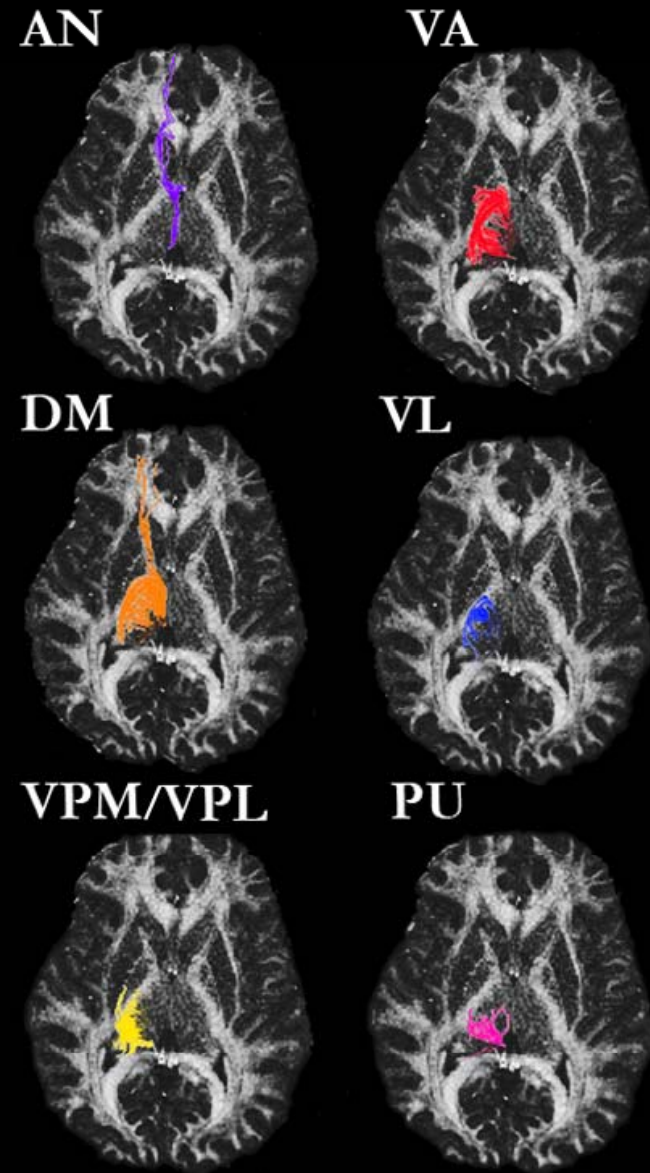

*\*ICCs for two raters above 0.83*

# Thalamus and PD



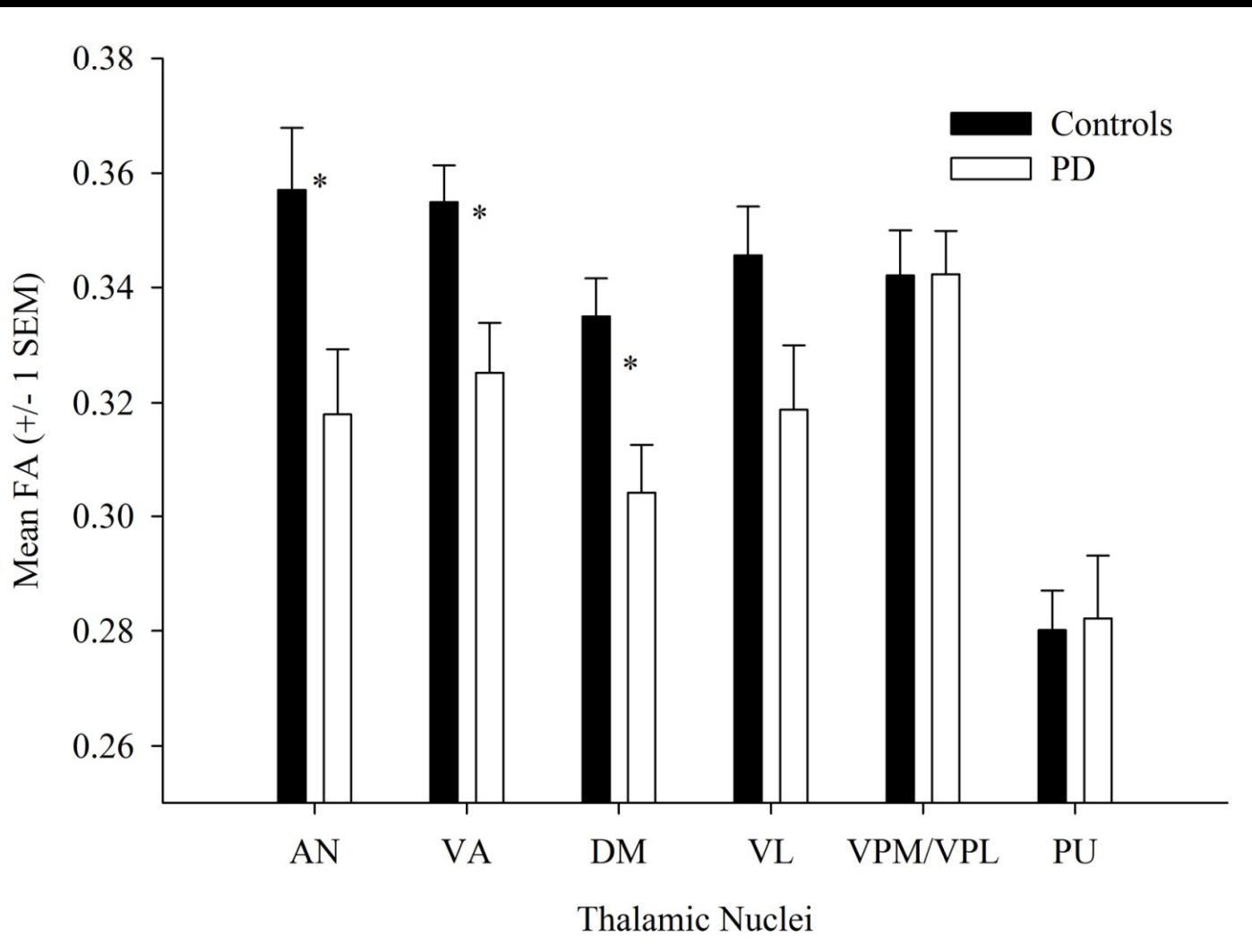

# fMRI and De Novo PD



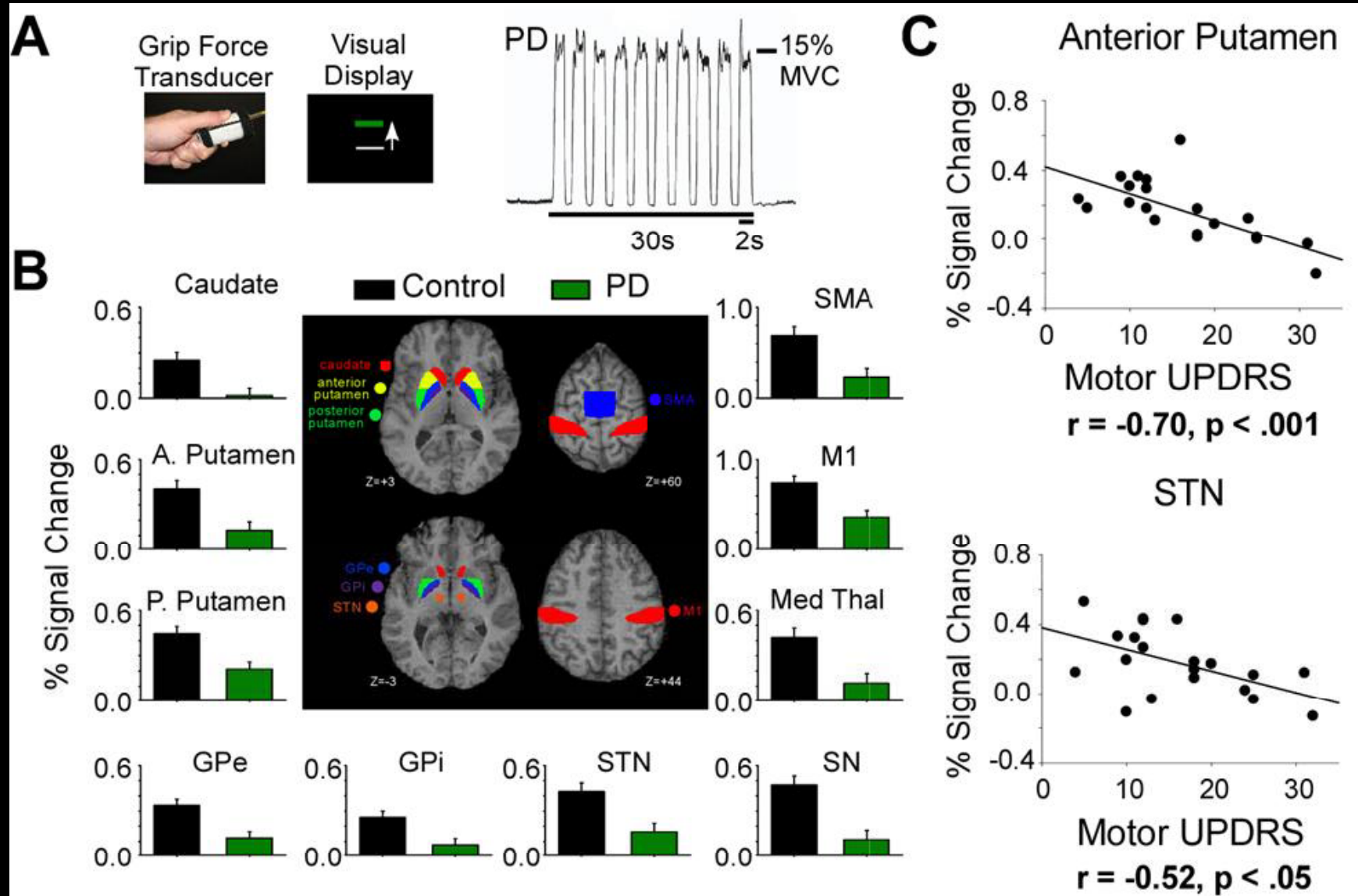

Spraker et al., Human Brain Mapping, 2010  
 Prodoehl et al., Movement Disorders, 2010

# Trait and state biomarkers

## ■ Trait biomarkers

- separating a disease from health
- separating a disease from other diseases

## ■ State biomarkers

- tracking progression of neurodegeneration
- tracking the efficacy of a drug acutely or chronically over time



# DTI in PD, MSA, PSP, and ET

- **Hypothesis:** diffusion tensor imaging will differentiate PD from MSA, PSP, and ET.
- **Recruitment Goal:** recruit 60 well diagnosed patients with these four movement disorders.

# DTI in PD, MSA, PSP, and ET



## ■ What is involved:

- One morning session (few hours)
  - Tested off DA therapy (patients do not take morning dose)
- Structural imaging using T1 and T2
- Diffusion tensor imaging of basal ganglia
- Diffusion tensor imaging of cerebellum
- Diffusion tensor imaging of whole brain
- Rating scales for movement and cognition

# Regions of Interest Analysis

- Basal ganglia: hand-drawn
  - Putamen, caudate, globus pallidus, substantia nigra
- Cerebellum: hand-drawn
  - Dentate, superior cerebellar peduncle (CP), middle CP, inferior CP
- Frontal and Cortical: standard ROIs
- Two raters blinded to patient status

# Images we use to hand-draw ROIs

Bo image



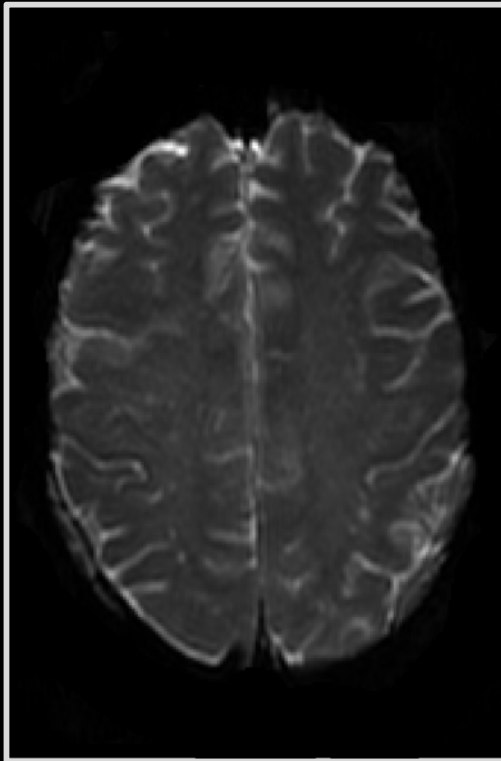

FA image



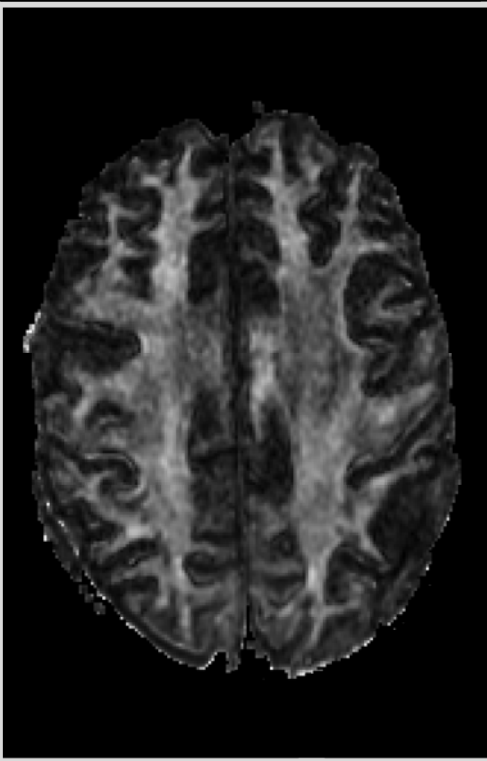

Colormap



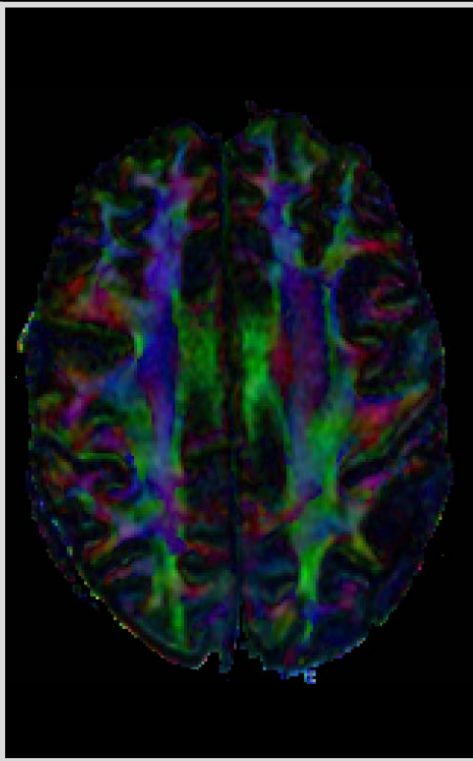

X red, Y green, Z blue

# Example ROIs for BG

Caudate

Putamen

Globus  
Pallidus

Substantia  
nigra

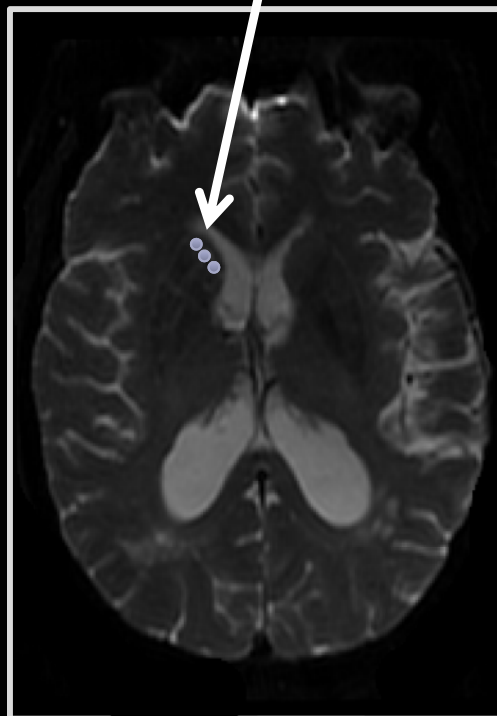

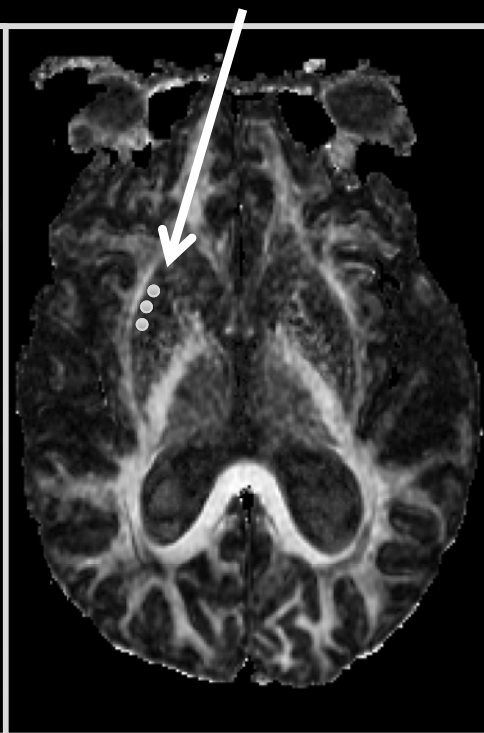

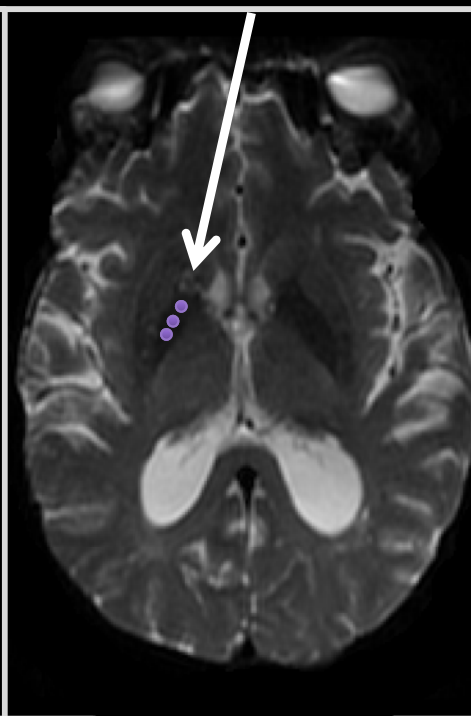

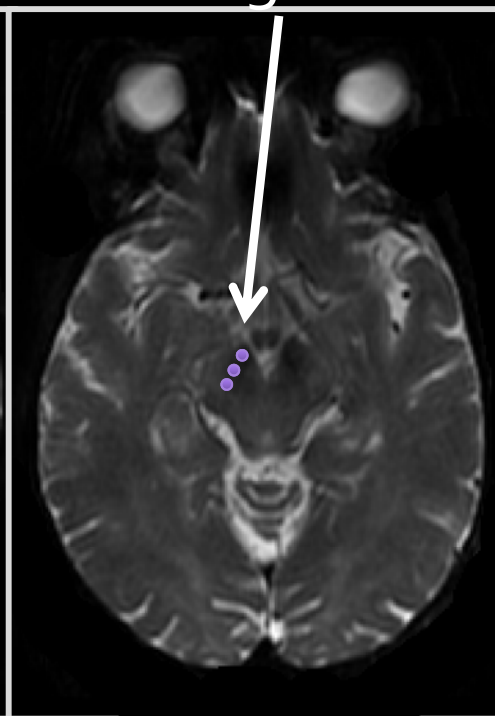

# Example ROIs for Cerebellum

Dentate



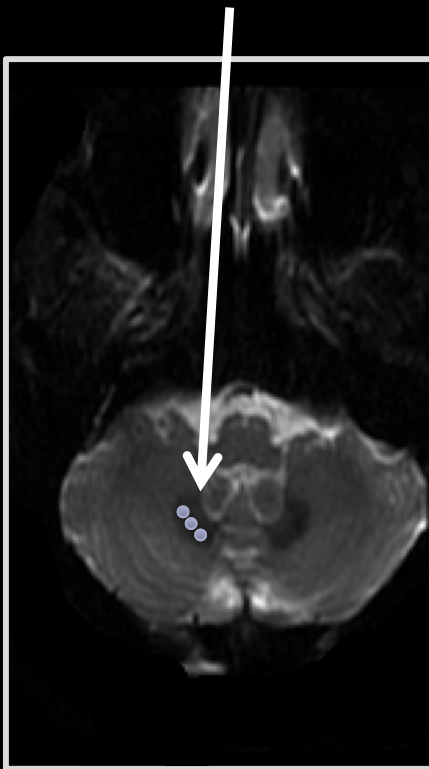

Superior  
Cerebellar  
Peduncle



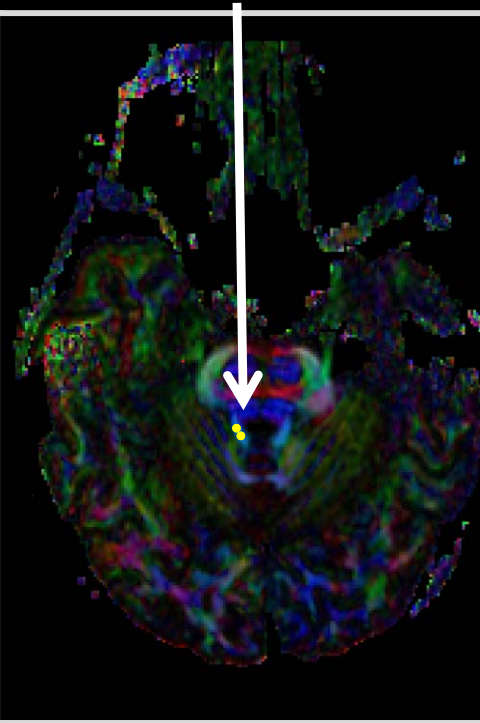

Middle  
Cerebellar  
Peduncle



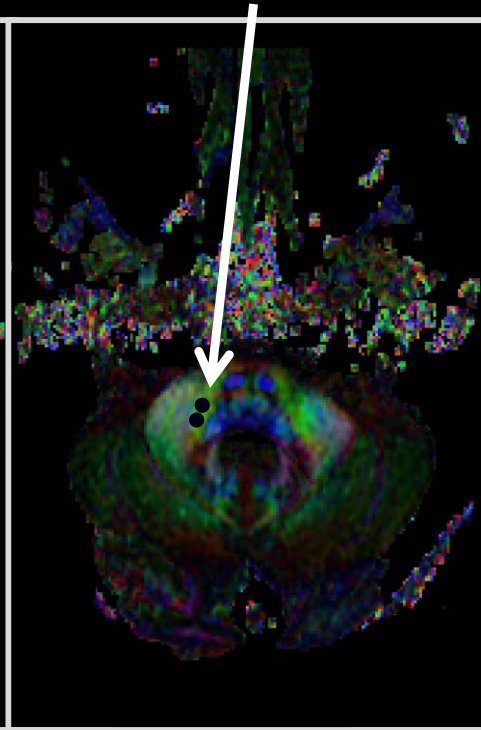

Inferior  
Cerebellar  
Peduncle





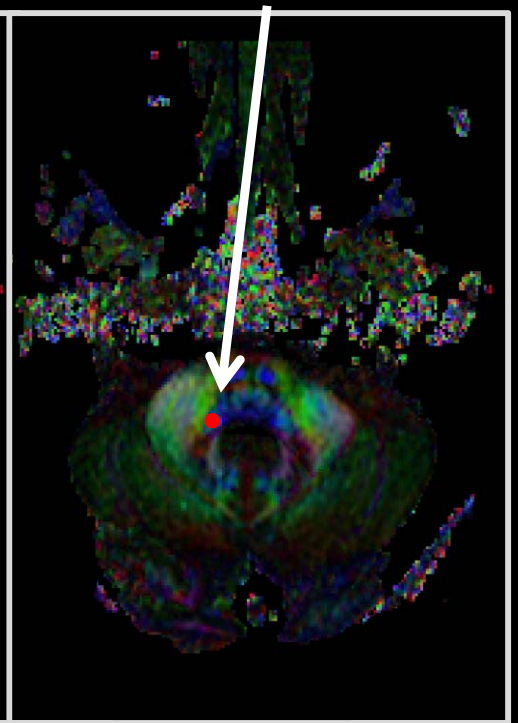

# Substantia nigra of autopsied brains

- Alpha-synuclein accumulation greater in MSA and PD compared to PSP (Tong et al. 2010)
- Alpha-synuclein accumulation greater in MSA compared to PD (Tong et al. 2010)
- Reactive astrocytes greater in PSP and MSA compared to PD (Song et al. 2009)



Suggests that SN microstructure is fundamentally different in PD relative to atypical Parkinsonism

# Summary

- Have demonstrated that FA values from DTI in the ventral SN has high sensitivity for early stage, de novo PD
- Combined DTI and iron imaging has high sensitivity for PD (Peran et al. 2010)
- AN, DM, and VA thalamic nuclei impaired in early PD
- DTI in substantia nigra shows promise in preliminary data for differentiating PD from MSA, PSP, and ET

# Acknowledgments

## Univ. Illinois at Chicago

- Daniel Corcos
- Janey Prodoehl
- Deborah Little
- Joni Planetta
- X. Joe Zhou
- Hong Yu
- Cynthia Poon
- Ajay Kurani
- Mary Mayka
- Matthew Spraker
- Ivy Abraham
- Stephen Coombes
- Pooja Wasson
- Kristina Neely

## Rush University Medical Center

- Cynthia Comella
- Chris Goetz
- Kathleen Shannon
- Leo Verhagen
- Katie Kompoliti
- Brandon Barton
- Deborah Hall
- Jennifer Goldman

## Funding

### National Institutes of Health

- R01-NS-52318
- R01-NS-58487
- F32-MH-83424

### Michael J. Fox Foundation

